



# CAS N°5

JF POUGET, C RANDRIAMIHARISOA

- **SURVEILLANCE A 1 AN D'UNE  
TUMEUR  
DU MEAT ACOUSTIQUE INTERNE  
DECOUVERTE POUR BILAN DE  
VERTIGES.**



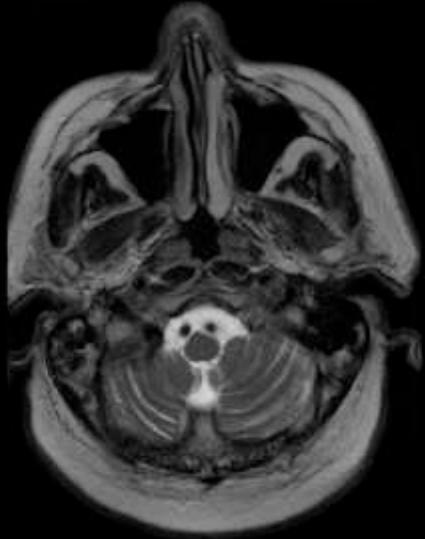

1.1.1.1



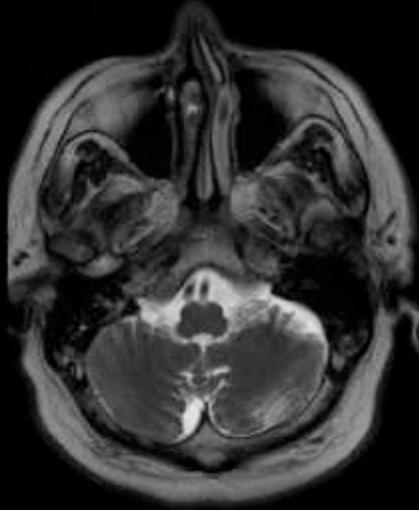

1.1.1.2



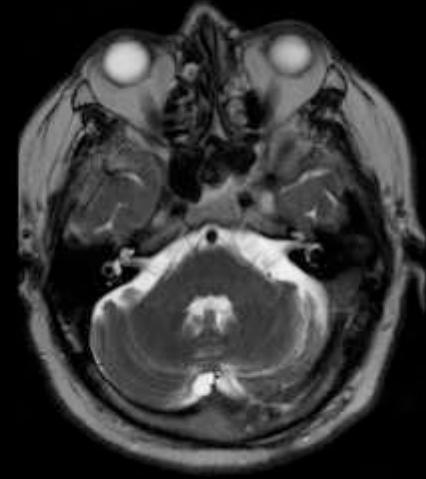

1.1.1.3



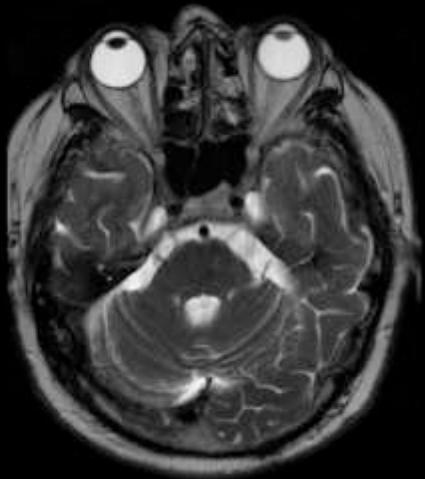

1.1.1.4



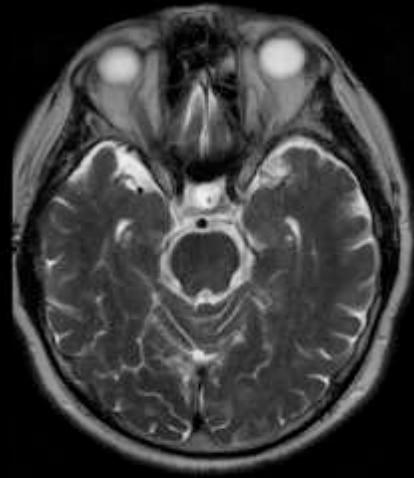

1.1.1.5



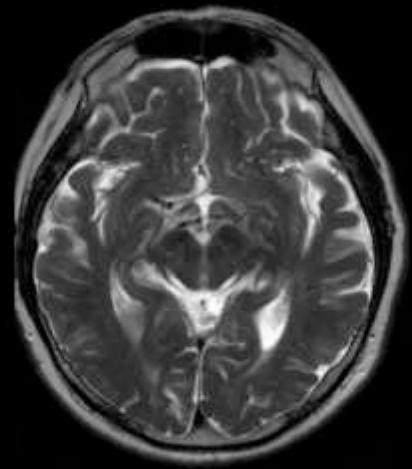

1.1.1.6



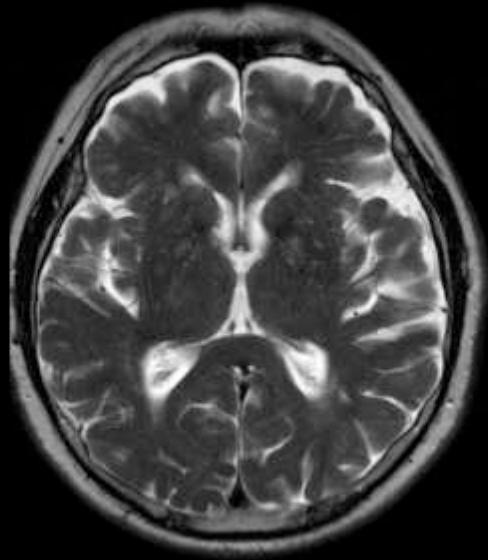

0.110



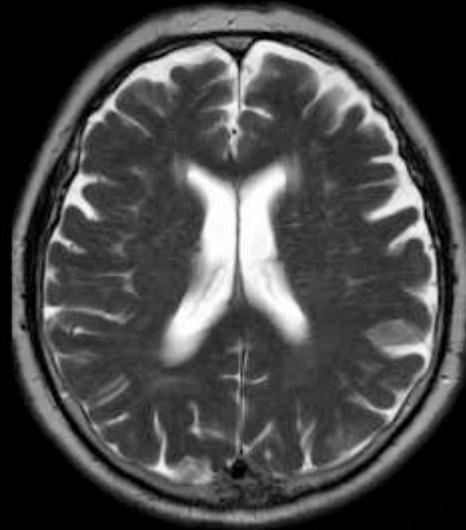

0.110



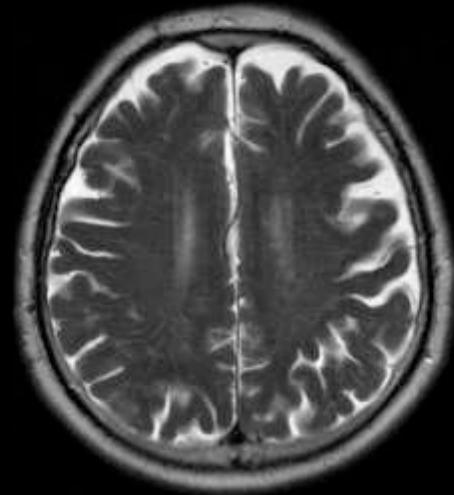

0.110

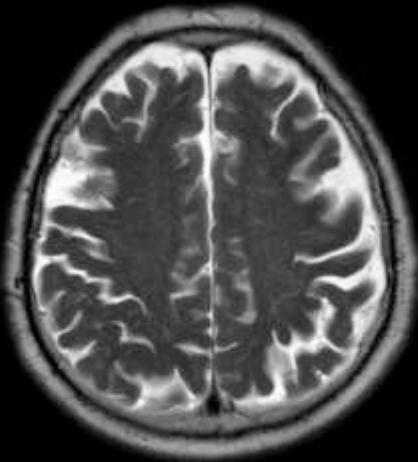

0.110

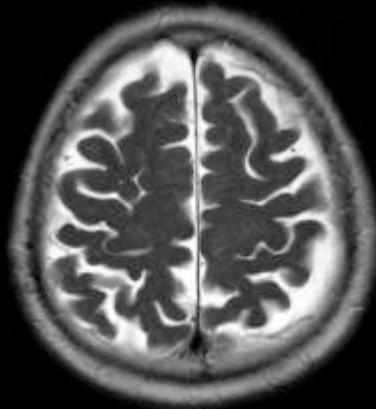

0.110

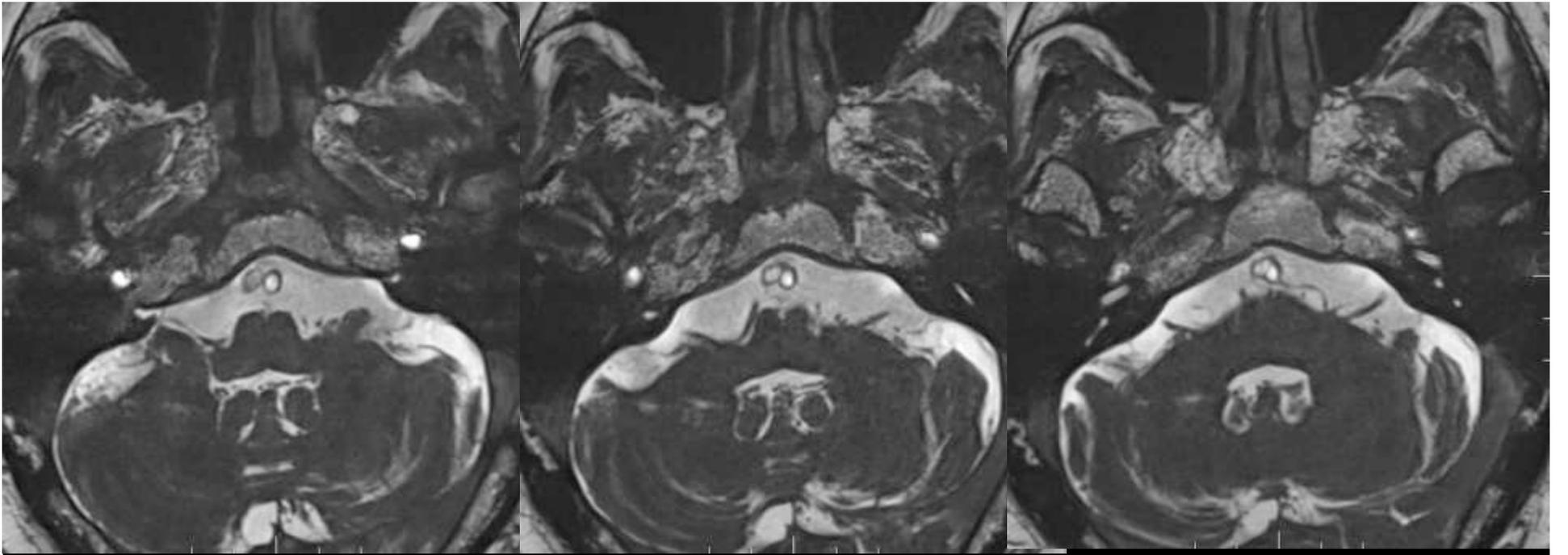

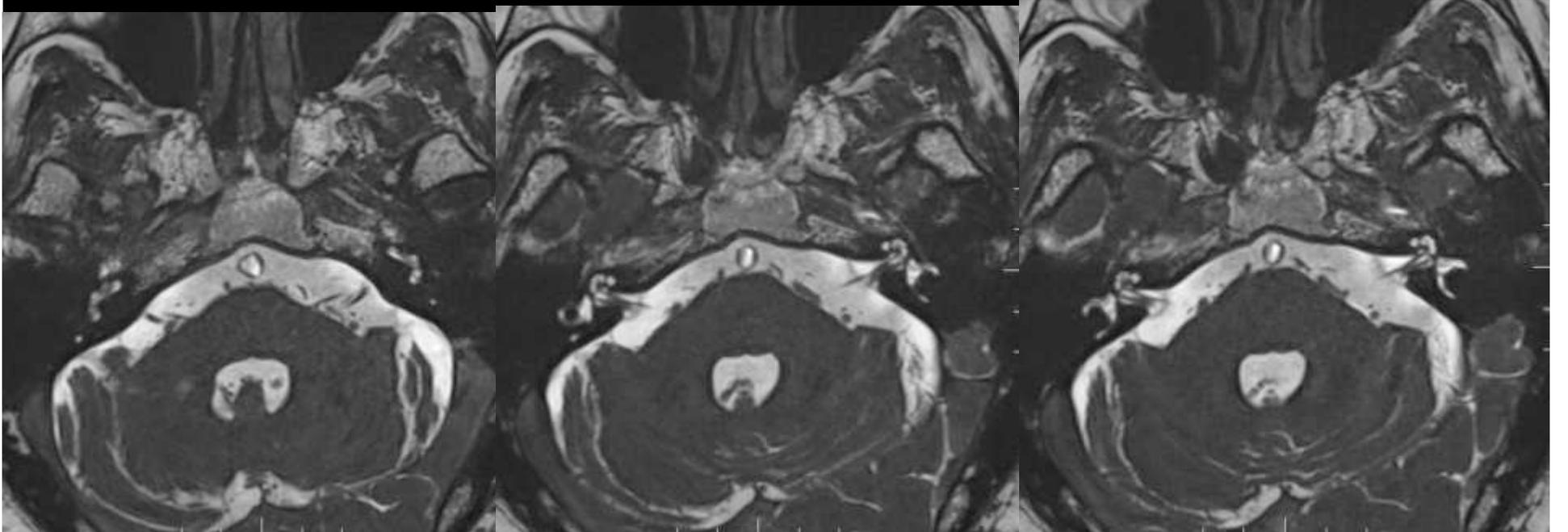

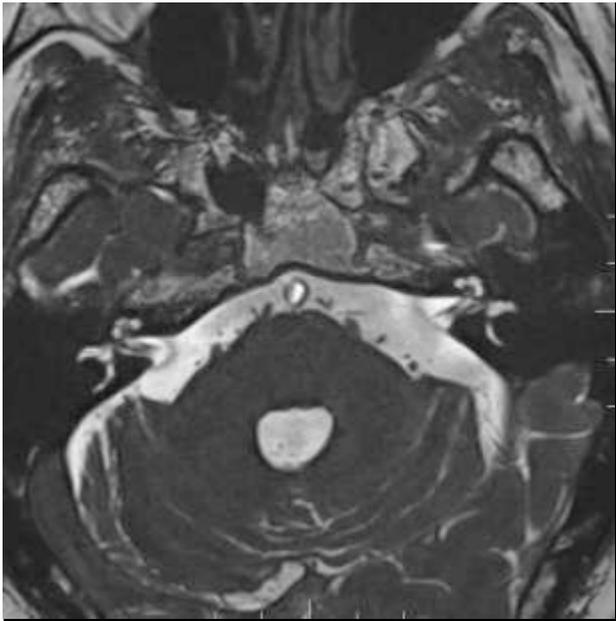

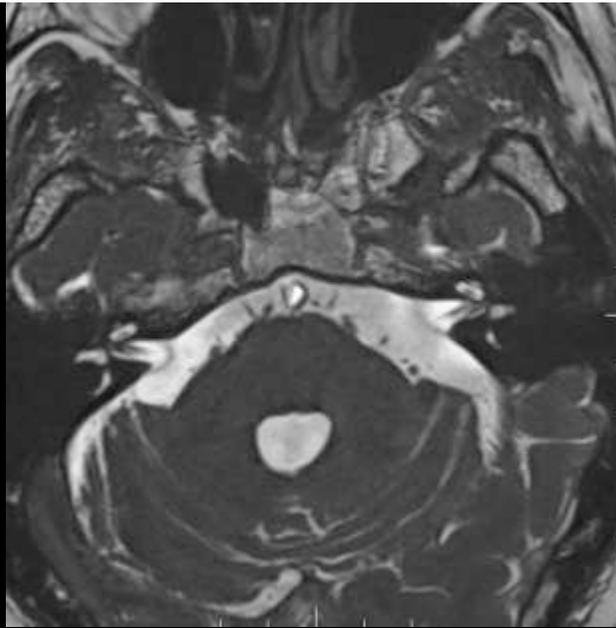

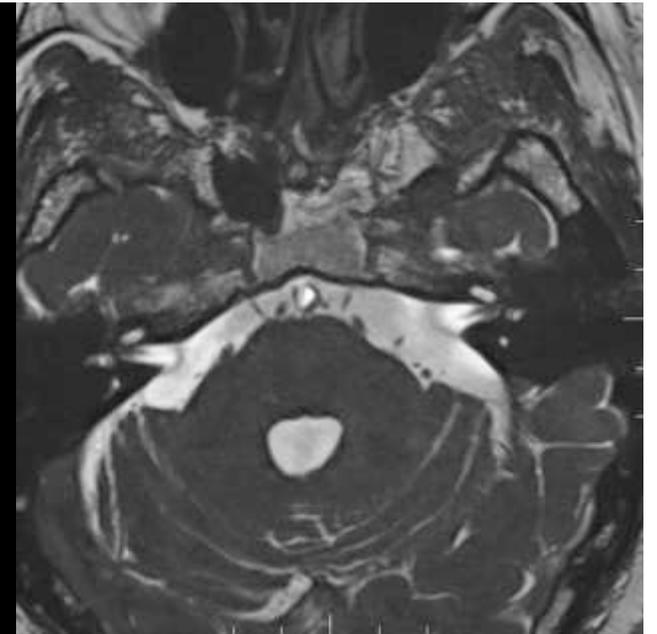

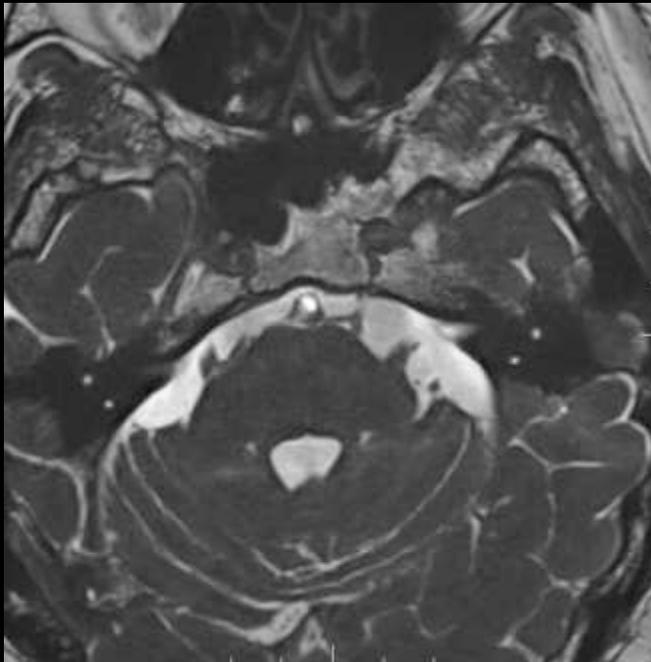

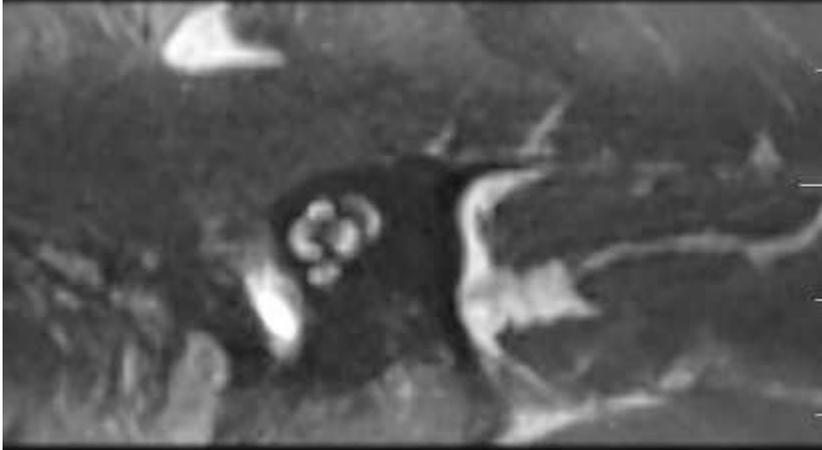

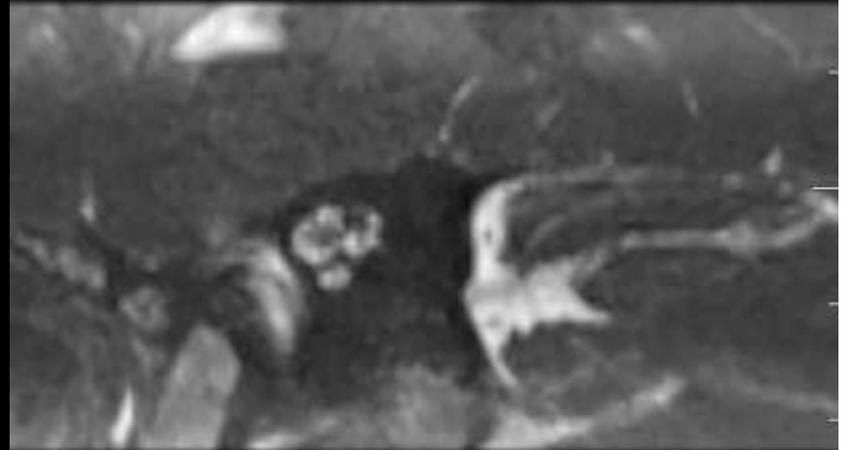

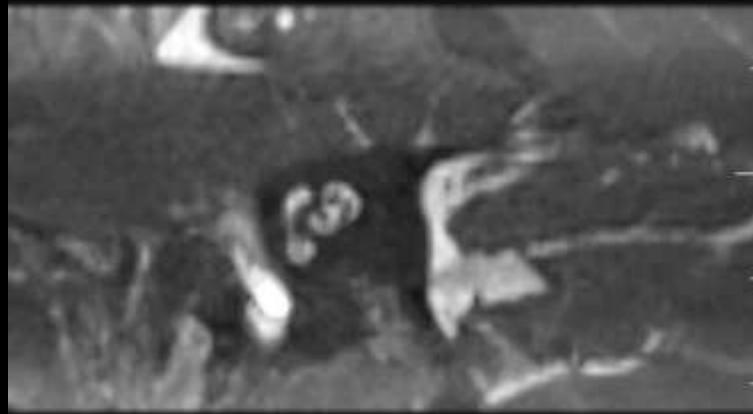

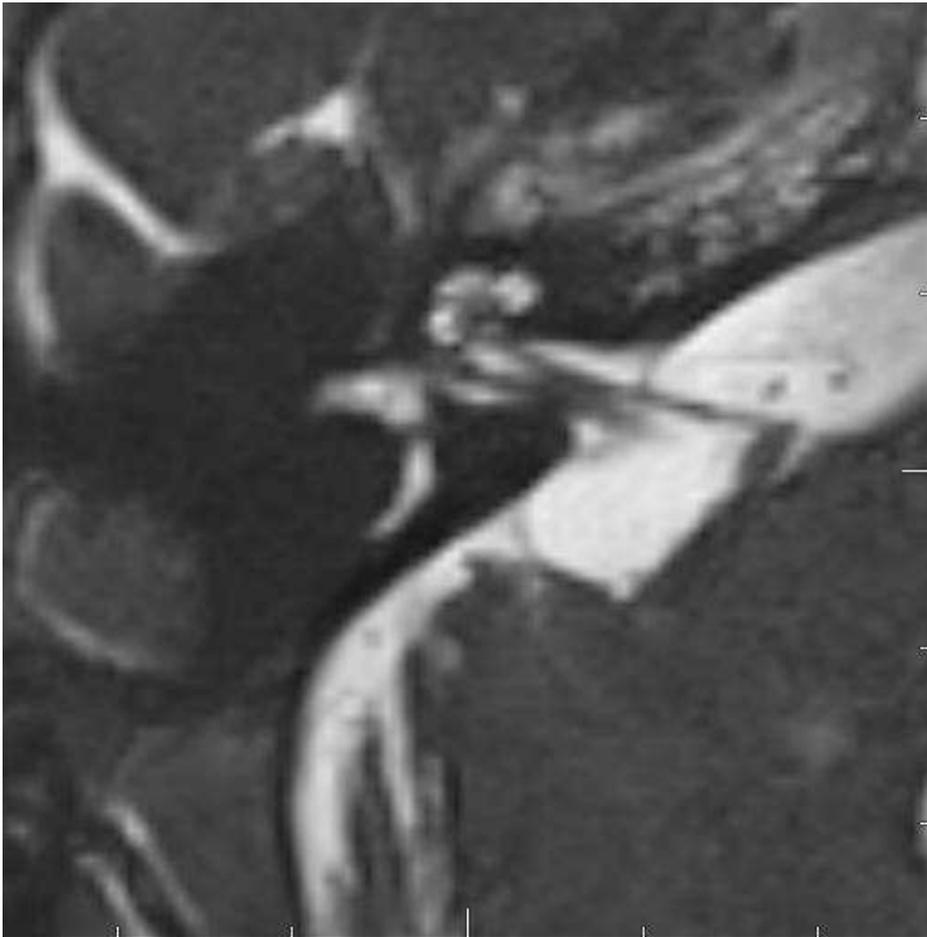

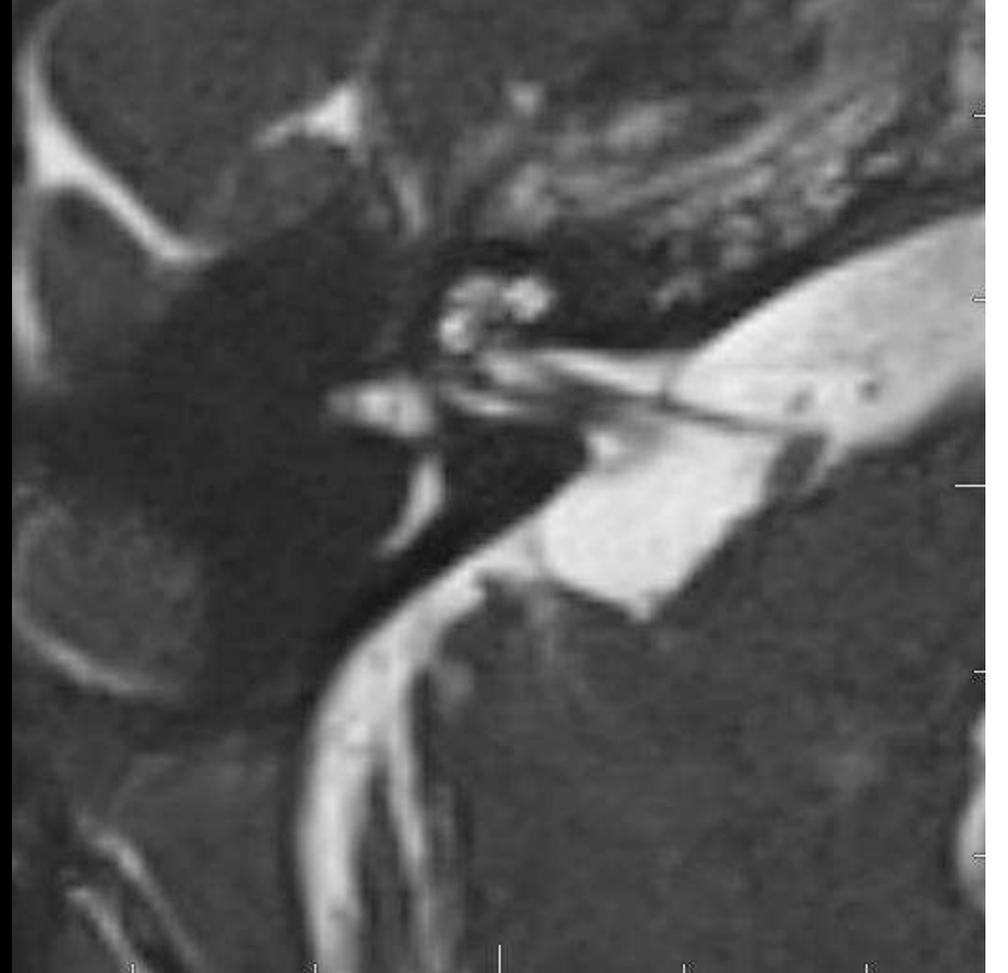

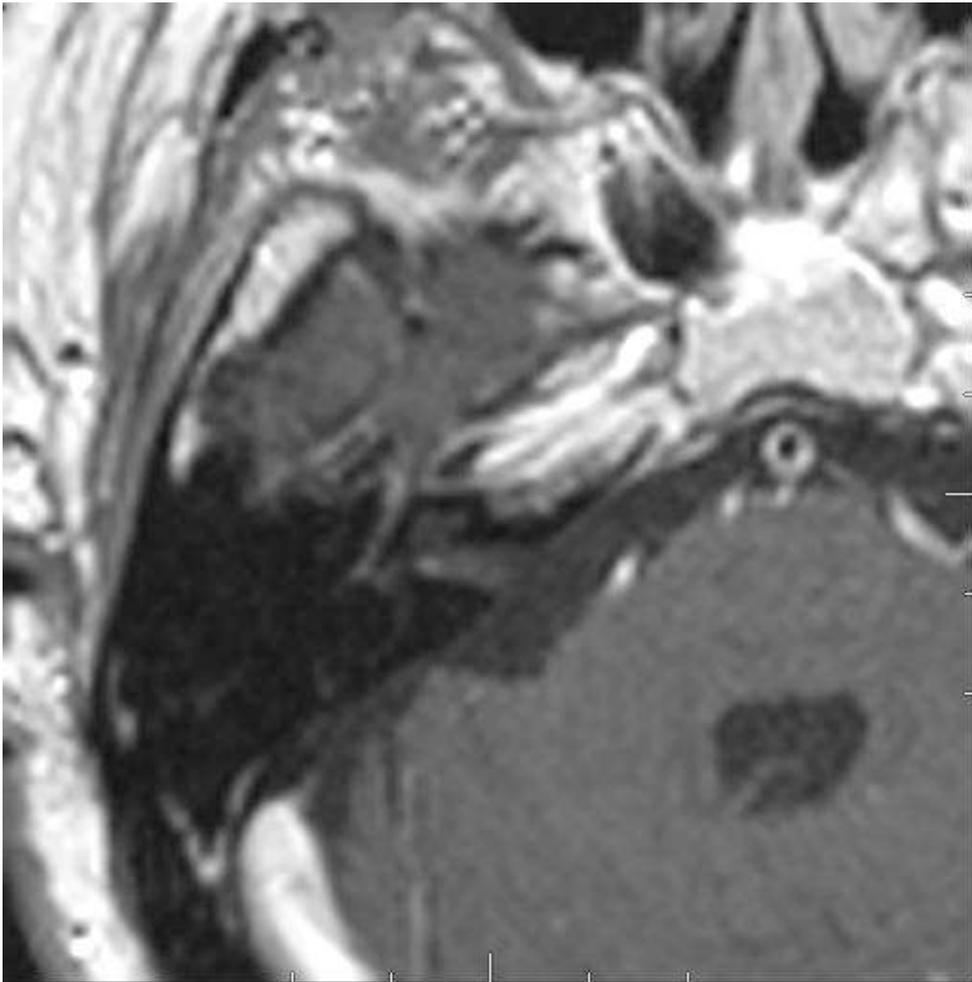

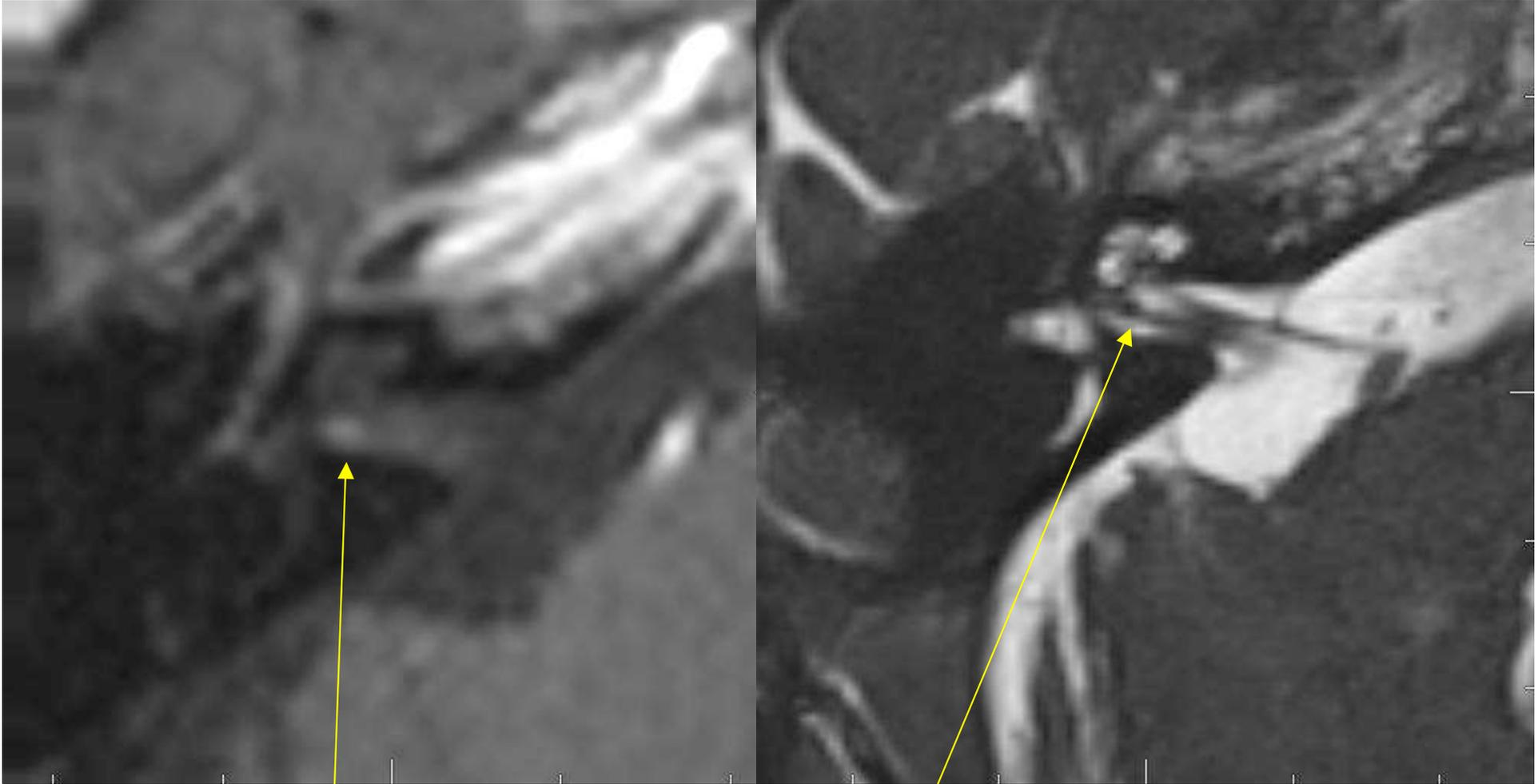

**MICRONEURINOME DU NERF VESTIBULAIRE SUPERIEUR  
POTENTIEL EVOLUTIF VARIABLE A SURVEILLER TOUS LES 2 ANS ?**

# CAS N°6

JF POUGET, N MERZOUGUI C MARTIN

- **FEMME DE 25 ANS.**
- **VERTIGES DEPUIS 10 ANS.**
- **SURDITE GAUCHE D'APPARITION RECENTE.**

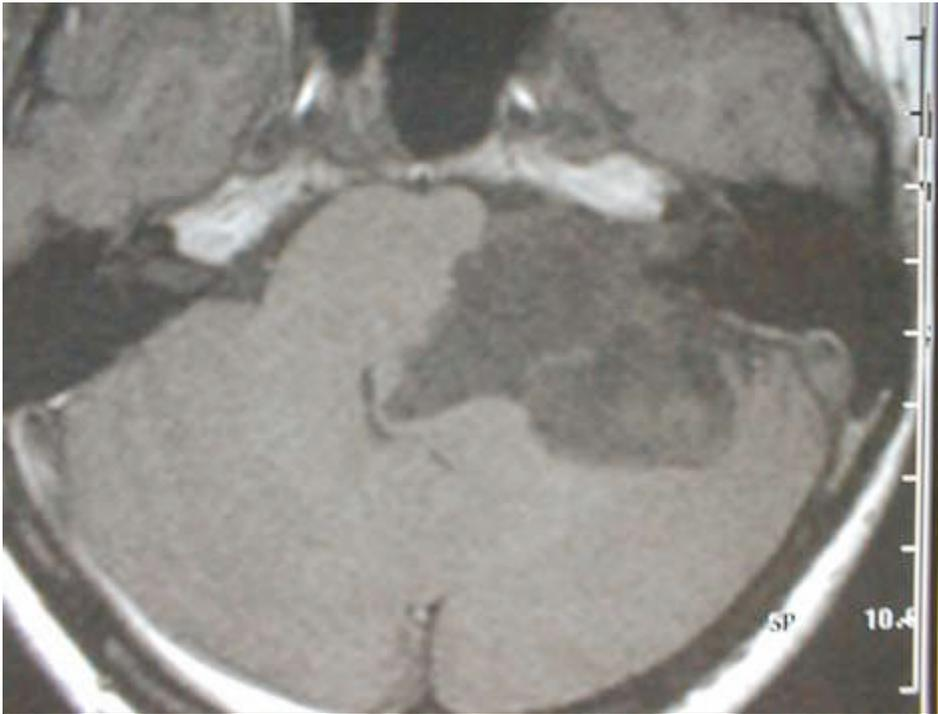

**T1**



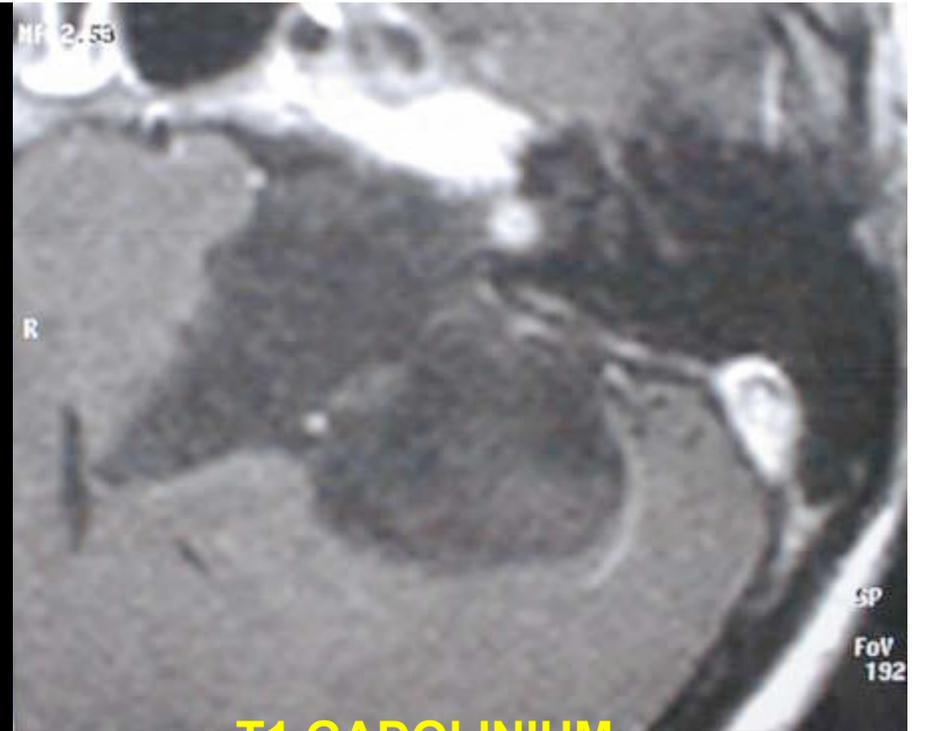

**T1 GADOLINIUM**







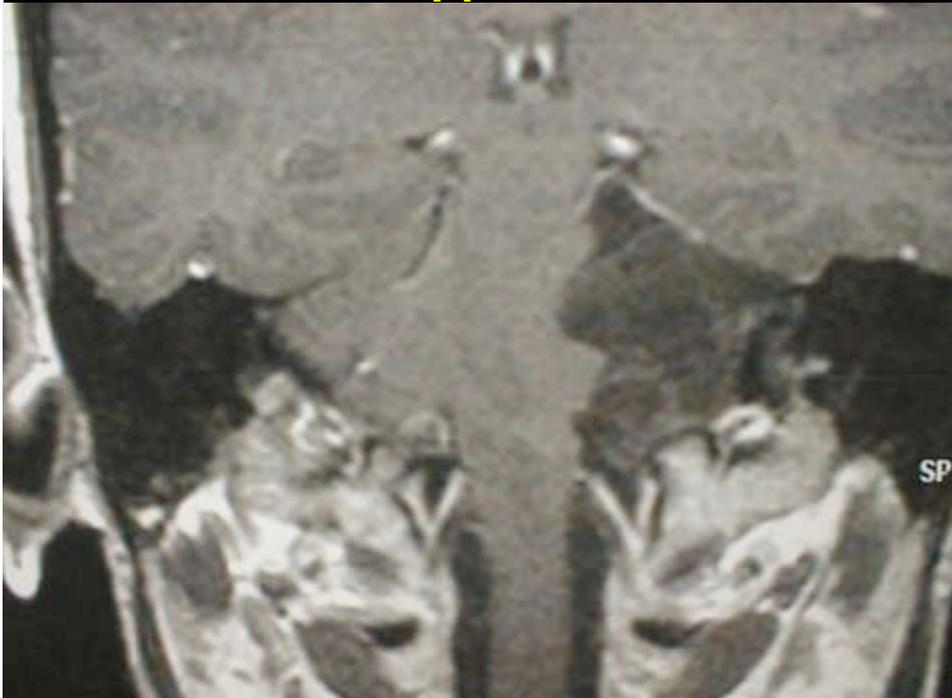

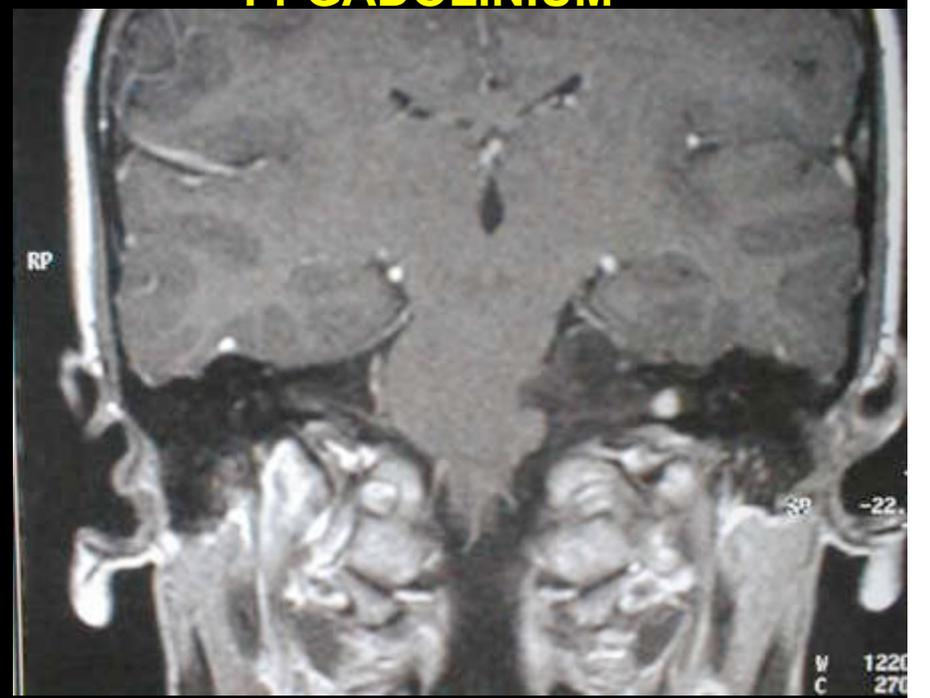

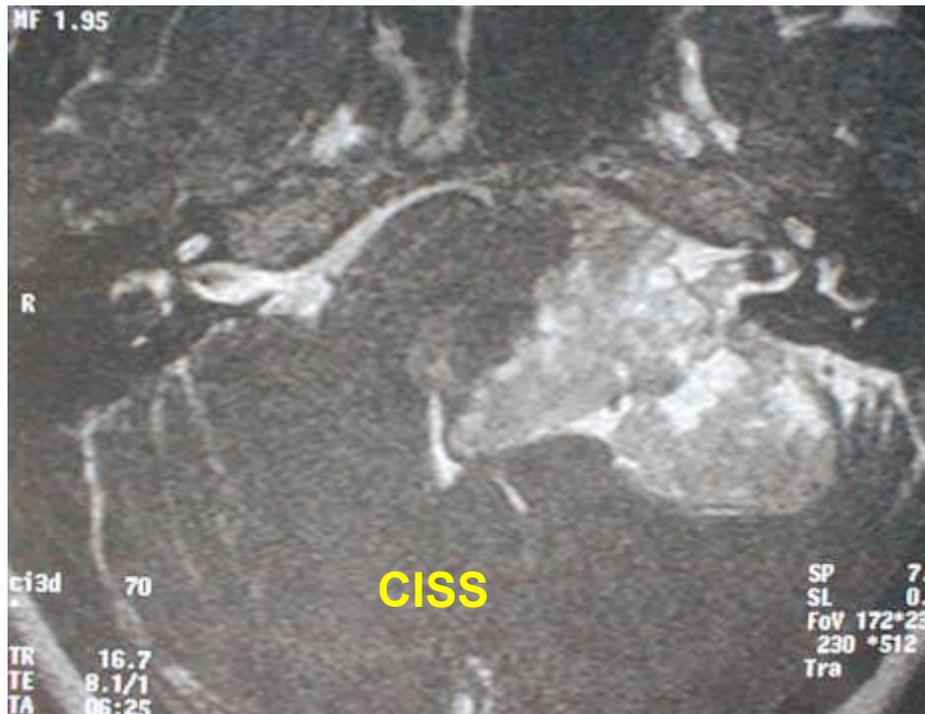

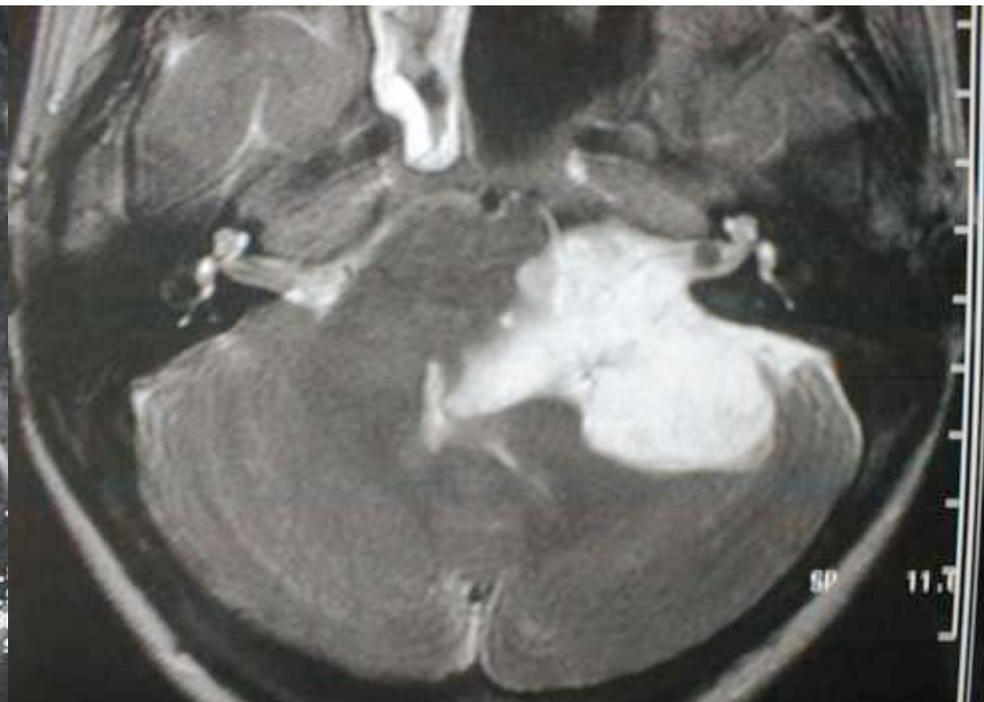

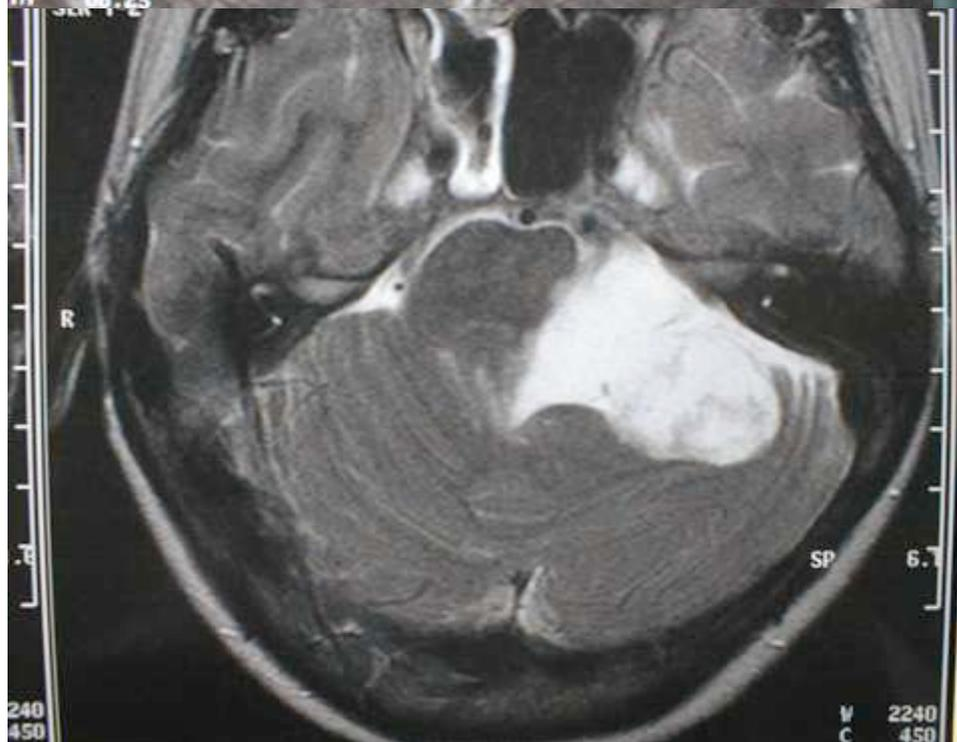

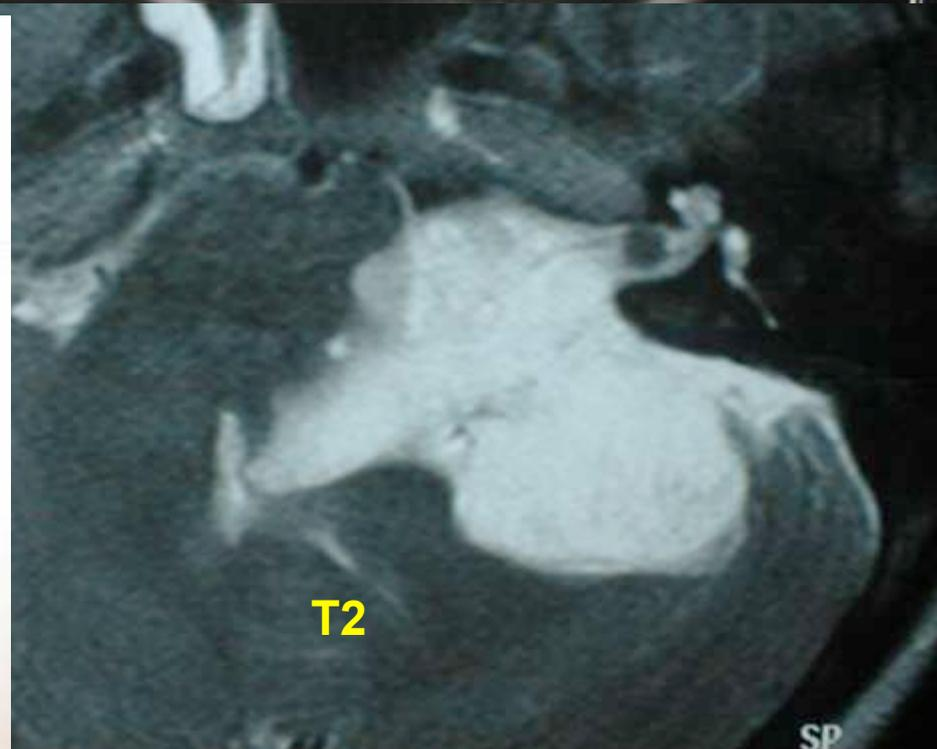

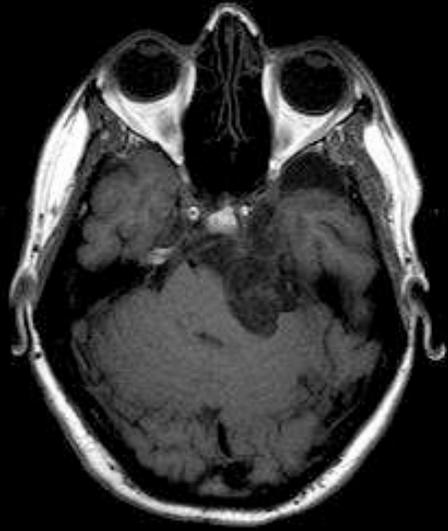

**T1**



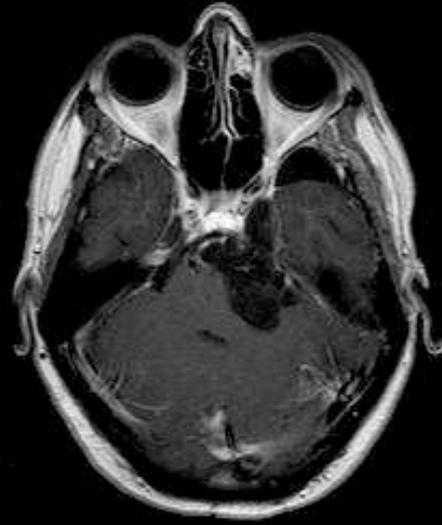

**T1 GADO**



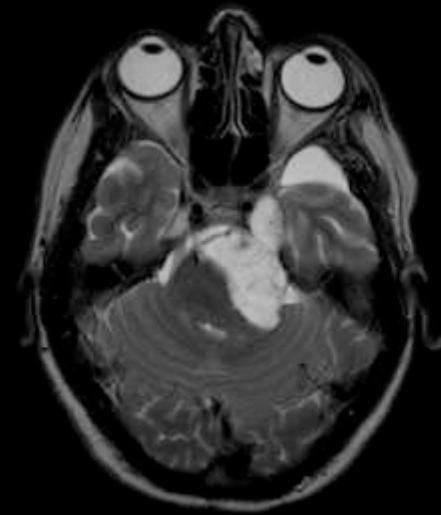

**T2**



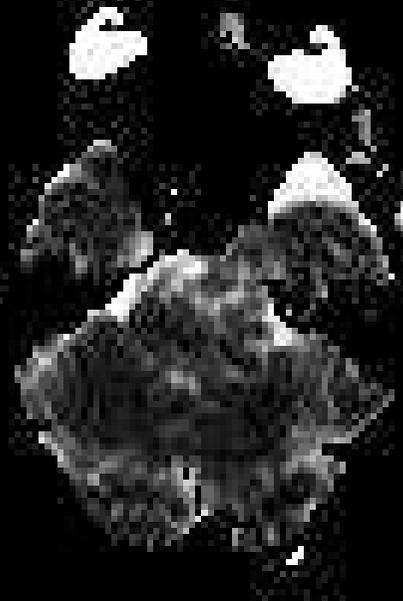

**FLAIR**



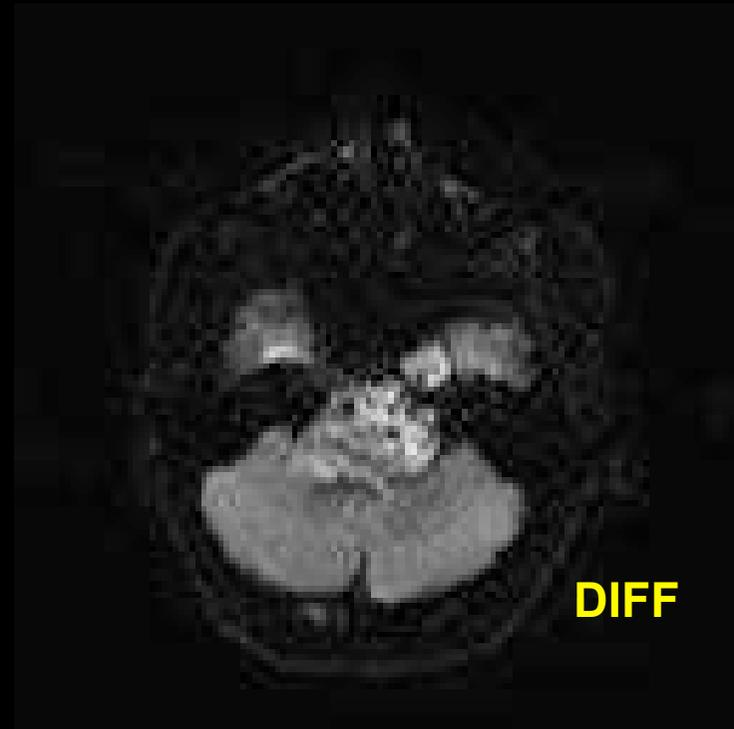

**DIFF**

- **KYSTE EPIDERMOIDE DE L'APC.**
- **NEURINOME DU MAI.**
- **KYSTE ARACHNOIDIEN TEMPORAL.**

# CAS N°7

JF POUGET, C VEYRET, C MARTIN

- **VERTIGES, SURDITE, ACOUPHENES**
- **AGGRAVATION PROGRESSIVE.**
- **HOMME DE 40 ANS.**

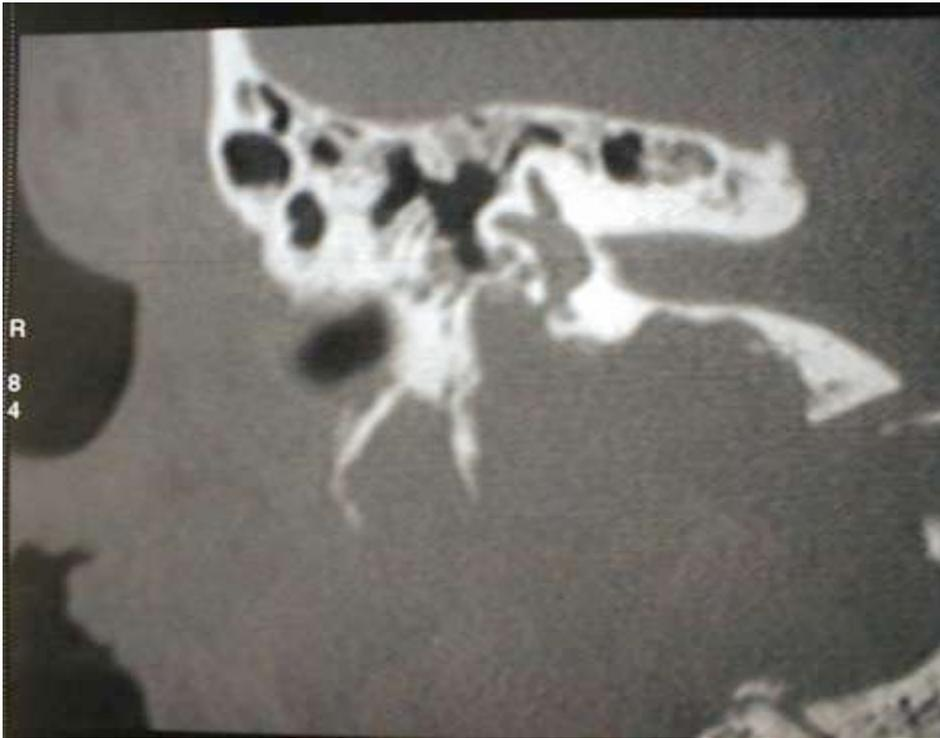

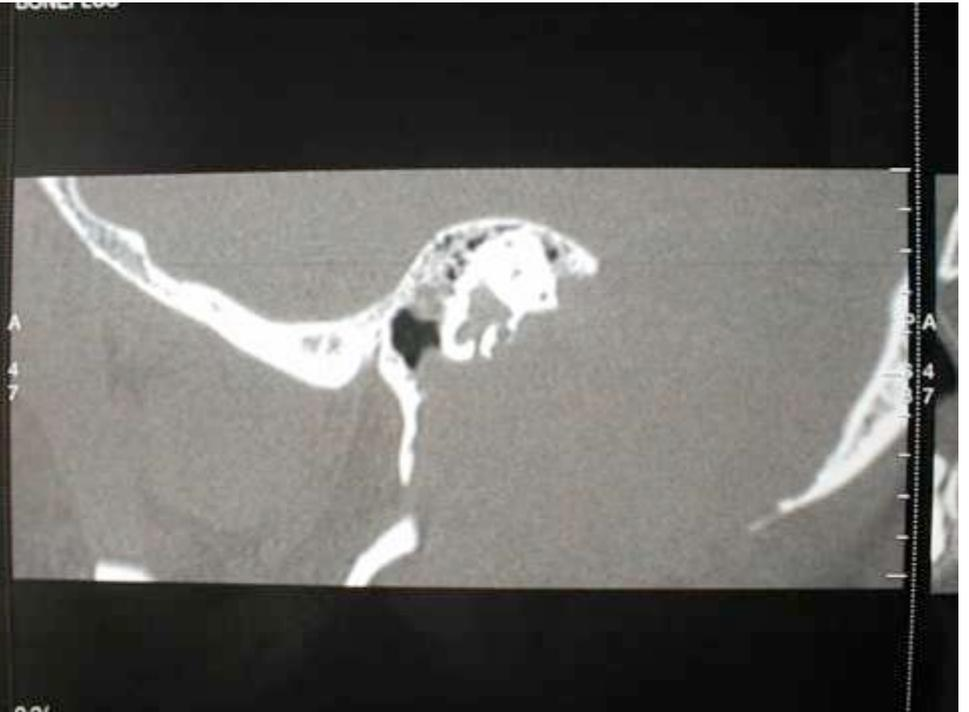

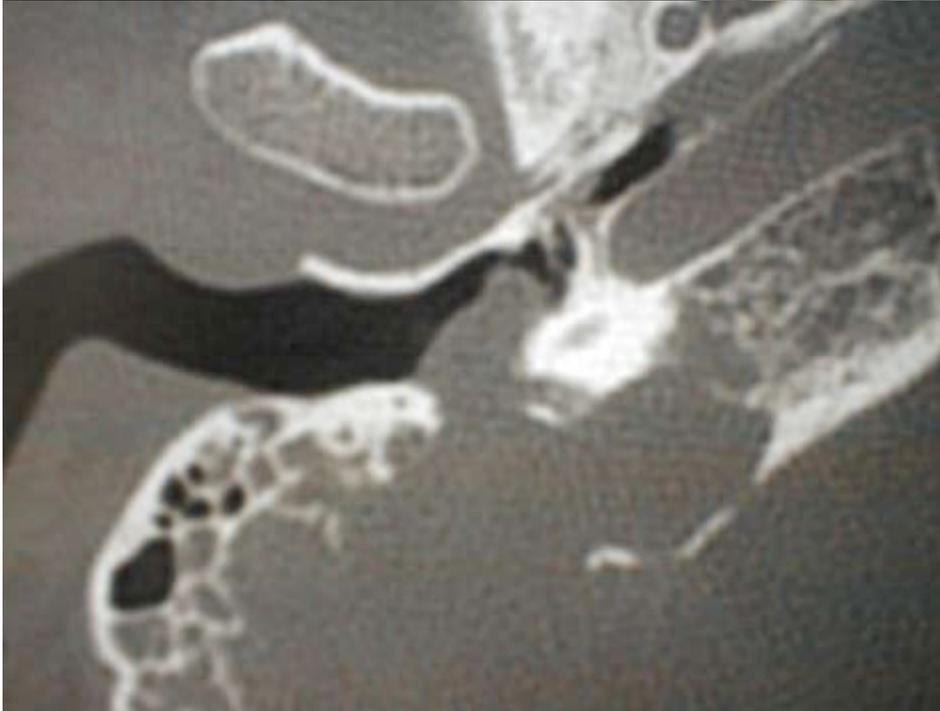

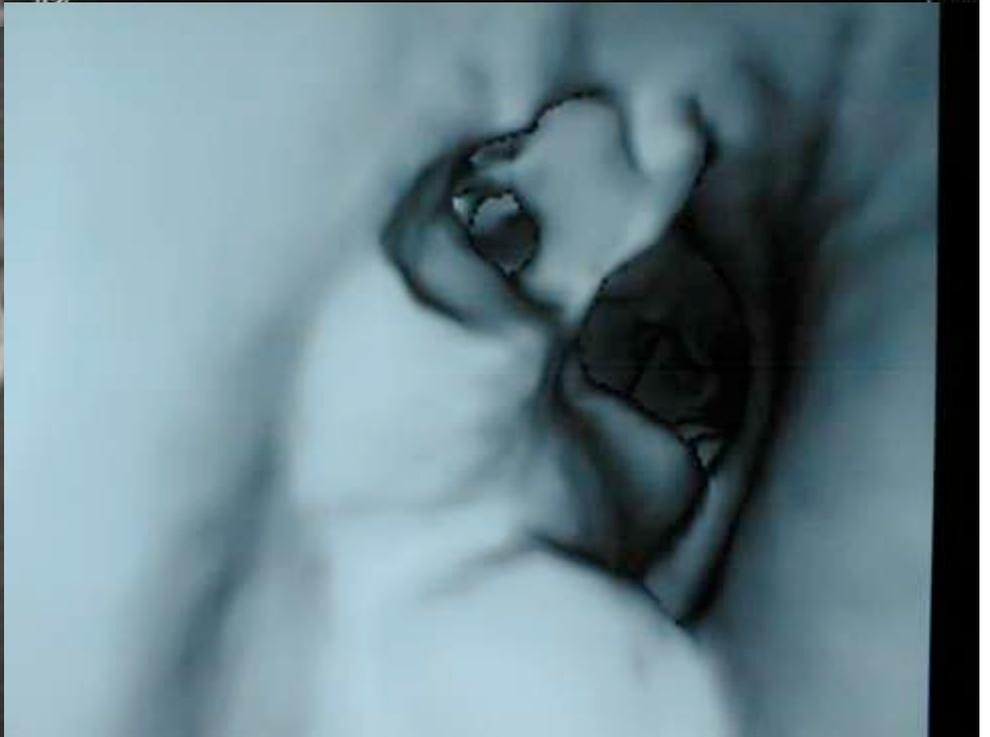

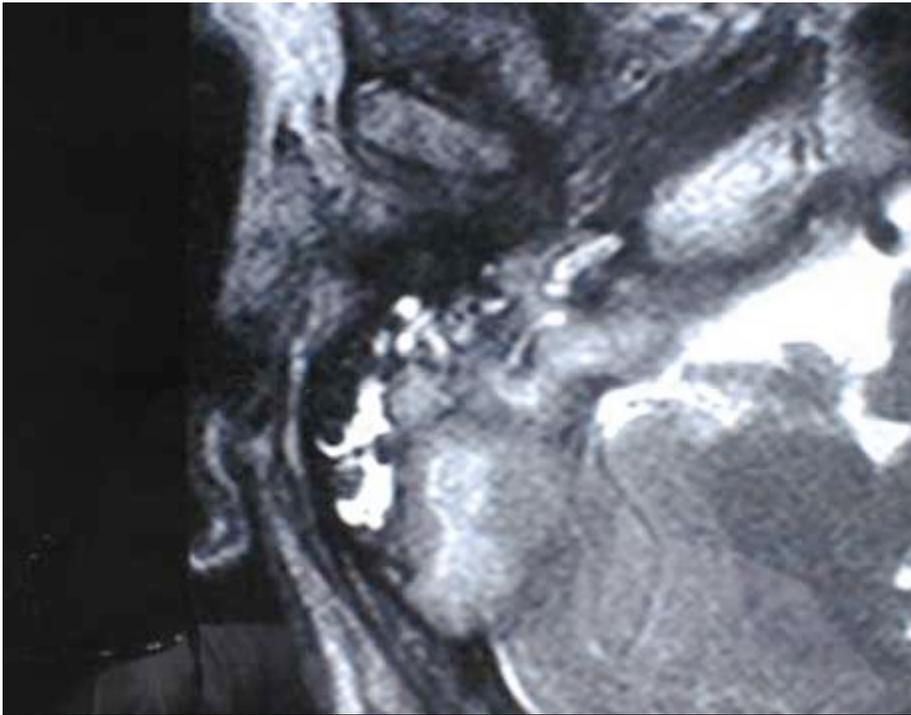

RH

MF 0.84

TR 550.0

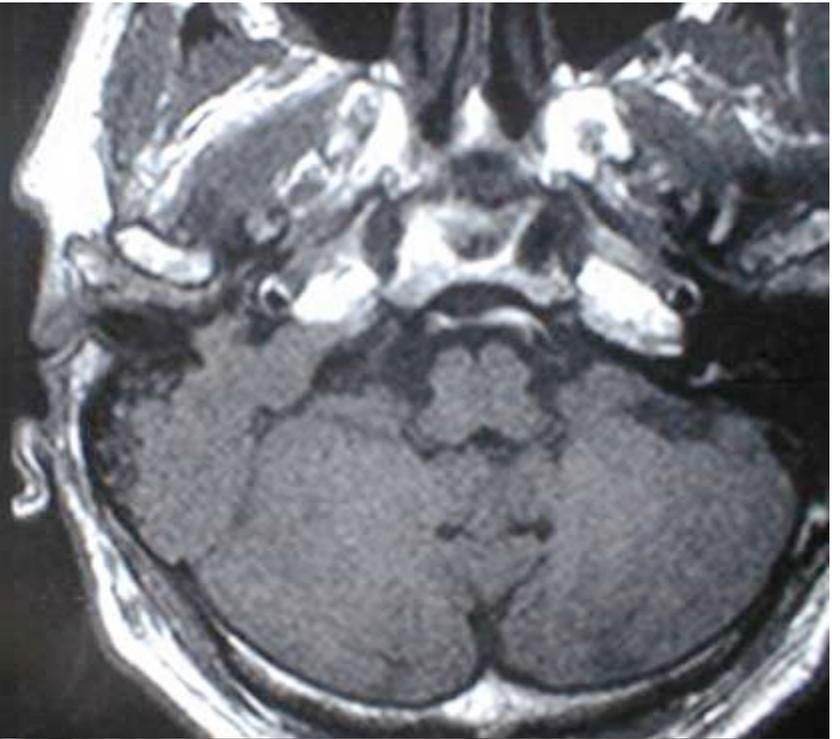

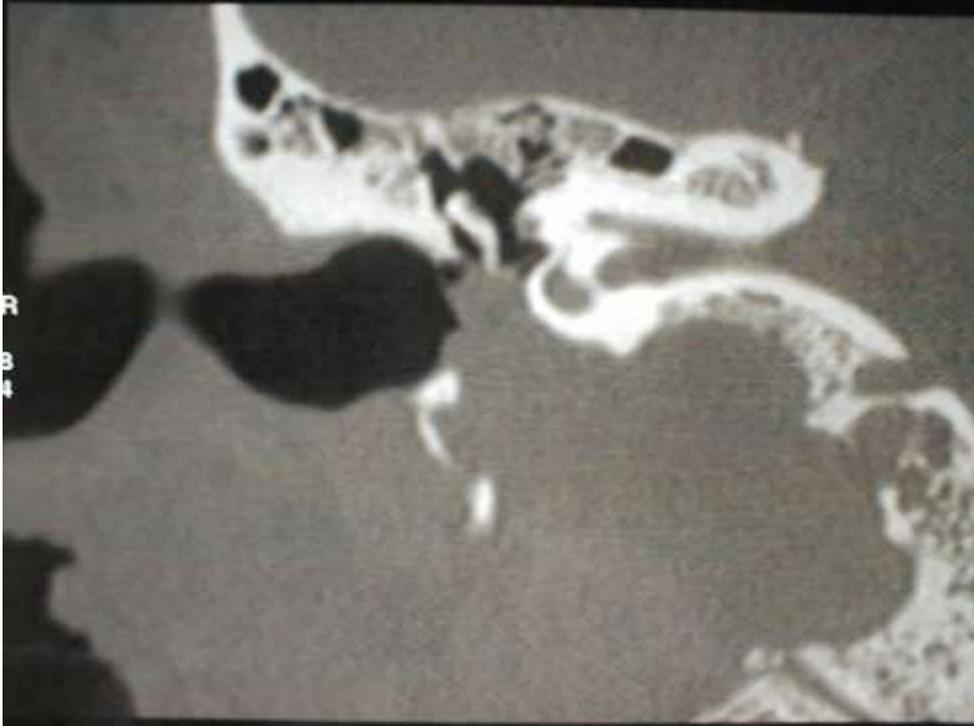

R

MF 0.99

TR 550.0  
TE 17.0  
TA 03:57  
BW 130.0  
W/ND



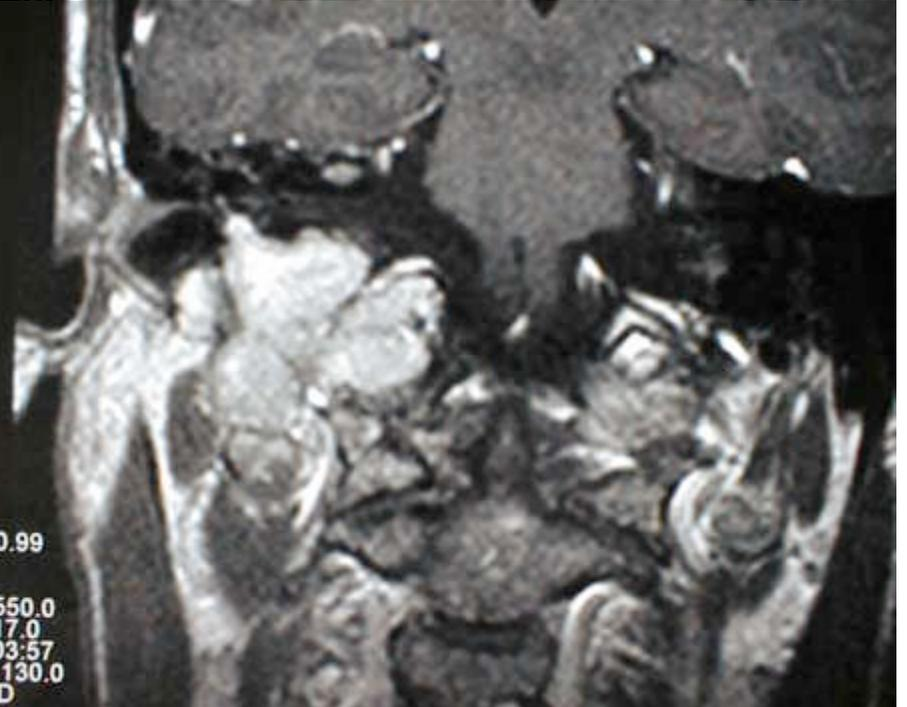

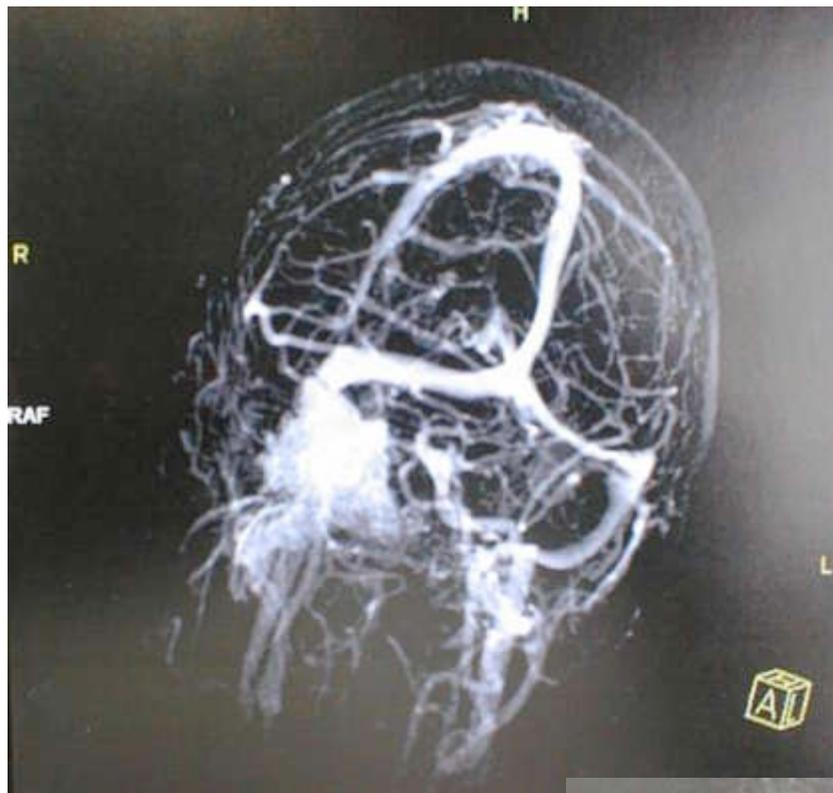

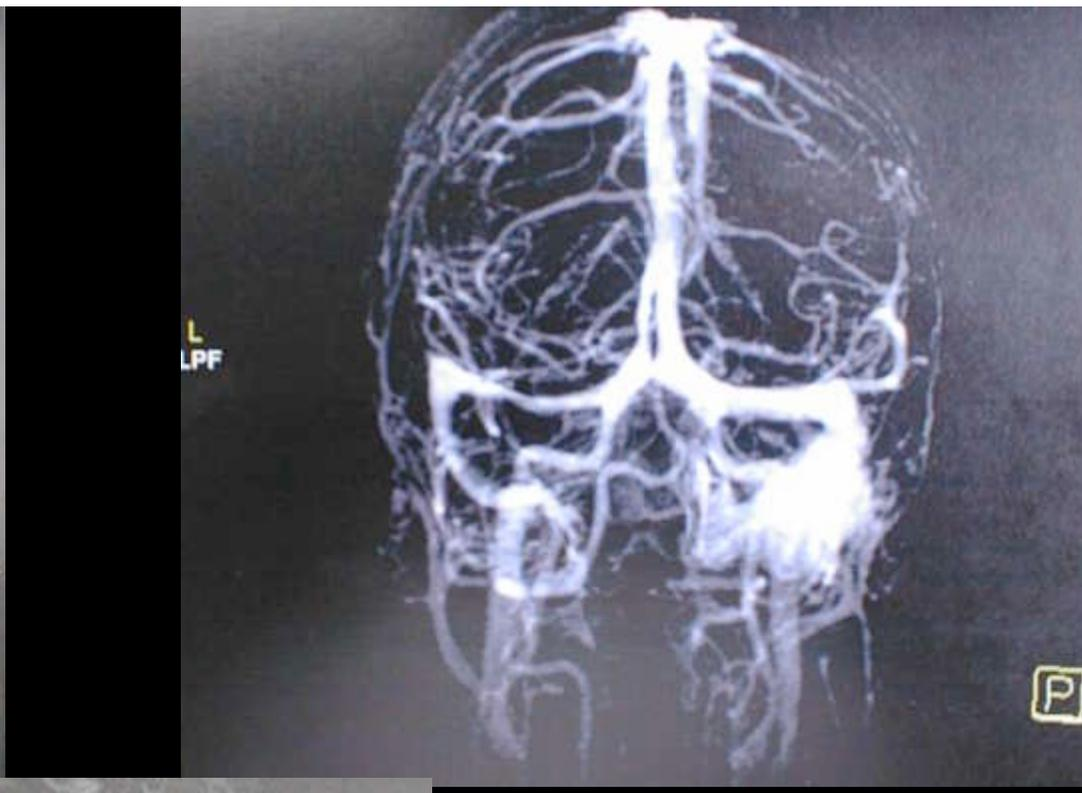

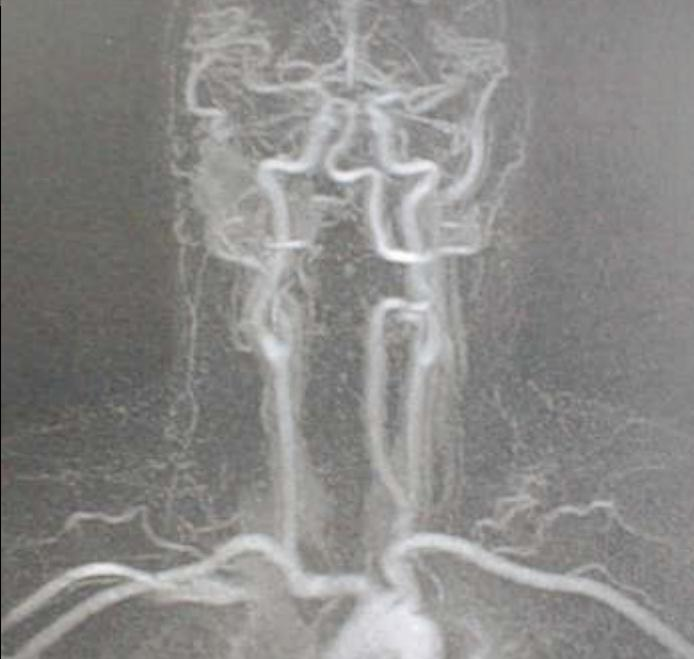

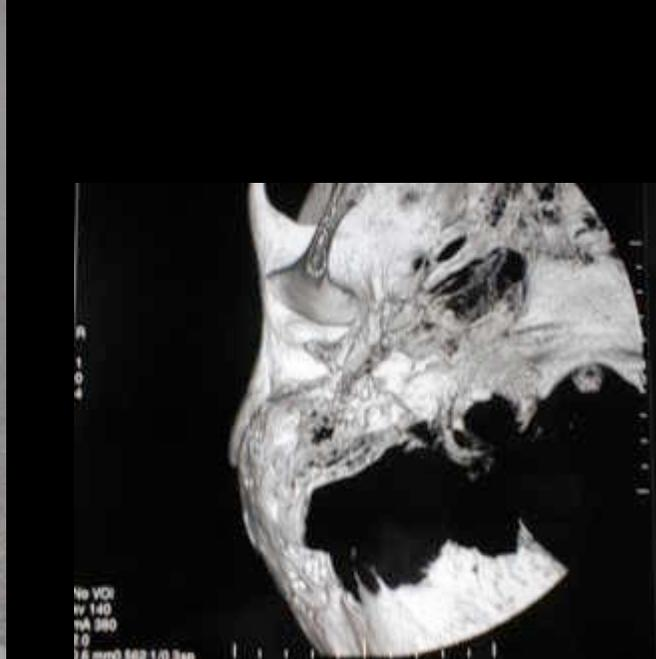

- **PLASMOCYTOME DU ROCHER**

# CAS N°8

JF POUGET, T GUICHARD

- **HOMME DE 70 ANS.**
- **BILANTE IL Y A 15 ANS POUR GENE A LA DEGLUTITION SANS RESULTAT.**
- **AGGRAVATION DEPUIS 2 ANS.**









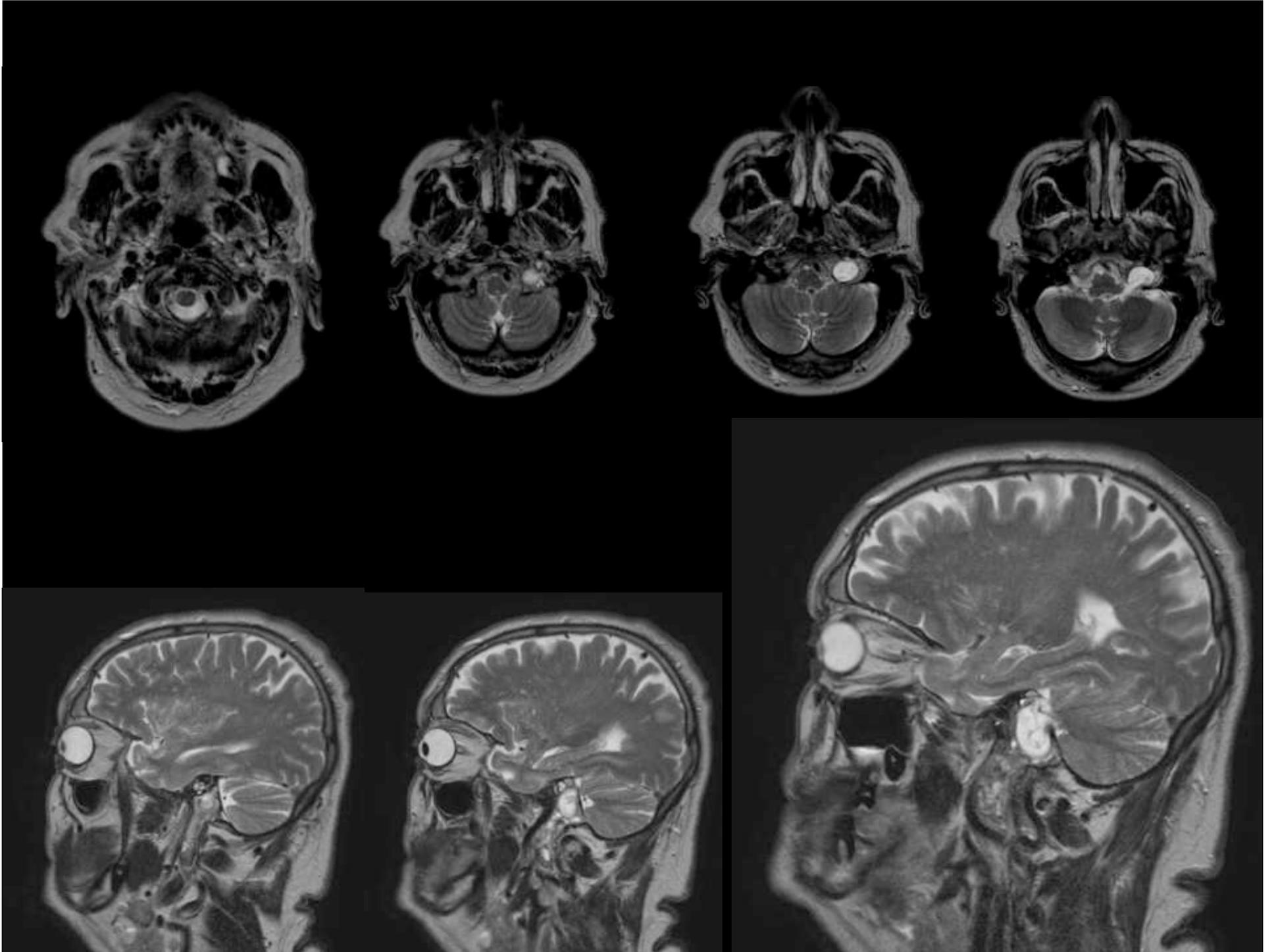

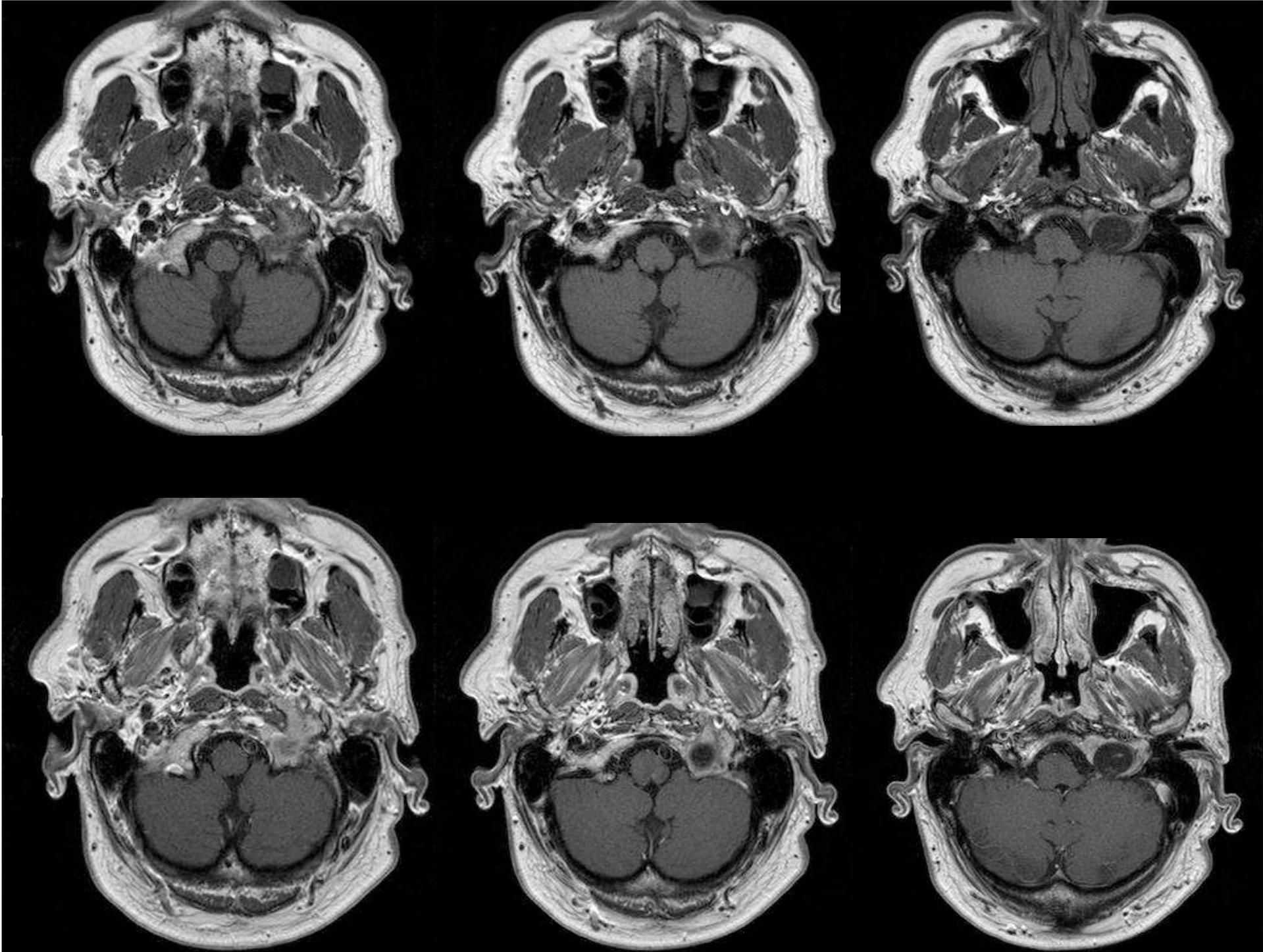

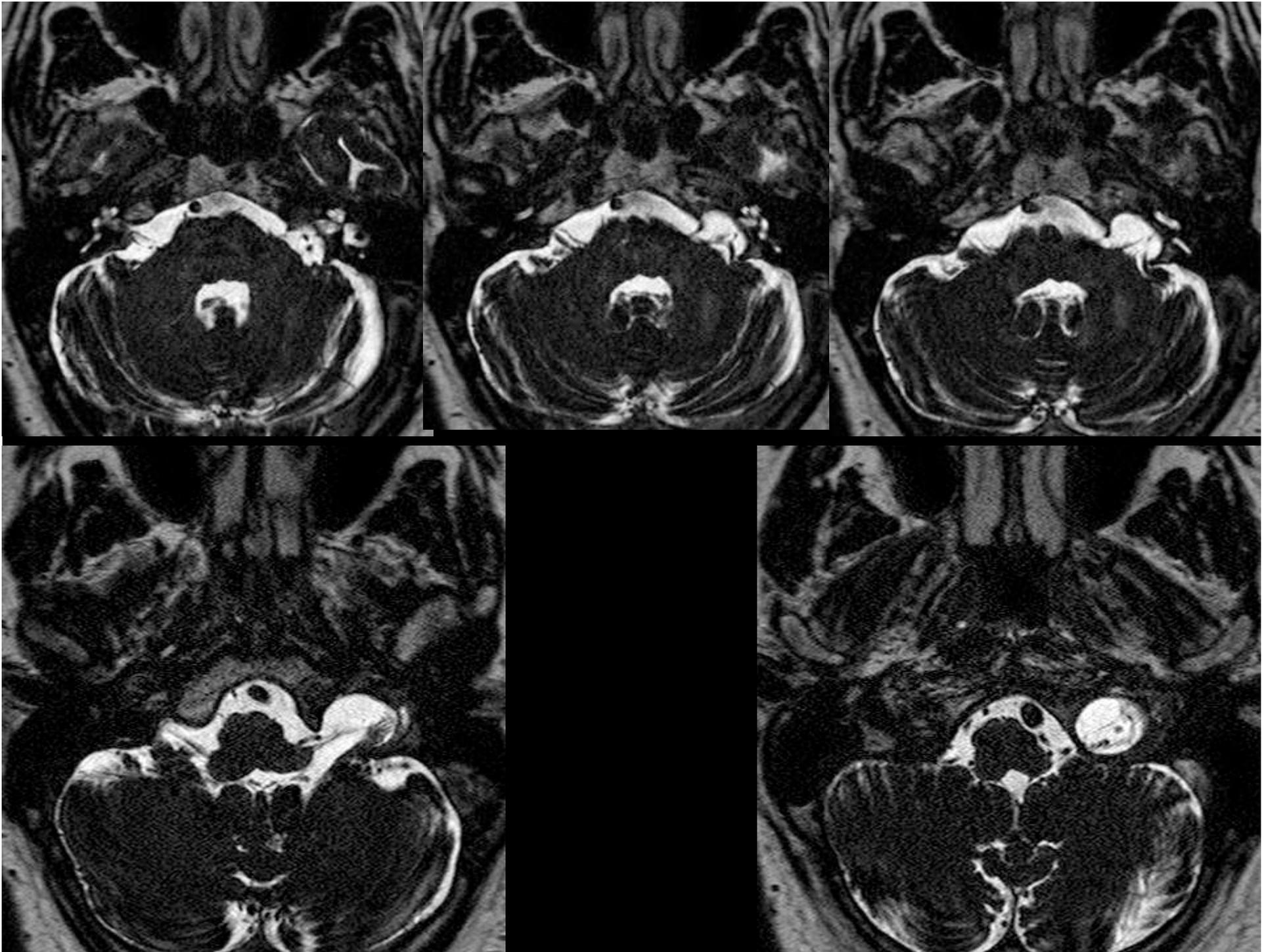

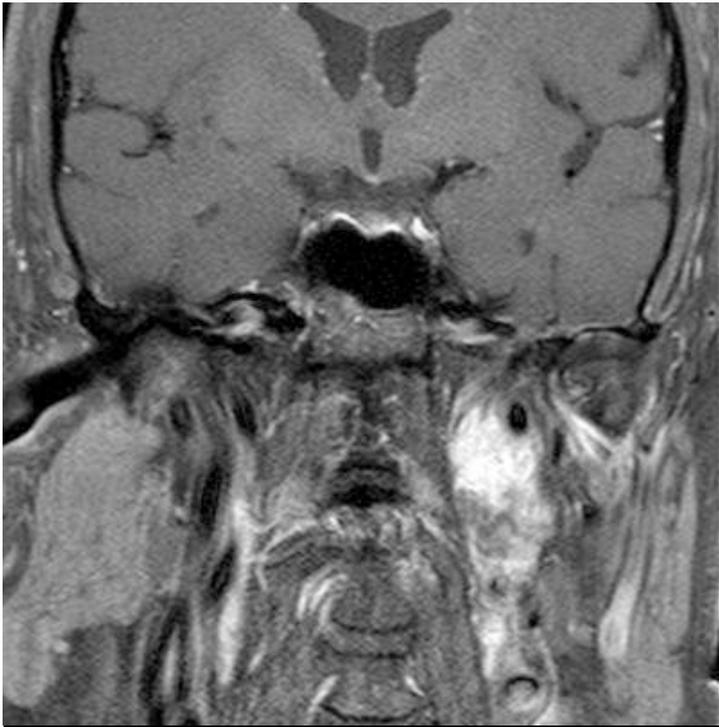

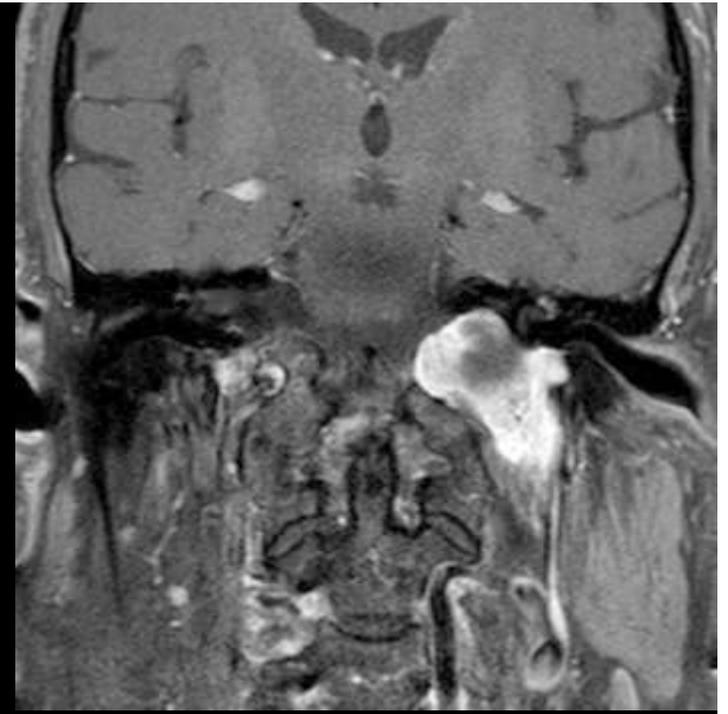

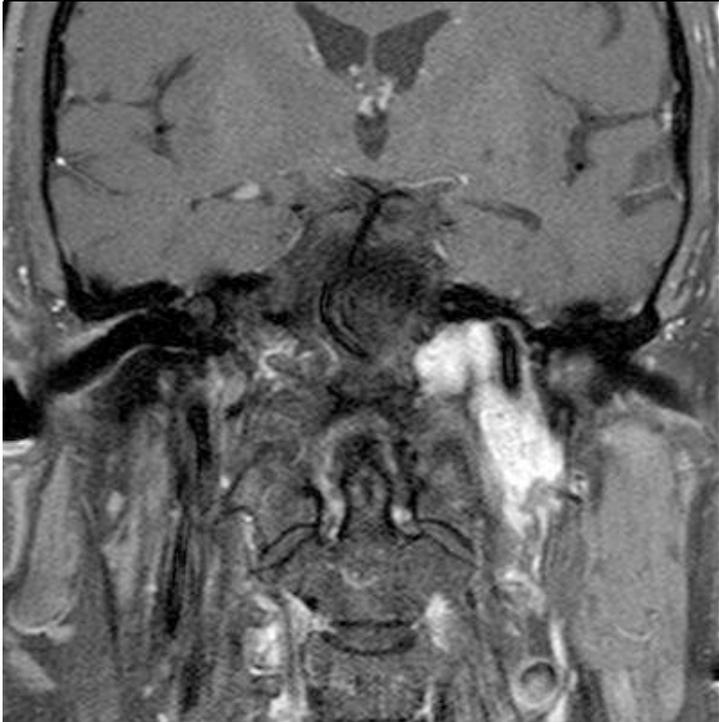

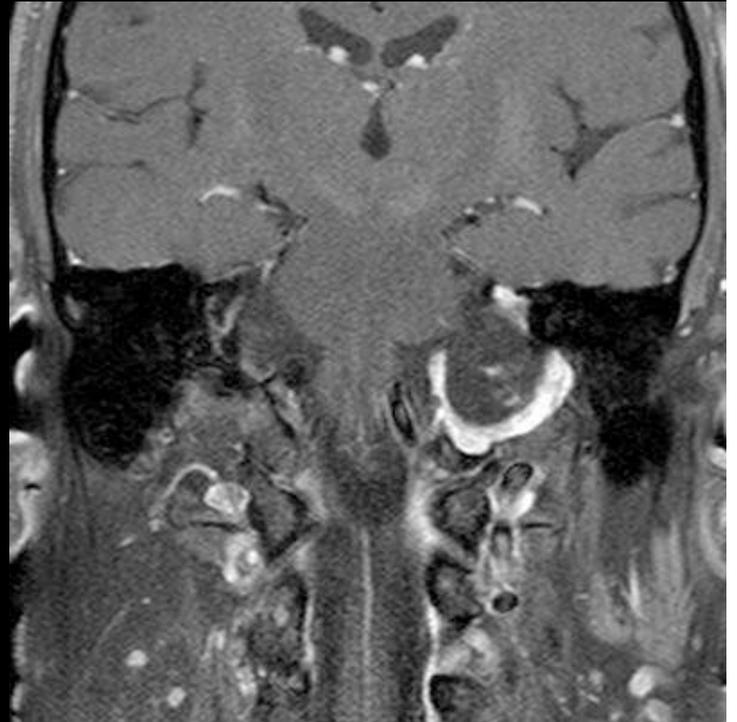

- **NEURINOME DES NERFS MIXTES**

# Tumeur temporale extra-parenchymateuse

- Homme 40 ans
- Paralysie faciale droite progressive
- Absence d'antécédent ou d'orientation diagnostique

# Tumeur temporale extra-parenchymateuse



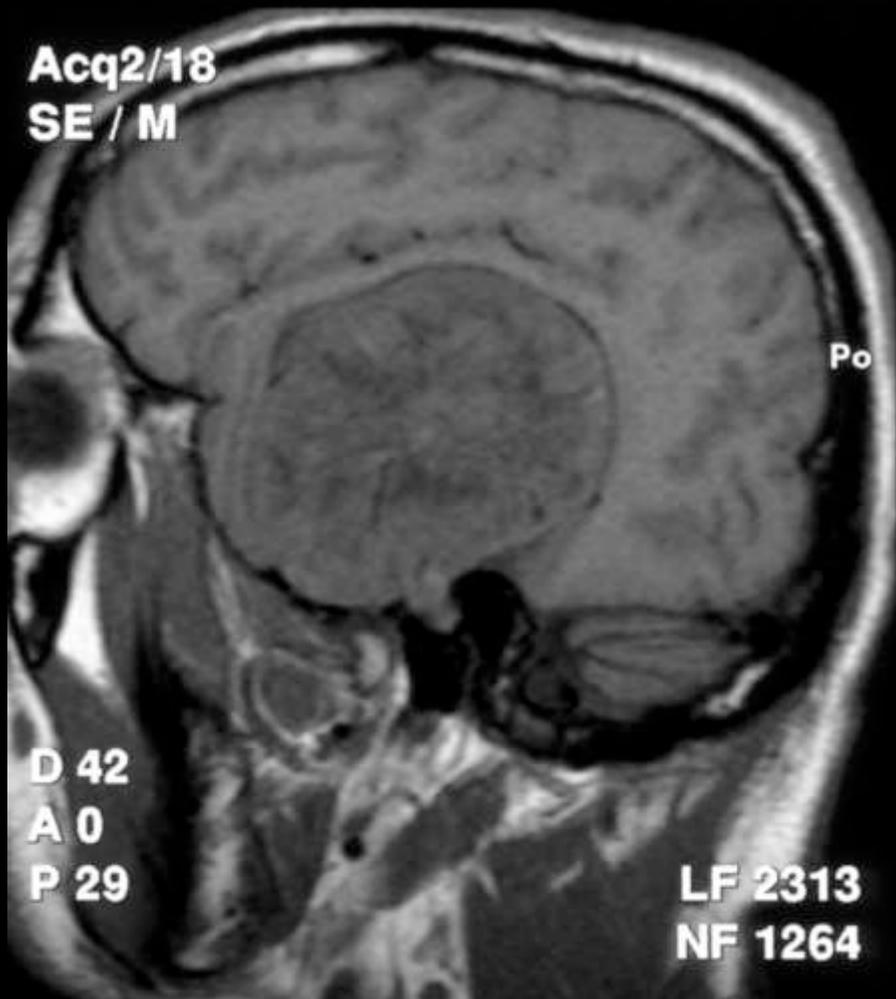

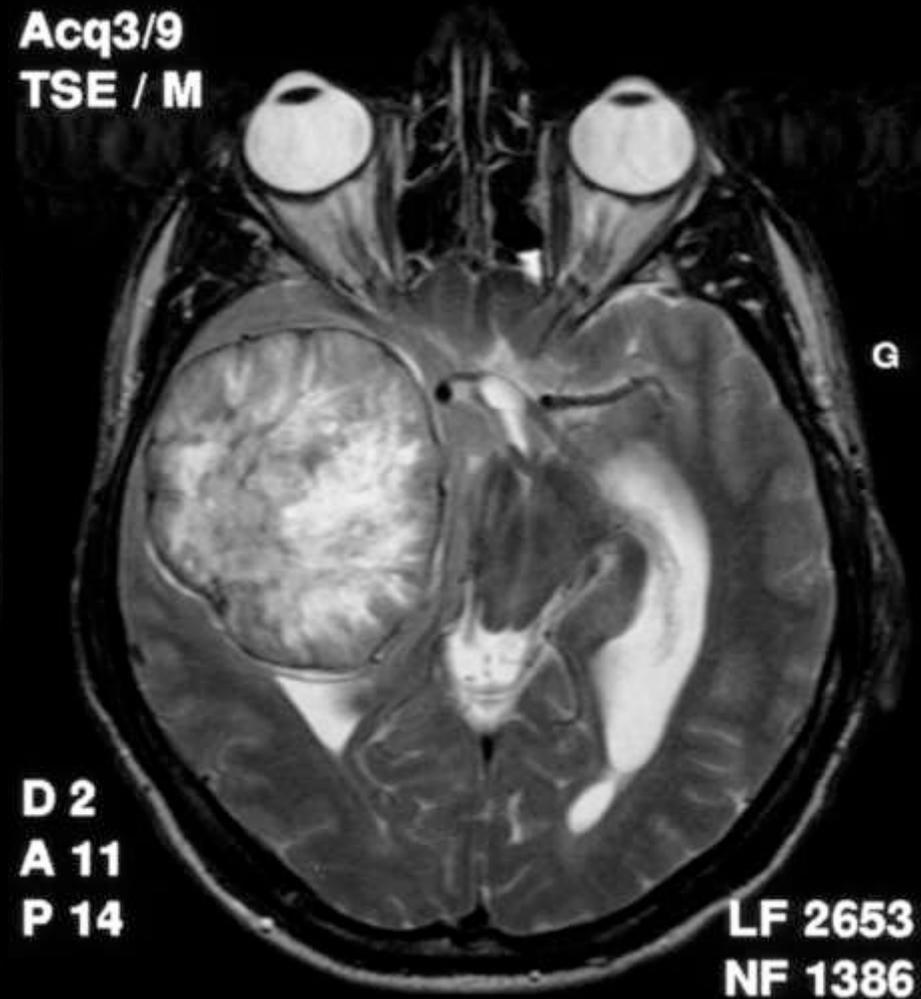

# Tumeur temporale extra-parenchymateuse



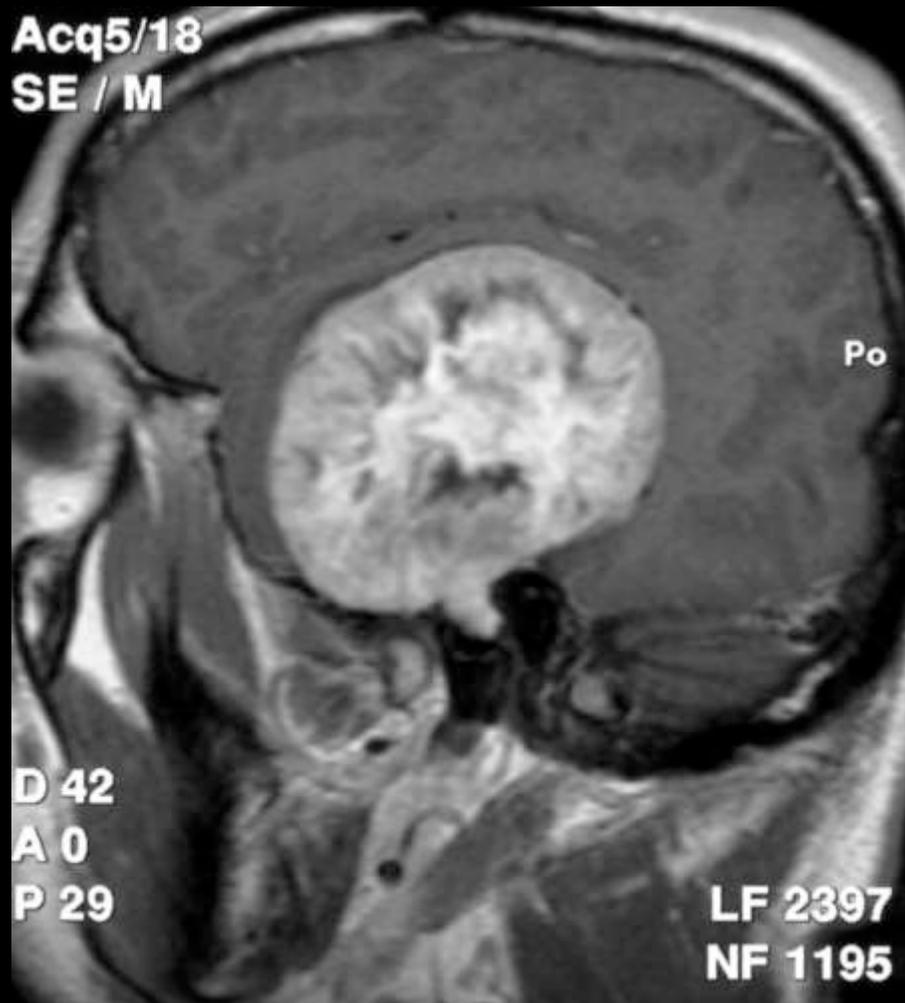

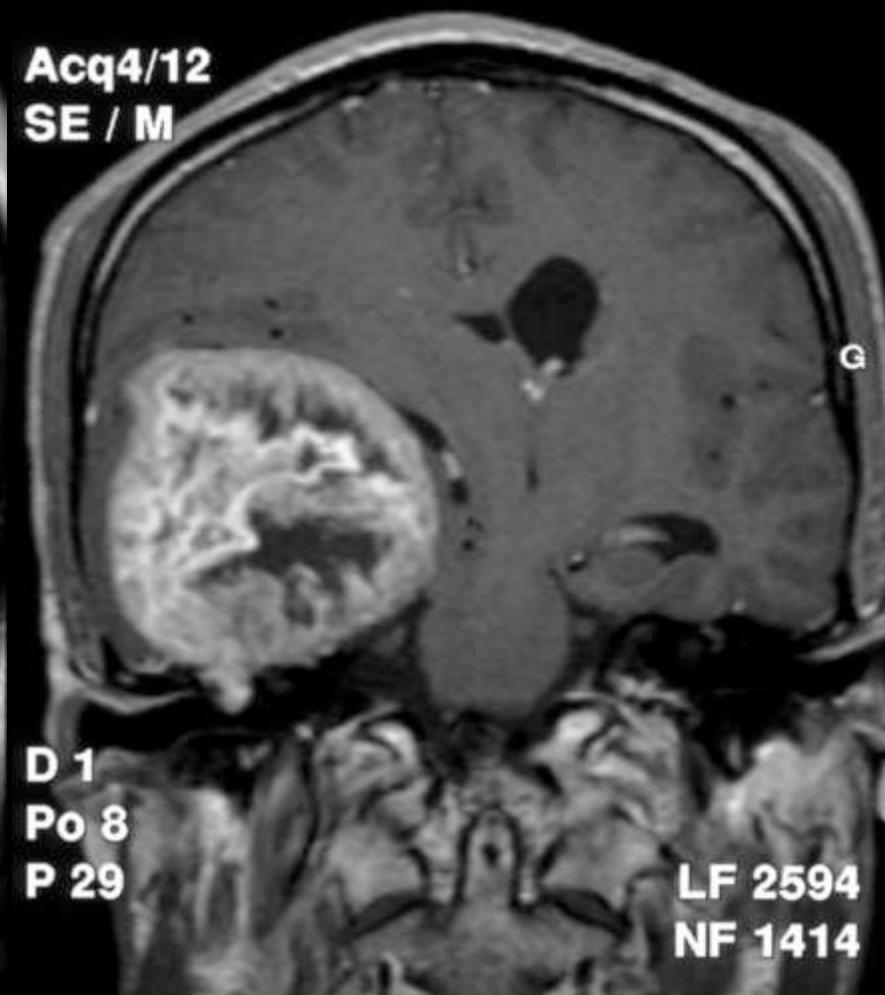

# Tumeur temporale extra-parenchymateuse



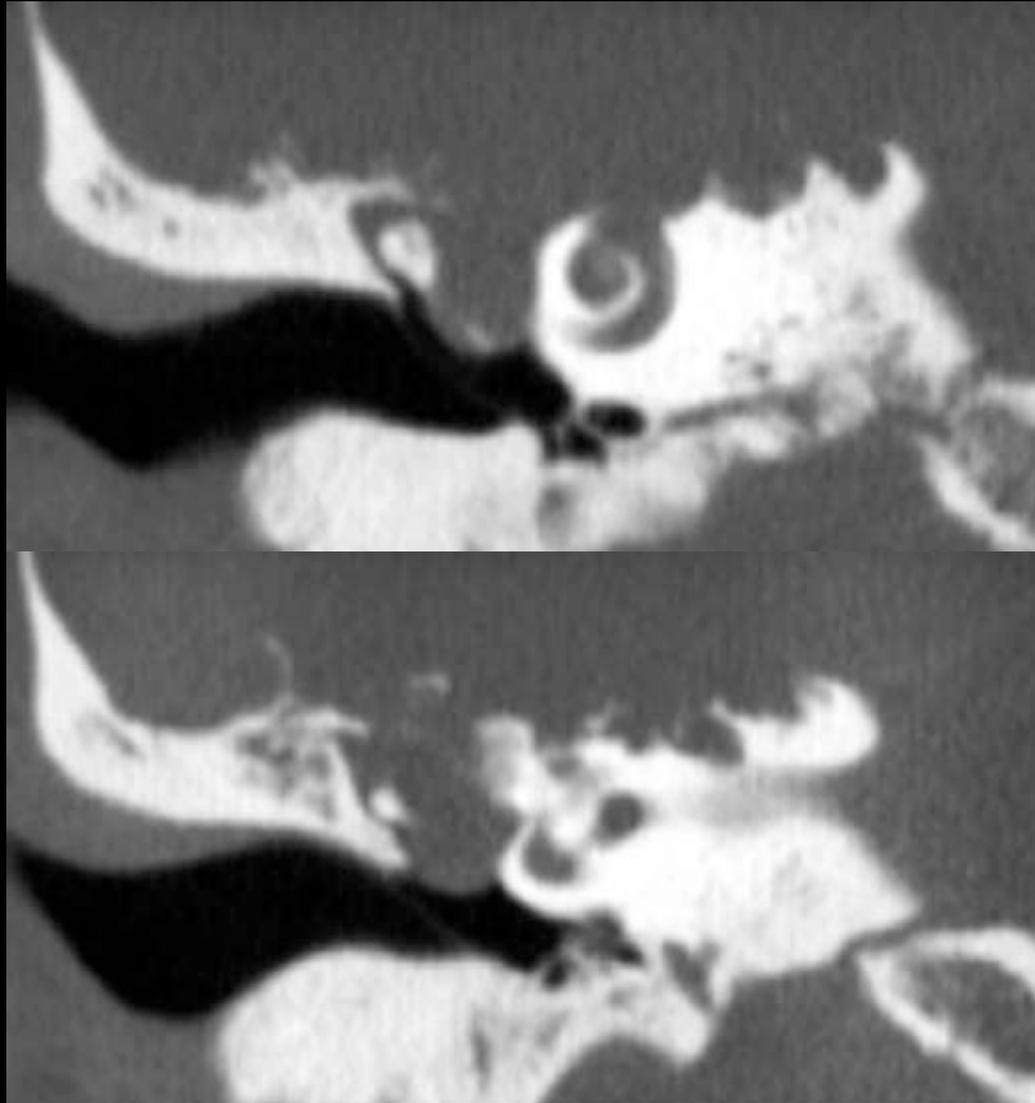

# Tumeur temporale extra-parenchymateuse



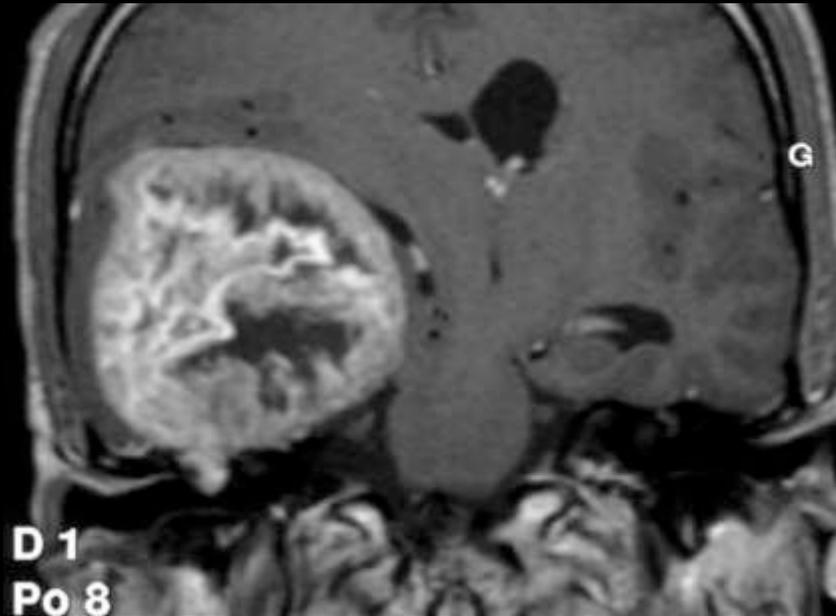

- Schwannome développé aux dépens du nerf pétreux

