Patient de 59 ans

Hemiplegie droite avec aphasie

Debut des signes 10H30 arrivé à 13H15

NHISS22

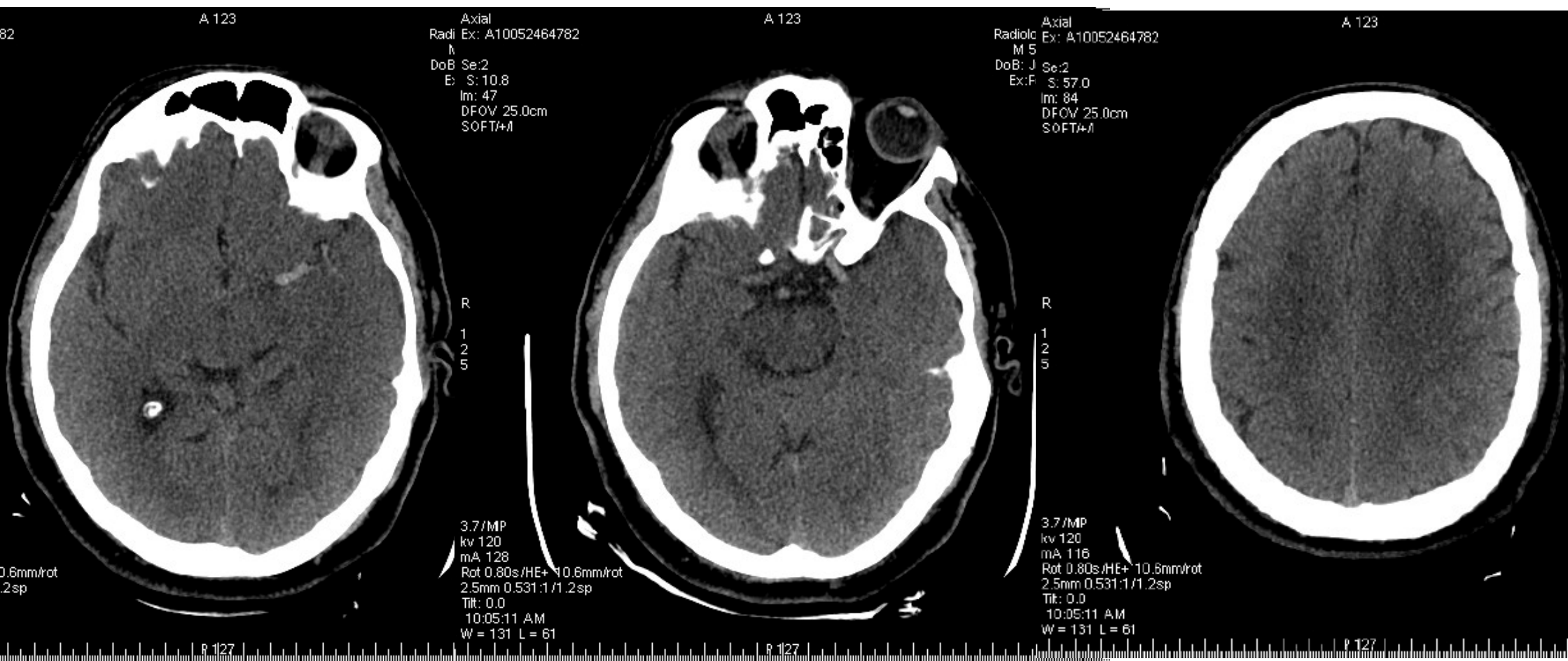

TDM SANS INJECTION

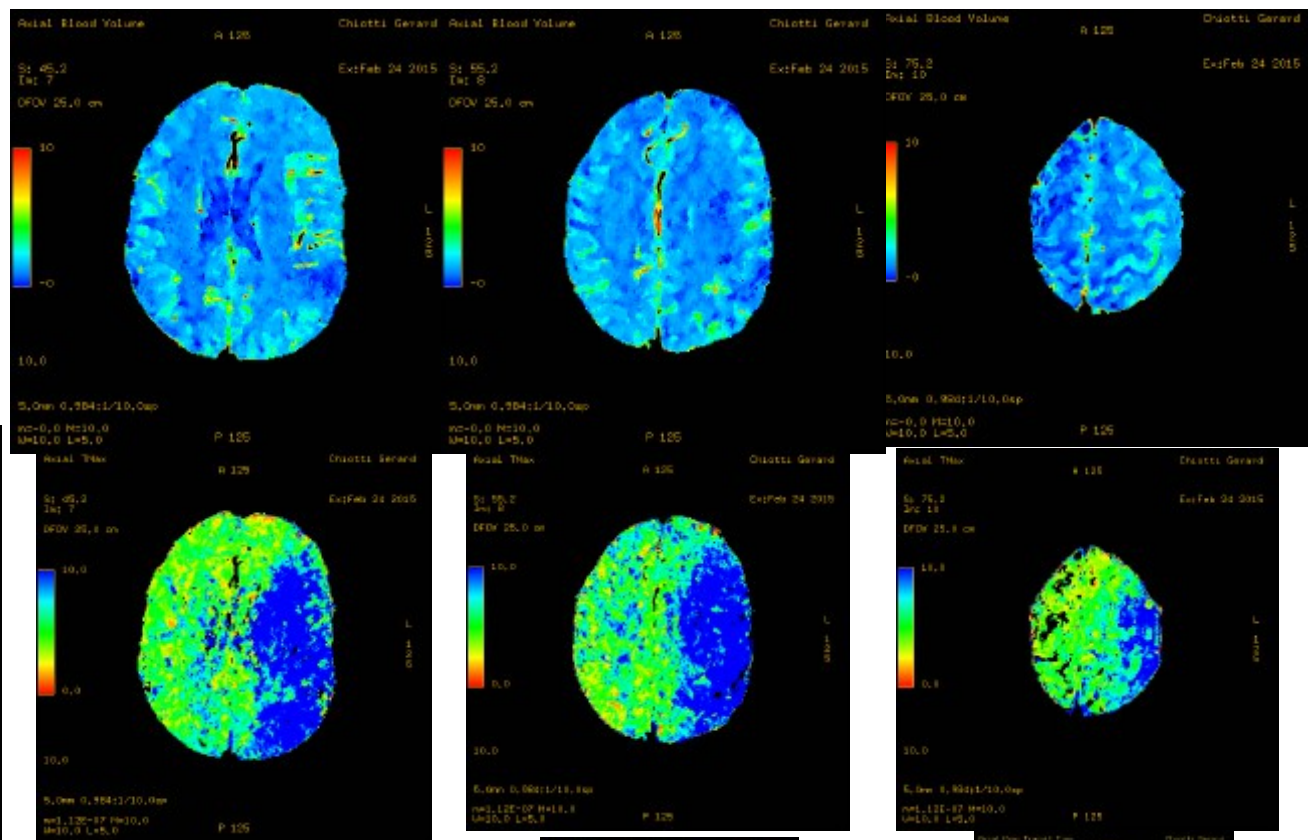

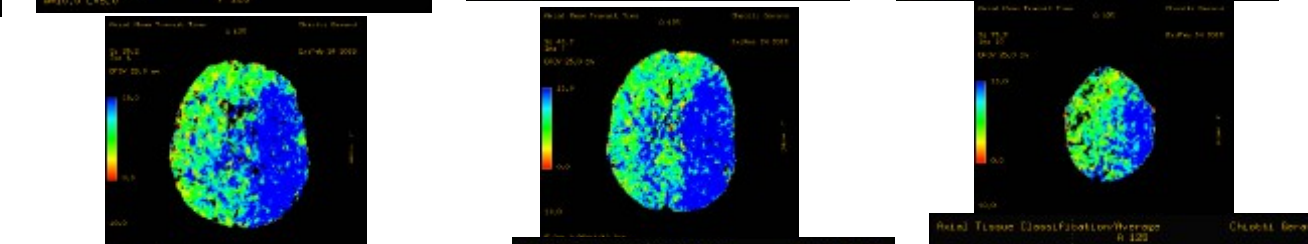

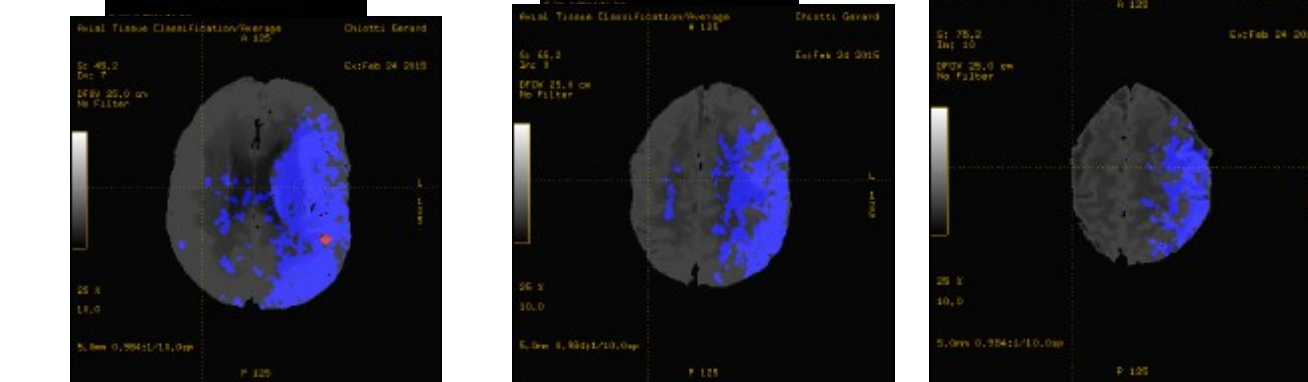

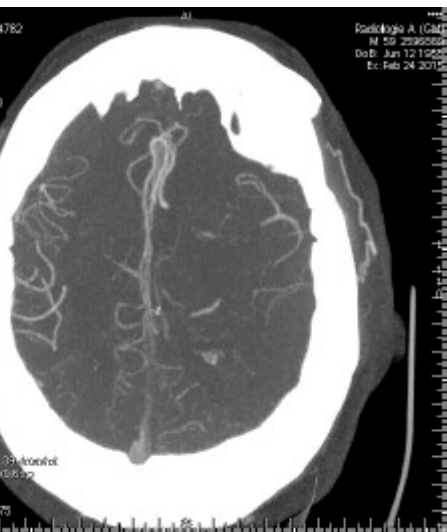

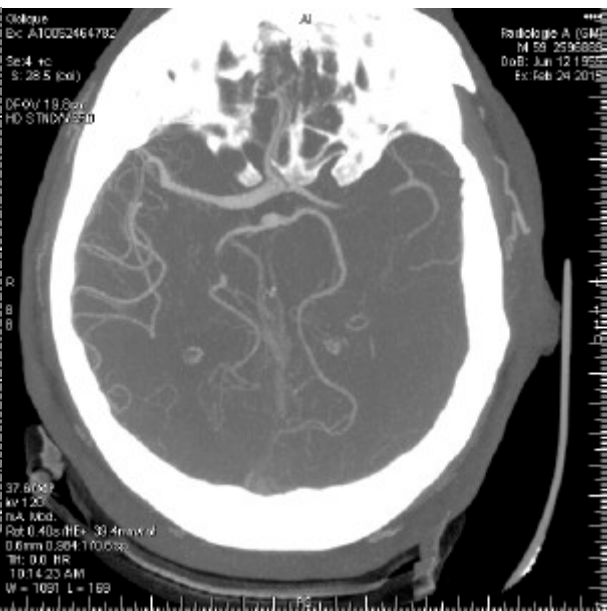

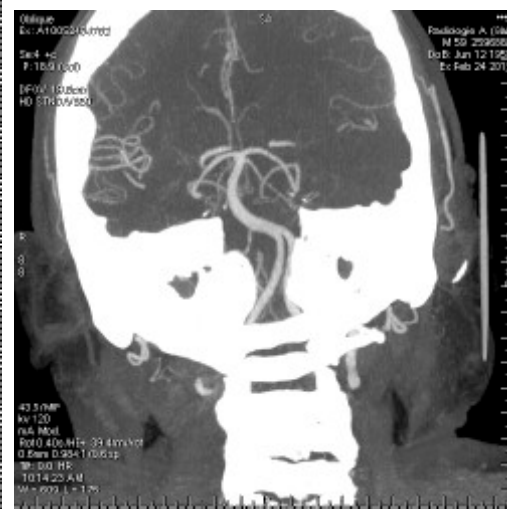

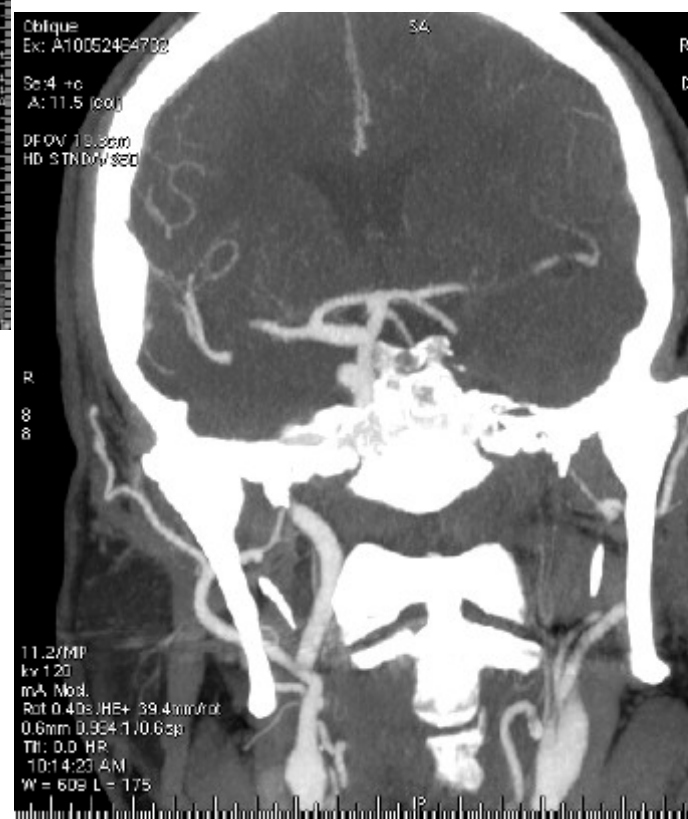

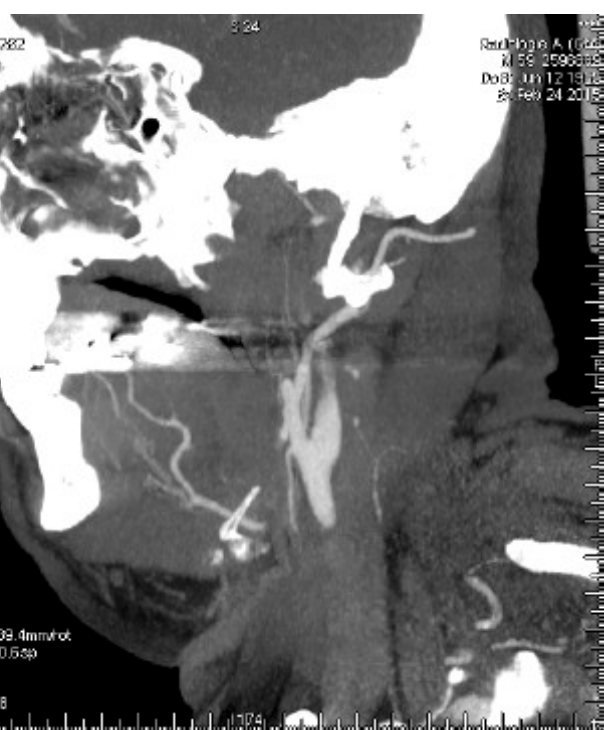

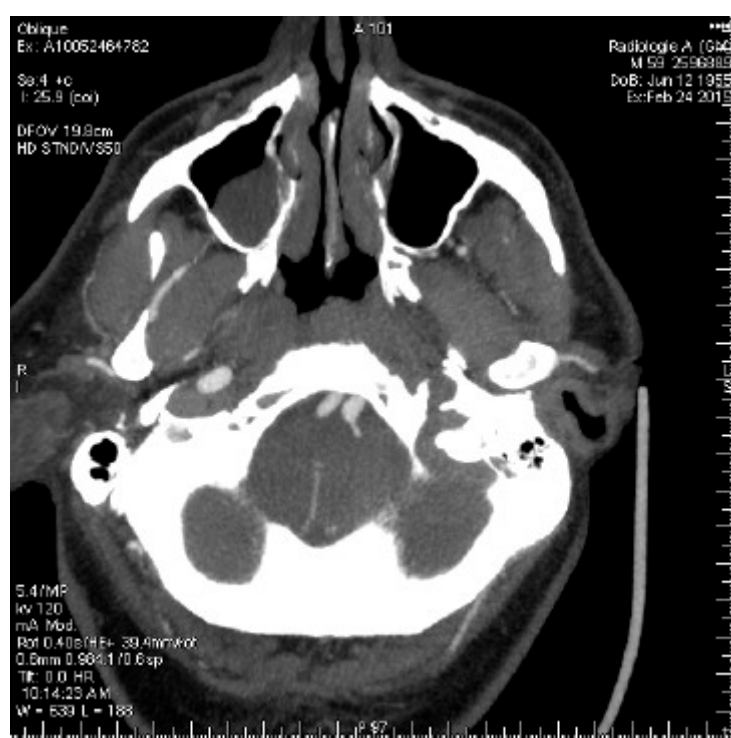

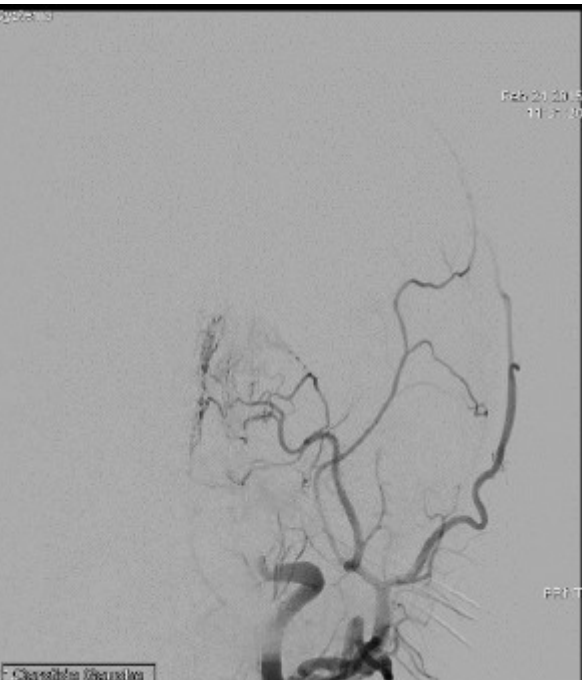

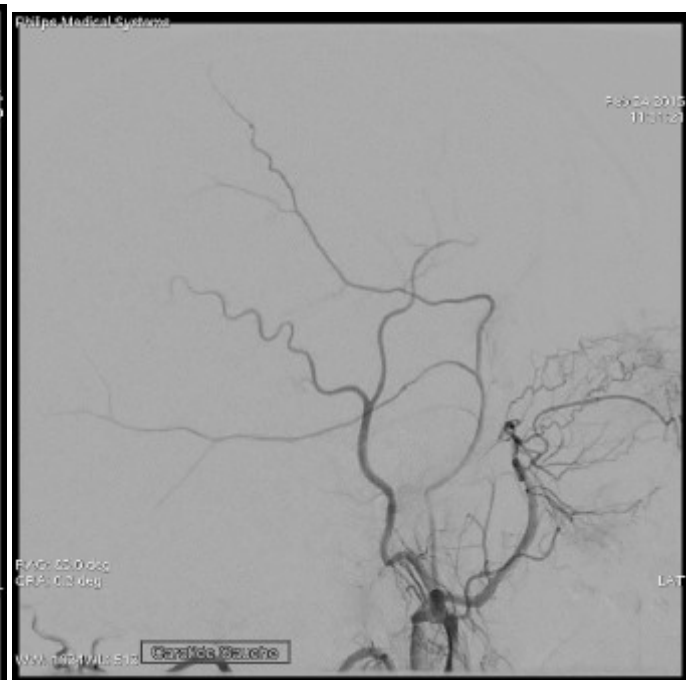

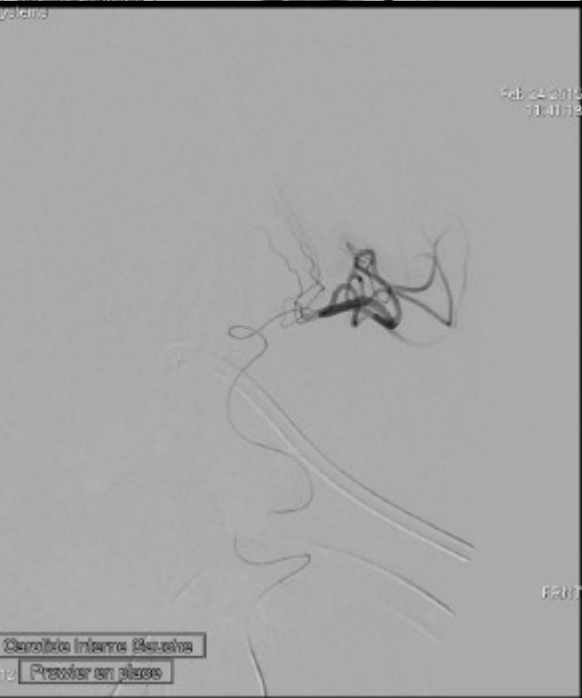

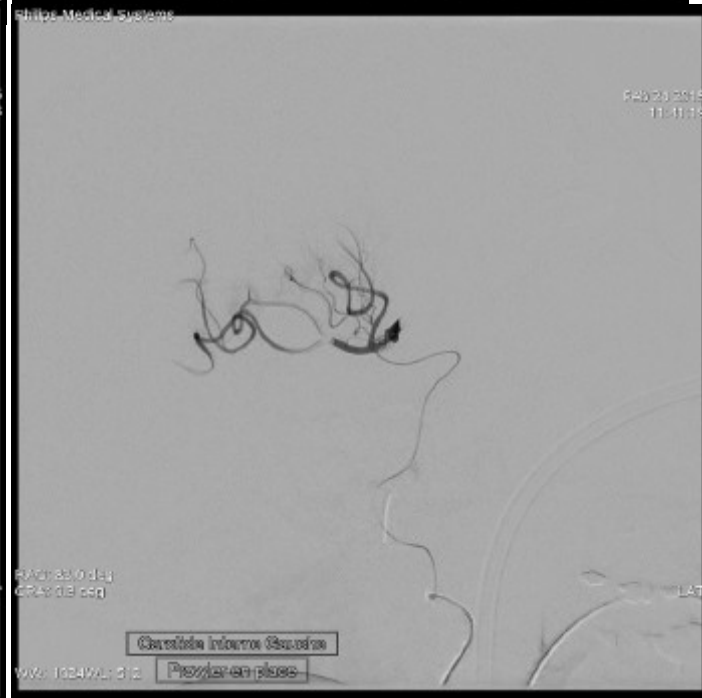

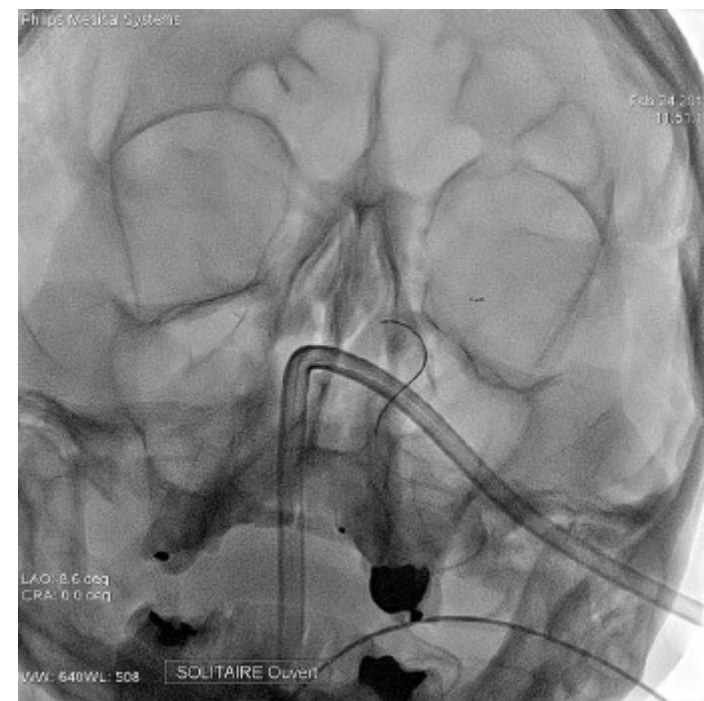

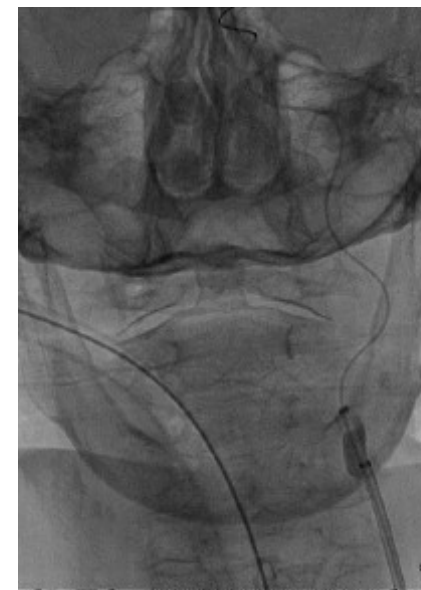

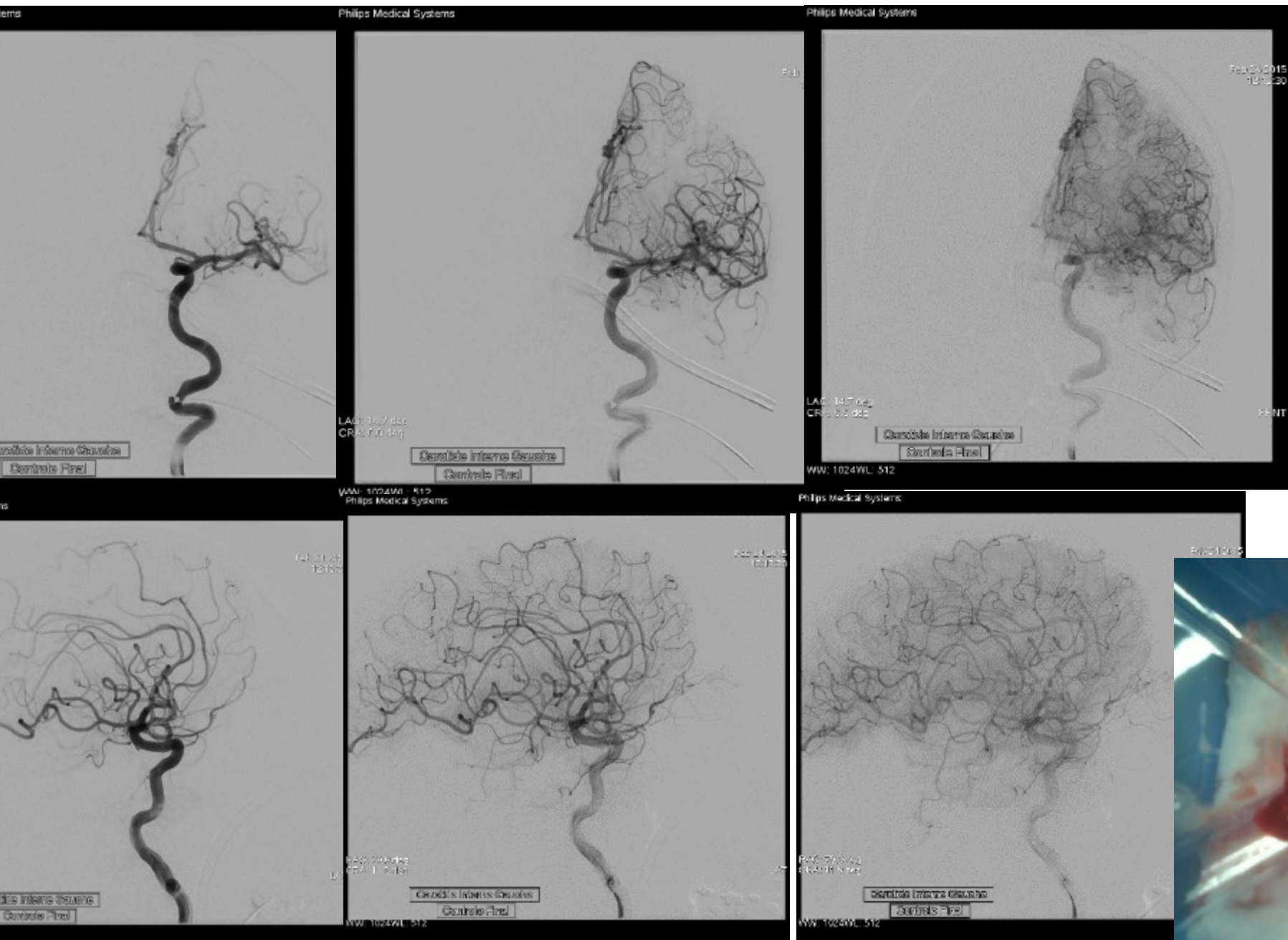

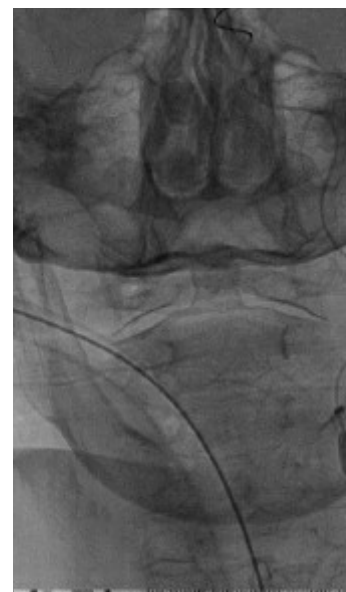

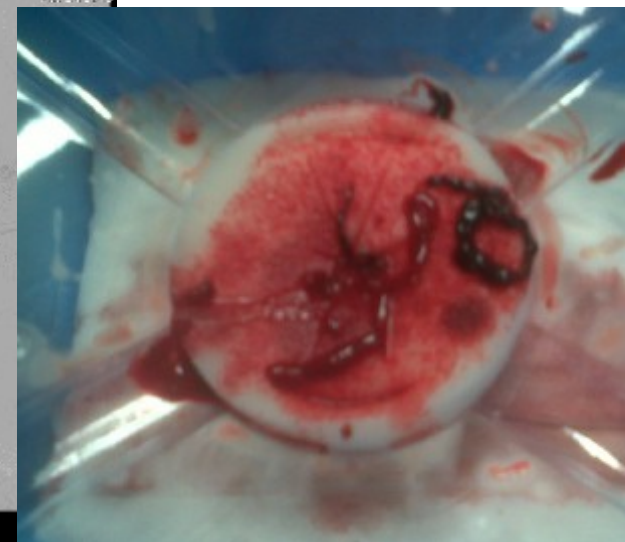

APRES THROMBECTOMIE

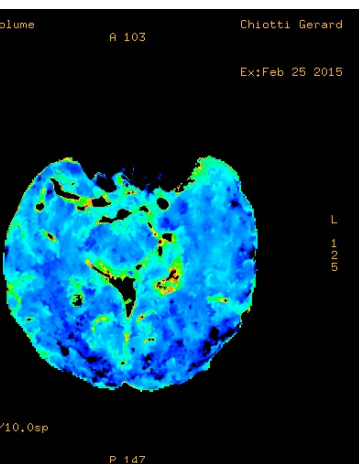

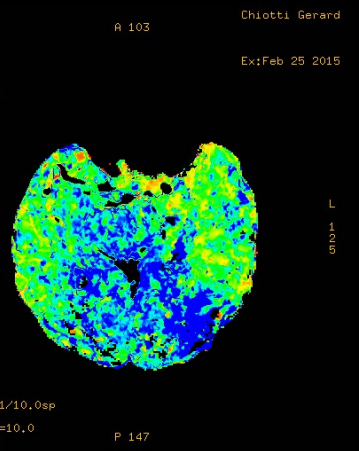

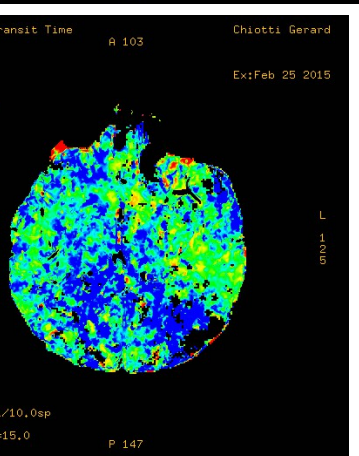

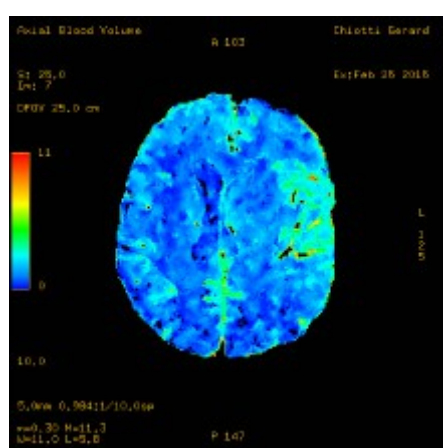

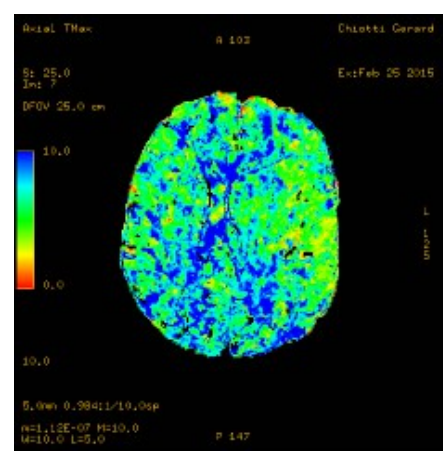

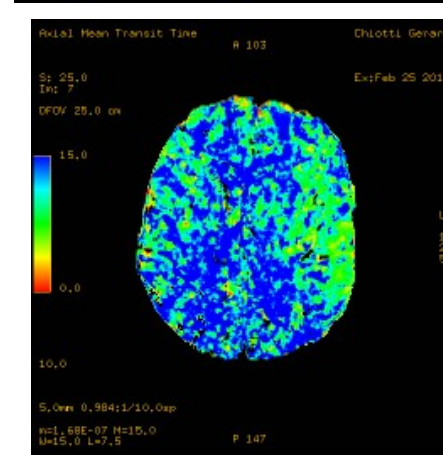

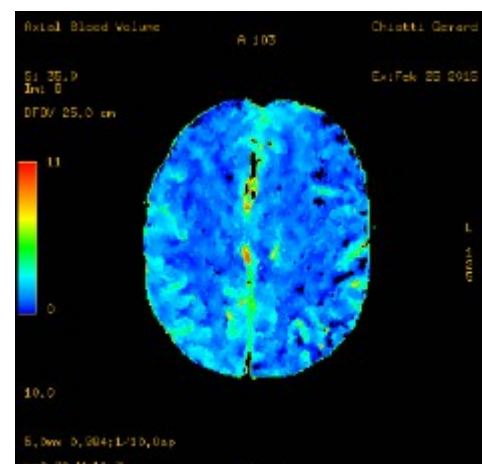

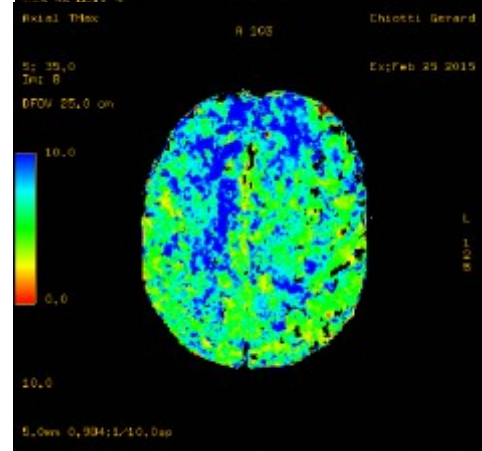

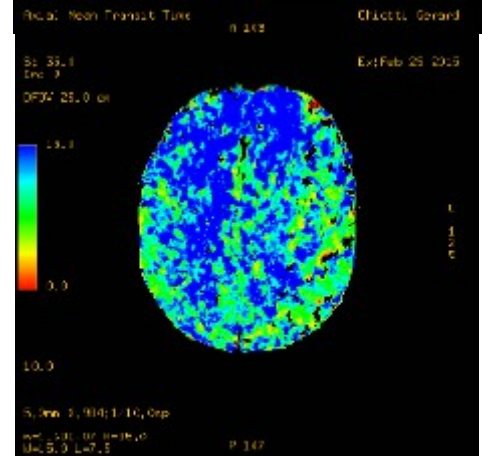

VSC

TMAX

TTM

Blood Volume A 103 A 103 A 103
I: 5.0 S: 5.0 Ex: Feb 25 2015
Im: 4 Im: 5
DFOV 25.0 cm DFOV 25.0 cm

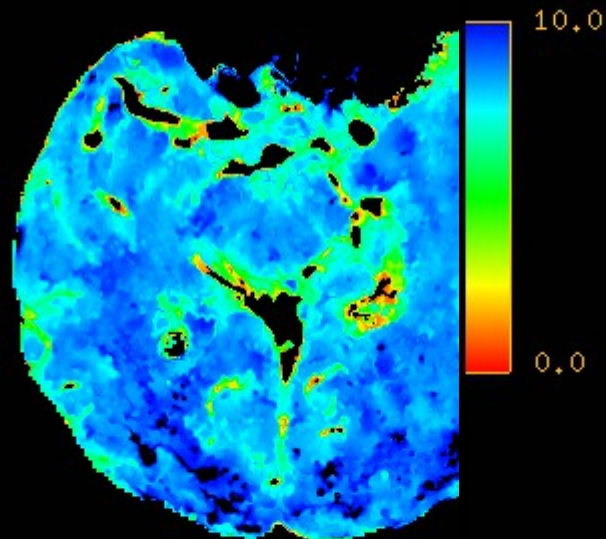

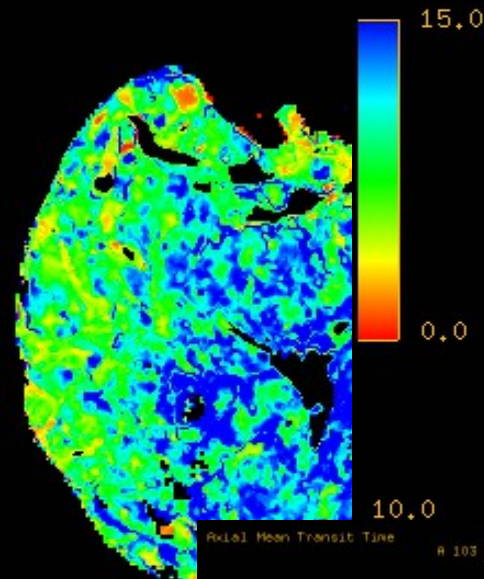

L
1
2
5

0.984:1/10.0sp



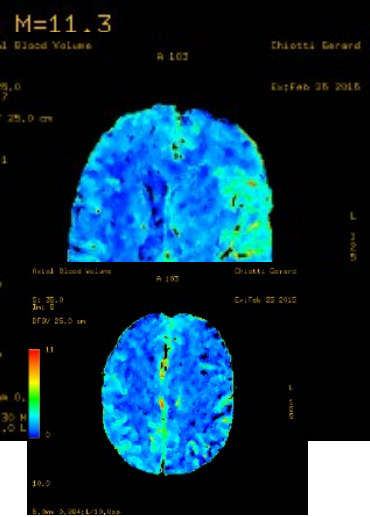

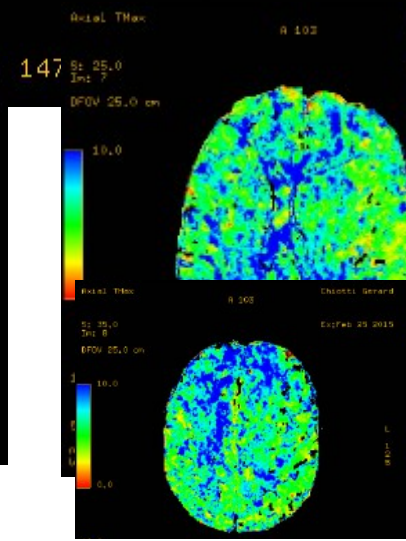

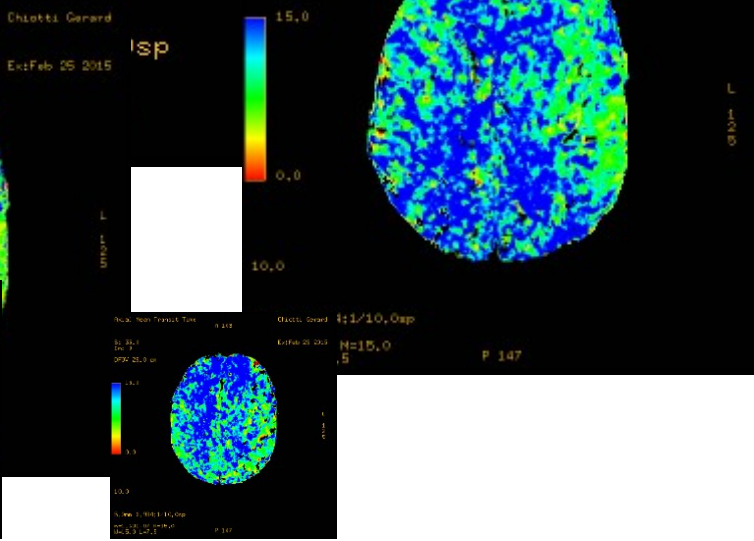

P 147



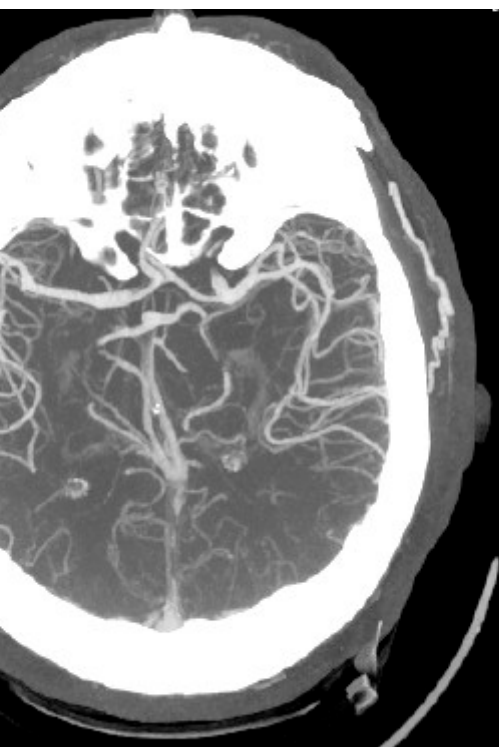

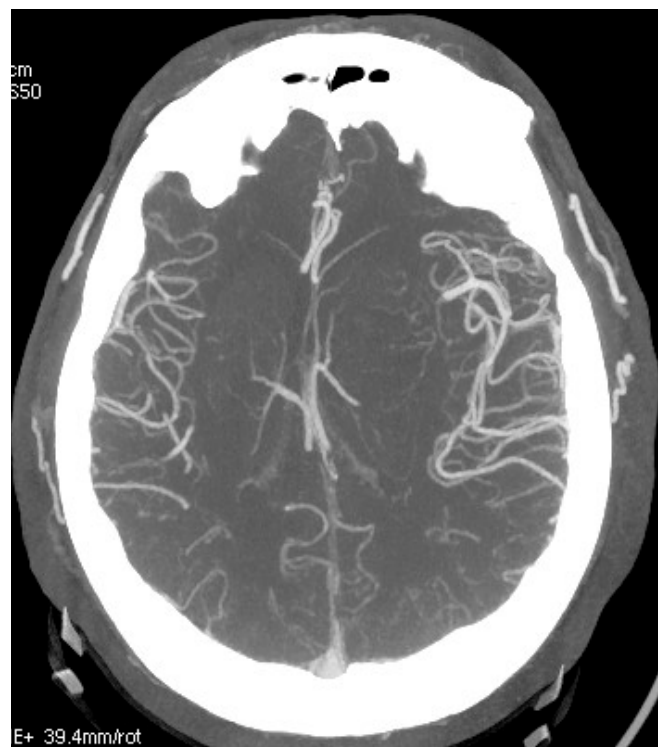

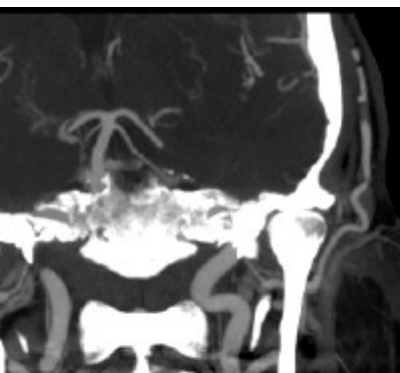

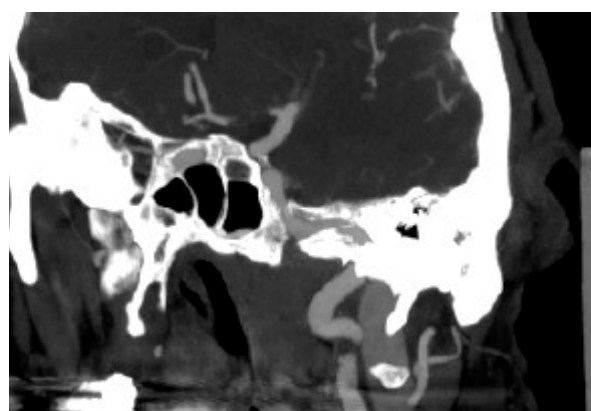

CONTRÔLE 24H

