

CHEVILLE et PIED

Olivier Fantino.

IMAGERIE MEDICALE DU PARC
LYON

Cas 1

Femme médecin 67 ans
fracture négligée du calcanéus droit
il y à 15 mois
douleurs invalidantes prédominant
sous le talon



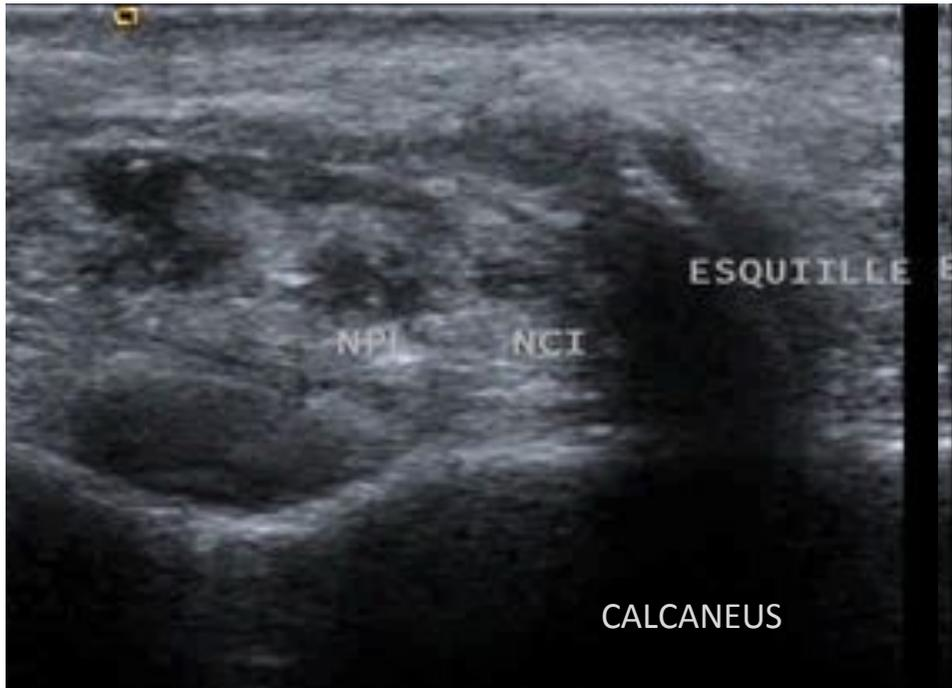

Echographie
Coupe axiale bord médial arrière pied



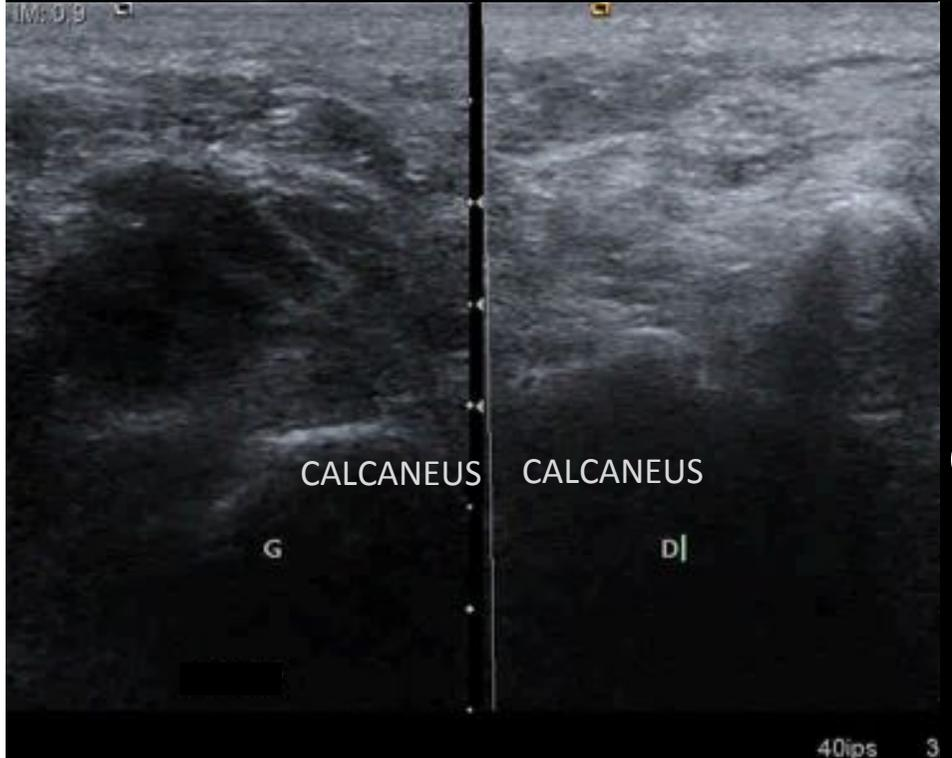

Echographie
Coupe frontales plantaire comparatives



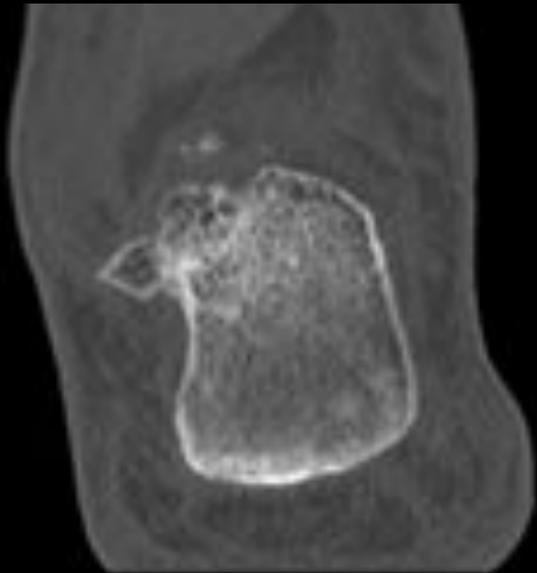

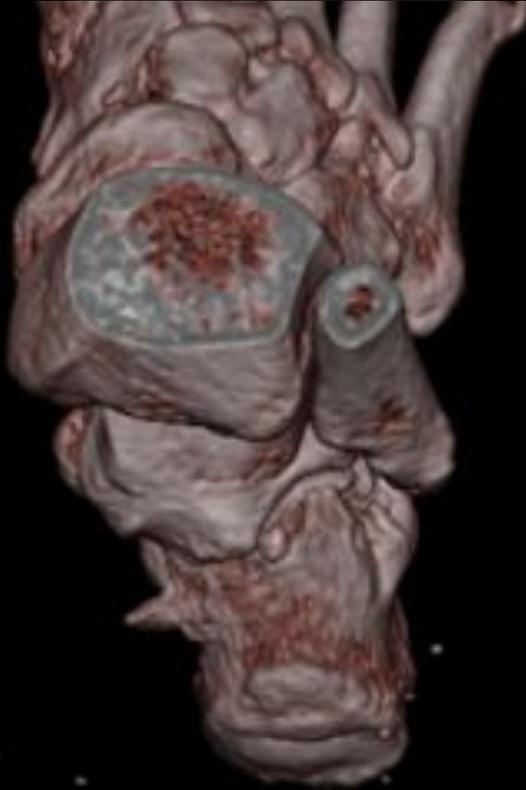

TDM
Reconstruction frontale et 3D



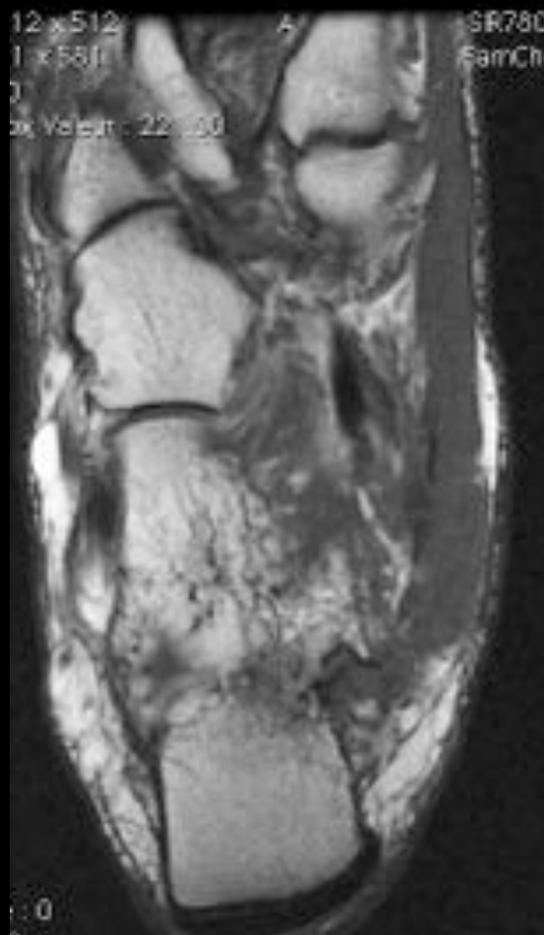

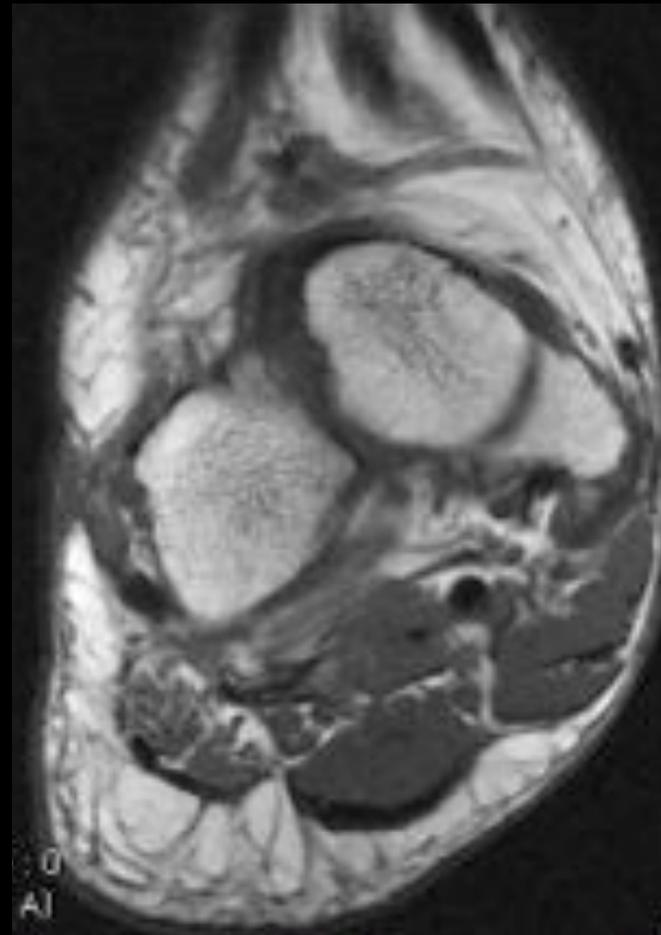

IRM coupes axiale et frontale T1

Quelle est l'étiologie des douleurs?

CAS 2

Tennisman vétérân champion de France 55 ans

Douleurs plantaires aigues

Pied gauche

apparues pendant un match

Impotence partielle



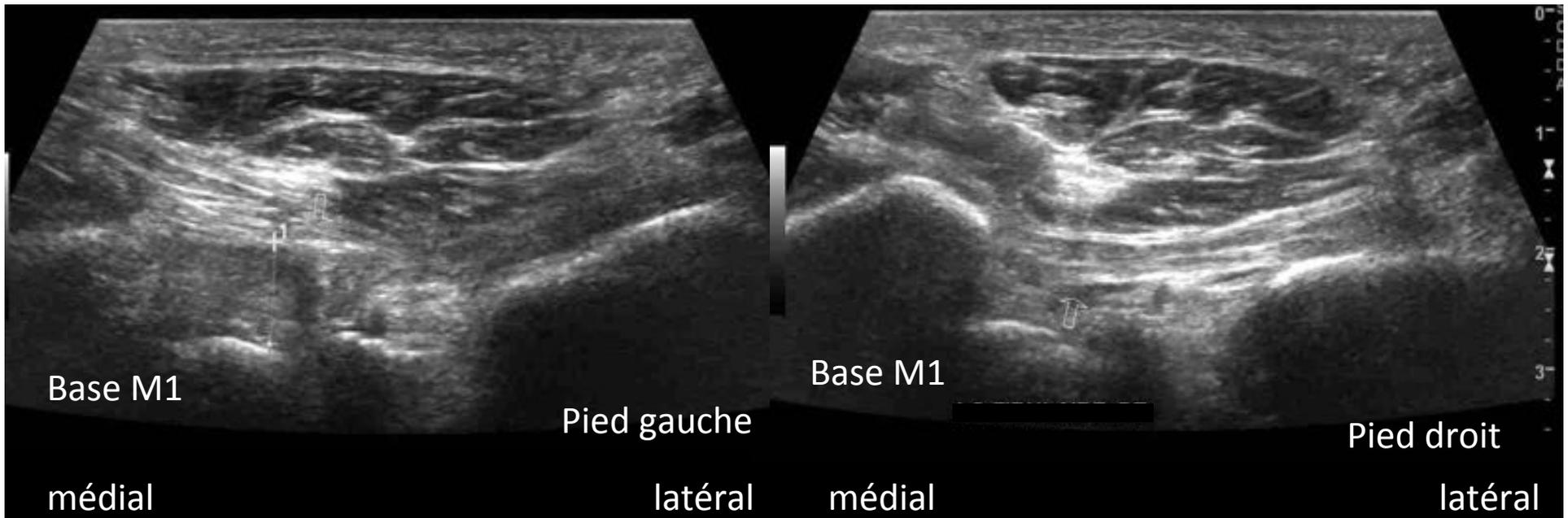

Echographie
Coupes frontales plantaires comparatives



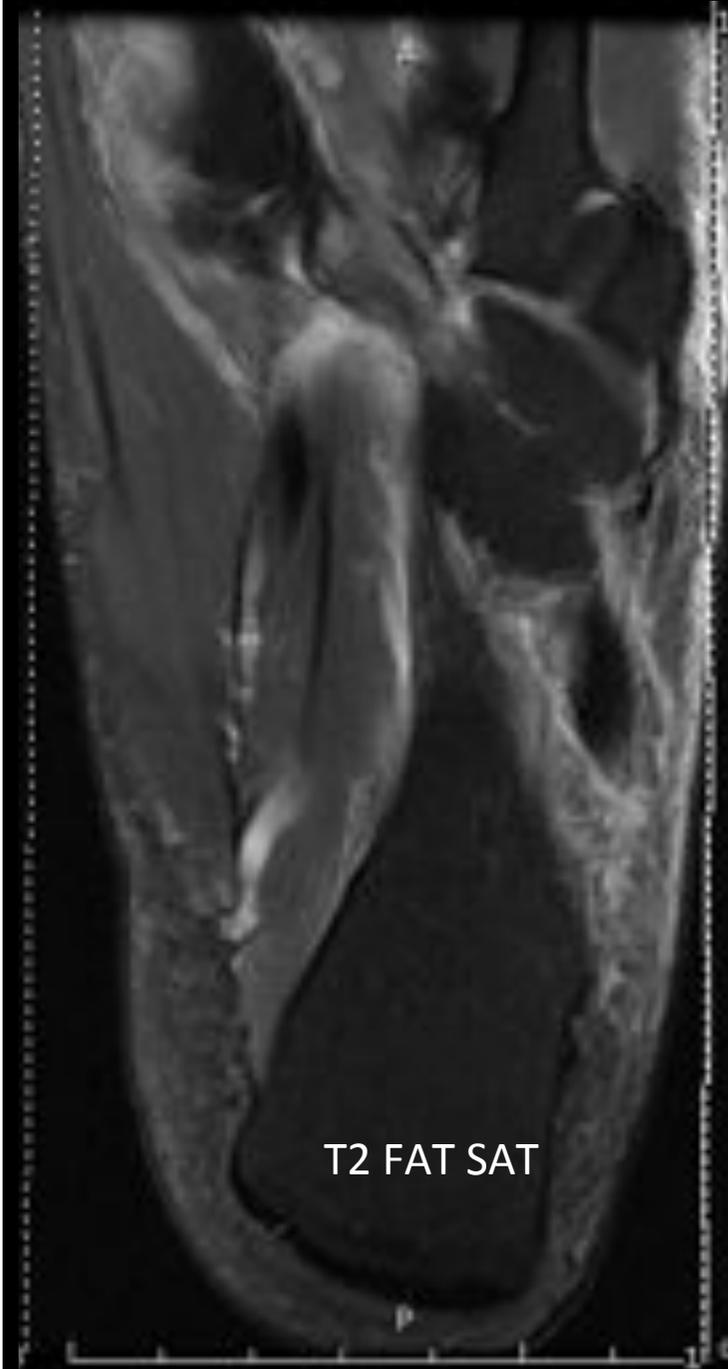

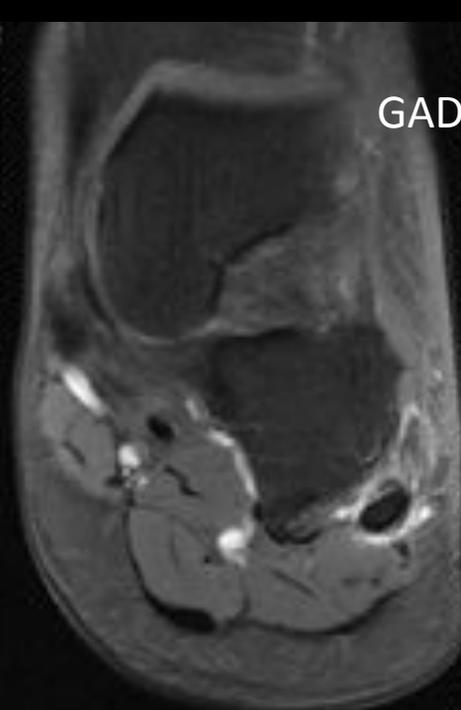

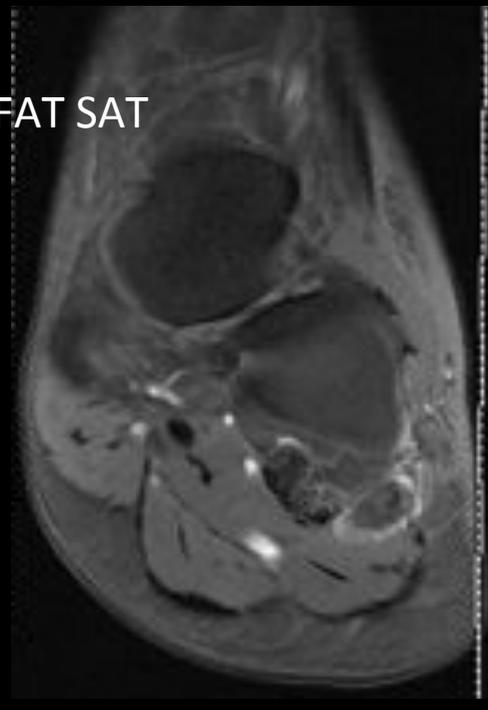

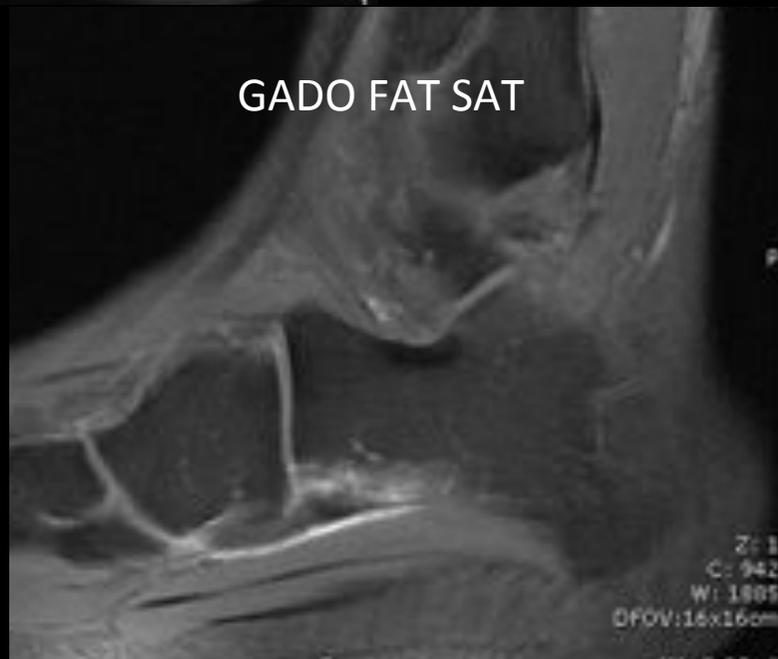

Quel est votre diagnostic?

CAS 3

Femme 55 ans
douleurs de l'avant pied depuis
plusieurs mois



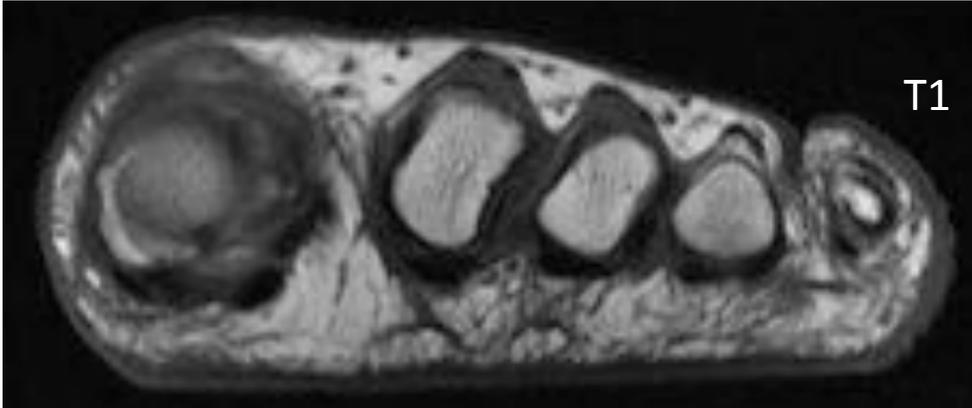

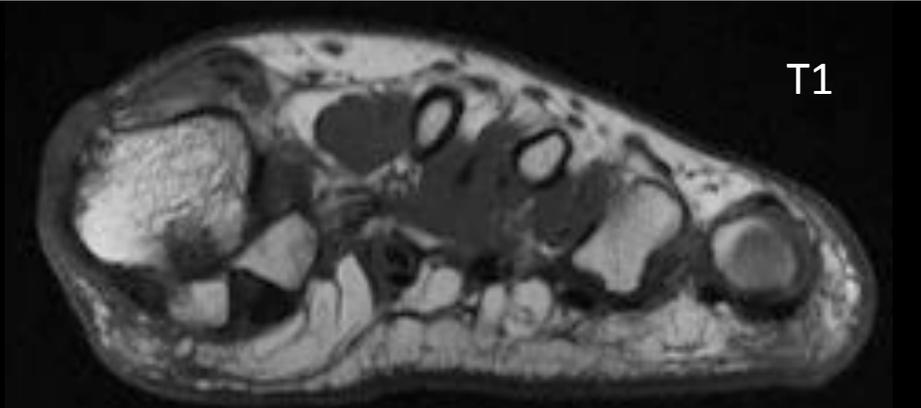

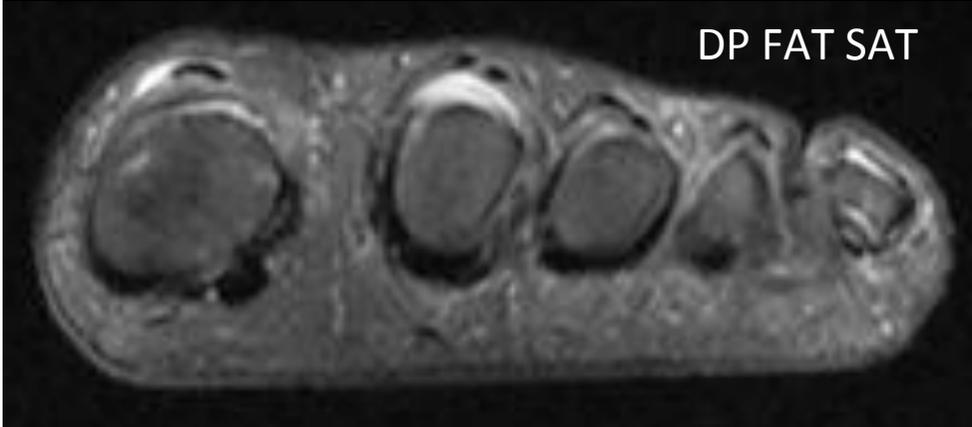

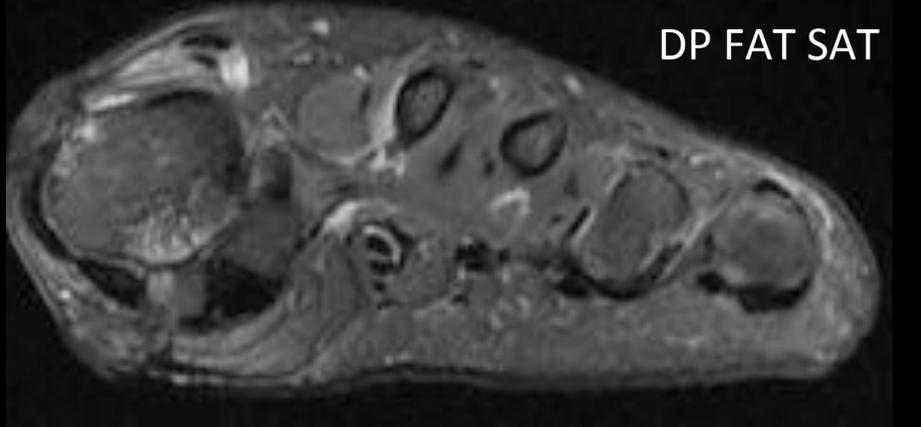

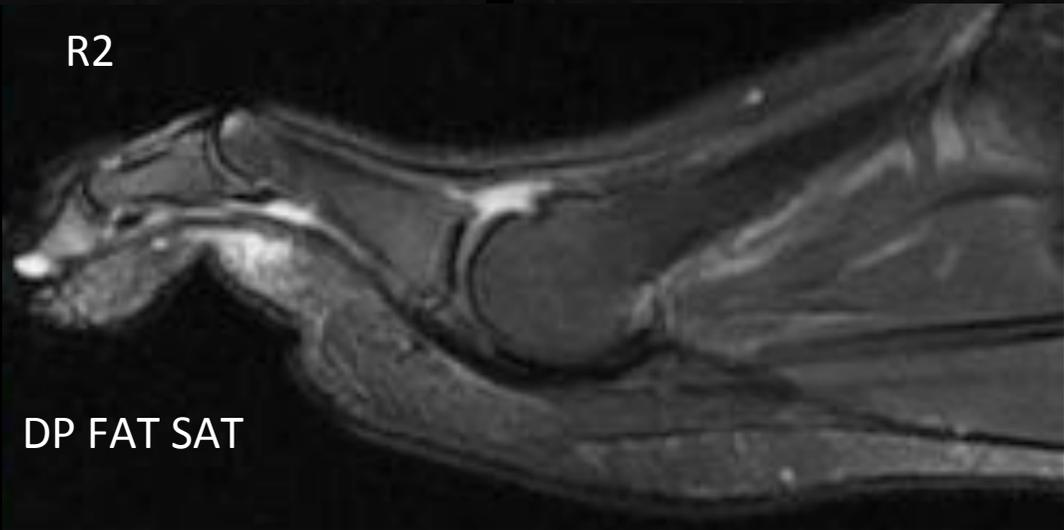

Quel(s) diagnostic(s) évoquez vous
comment le(s) confirmer?