

# Bassin et Hanches

Philippe Tanji

# Cas n° 2

- Fabrice A....., 29 ans
- Sport : Basket et course à pied

- Déc 2010 Episodes de blocage de la hanche droite lors de la pratique de la course associés à des douleurs progressives, atypiques survenant après l'activité sportive
- Juin 2011 Consultation Médecine du sport

- Examen clinique:
  - Rachis lombaire indolore
  - Pas d'ILMI,
  - Mobilité normale de la hanche droite
  - Douleurs de la hanche Droite en FLADRI( Flexion Adduction Rotation Interne) +++

# Radiographies Juillet 2011



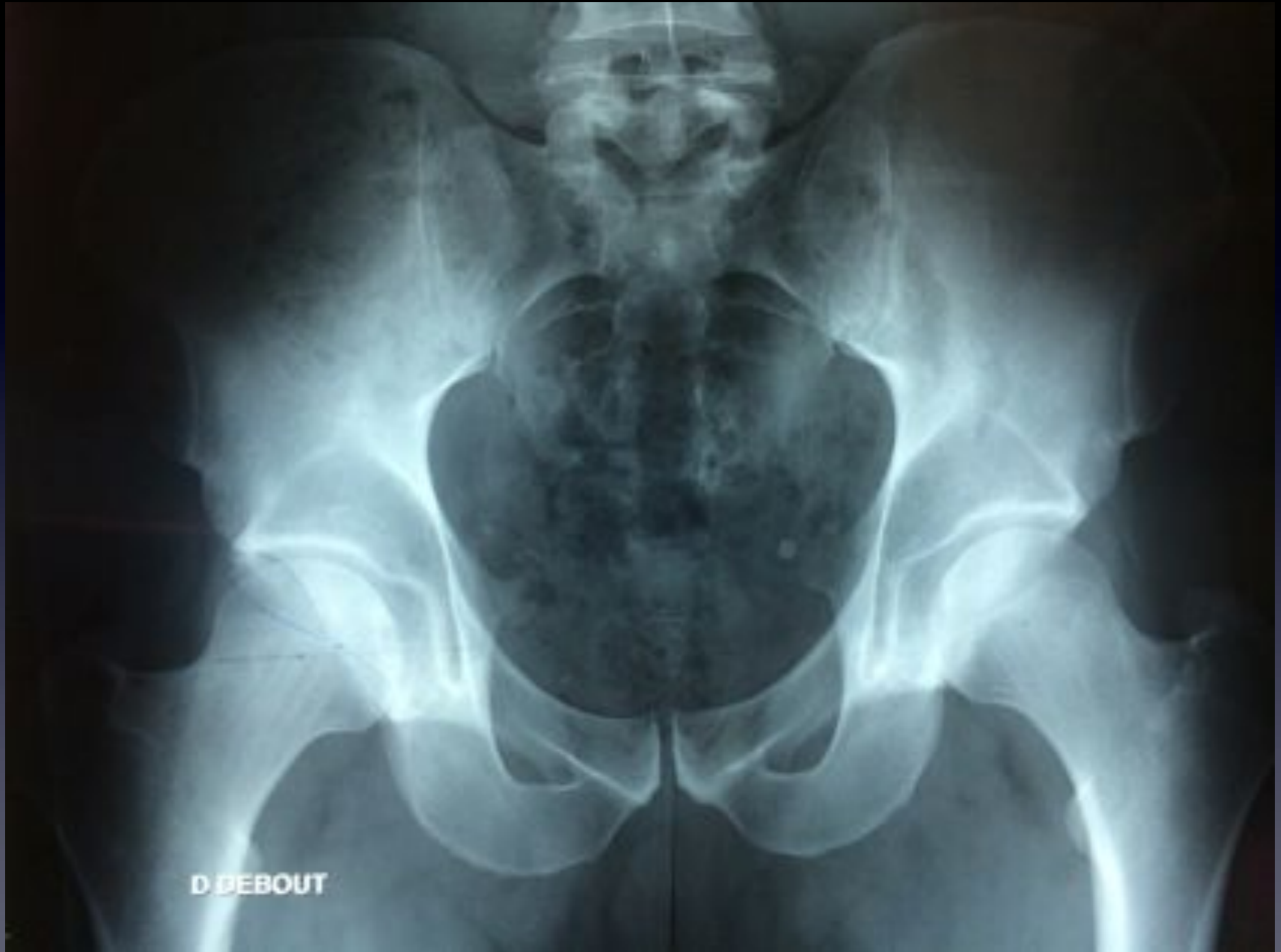

D DEBOUT

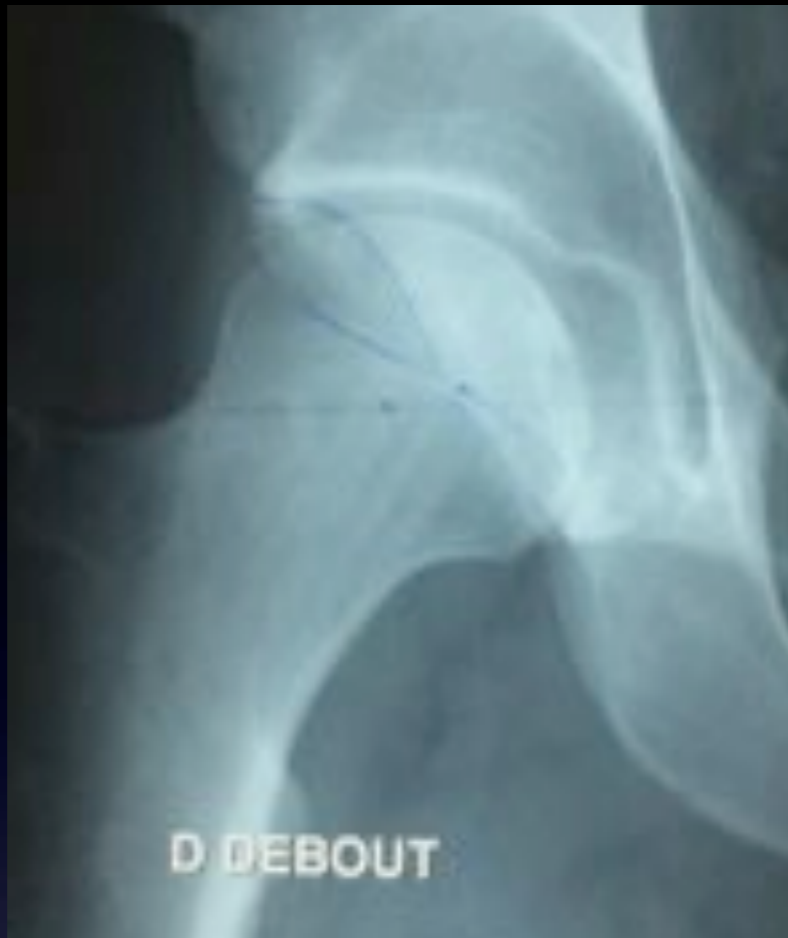

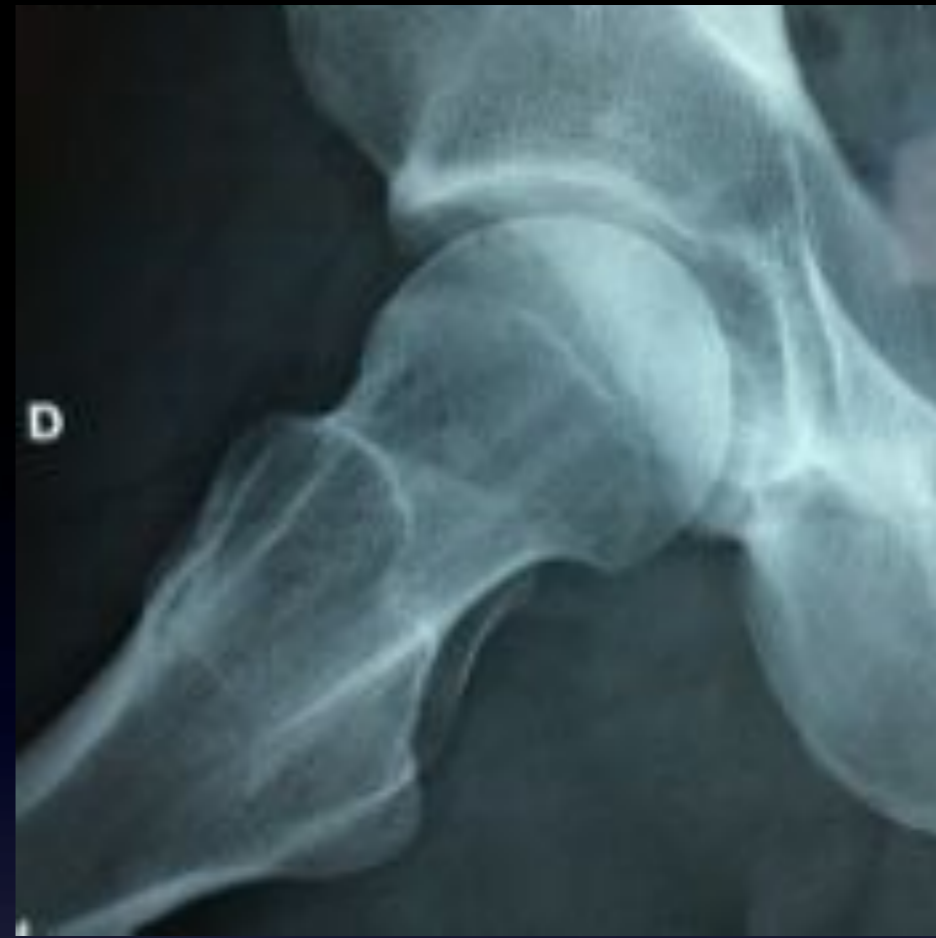

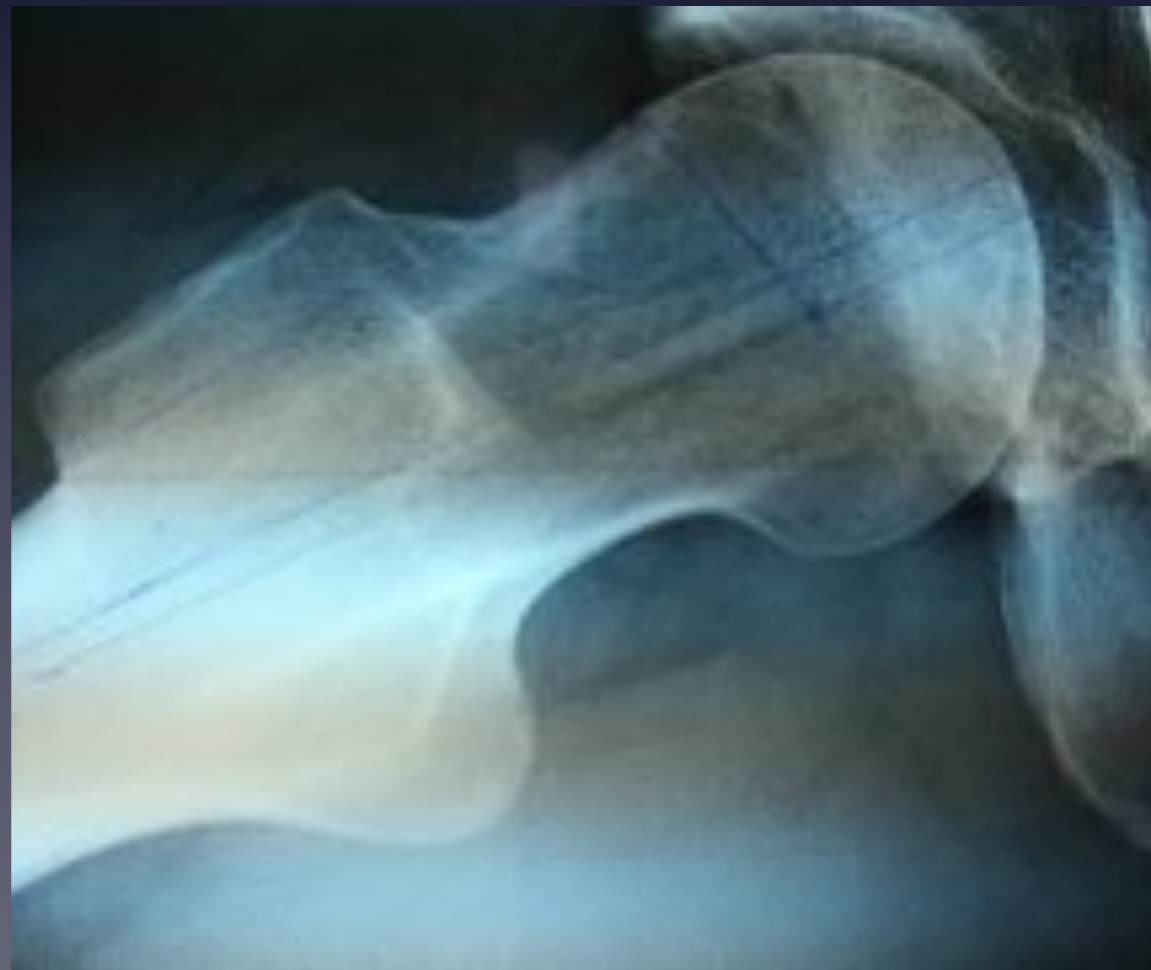

- Traitement :
  - Prise en charge par kinésithérapie
  - Consultation Ostéopathique en Septembre 2011
- Persistances des douleurs

# IRM Octobre 2011

# Coronal T2 Fat Sat

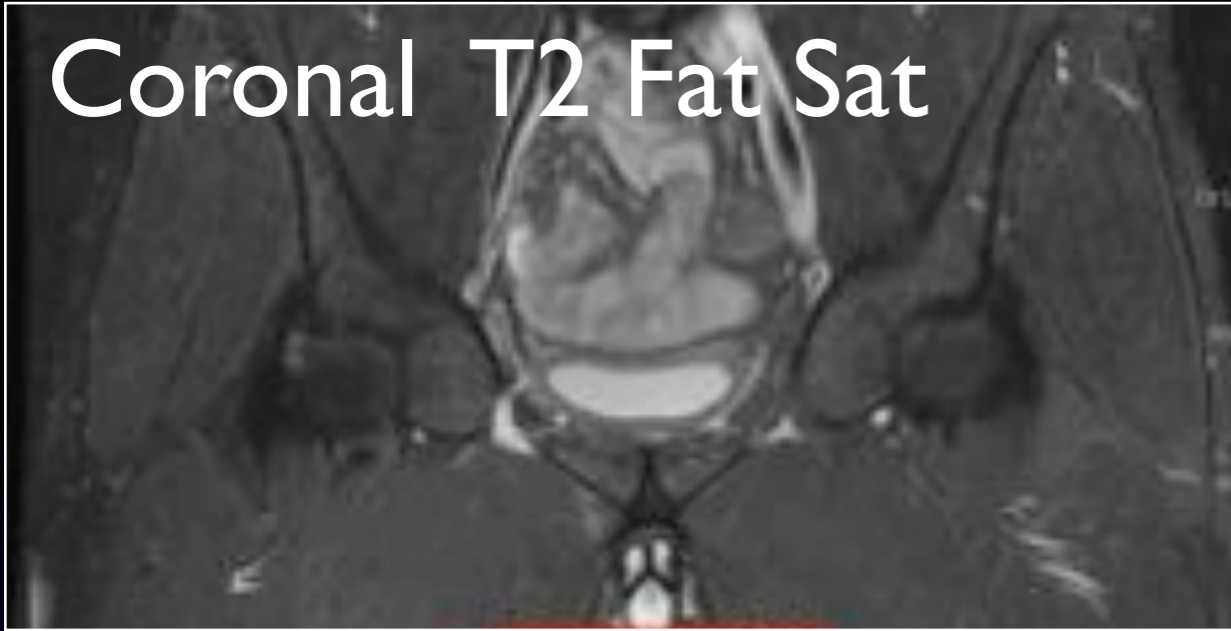

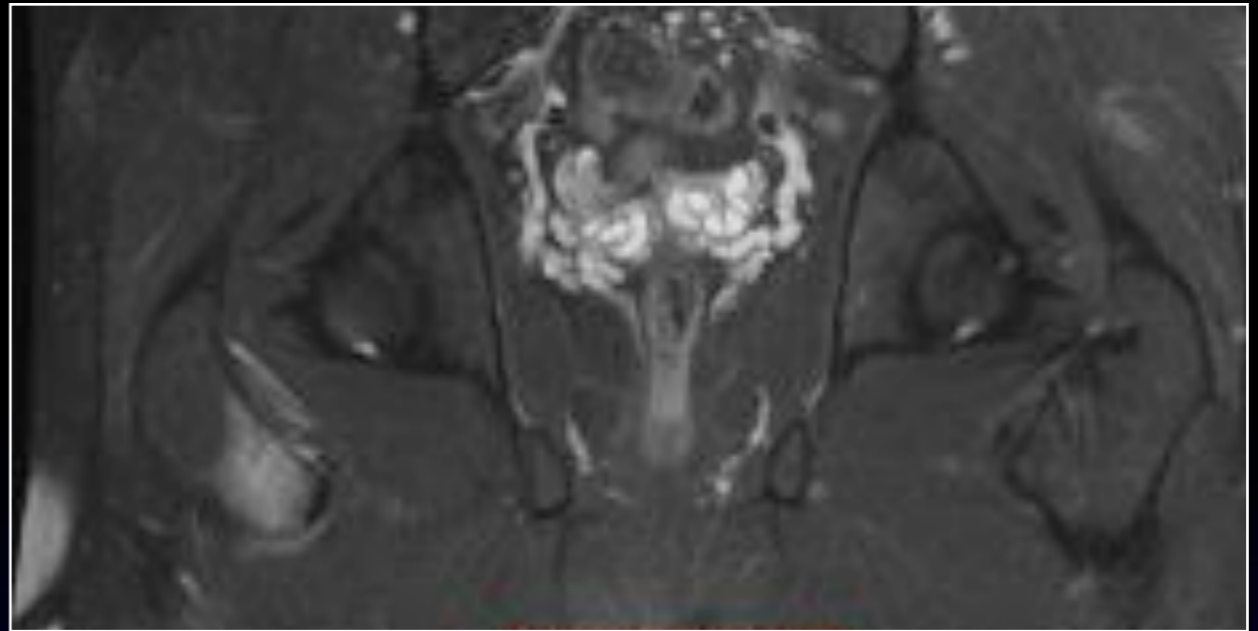

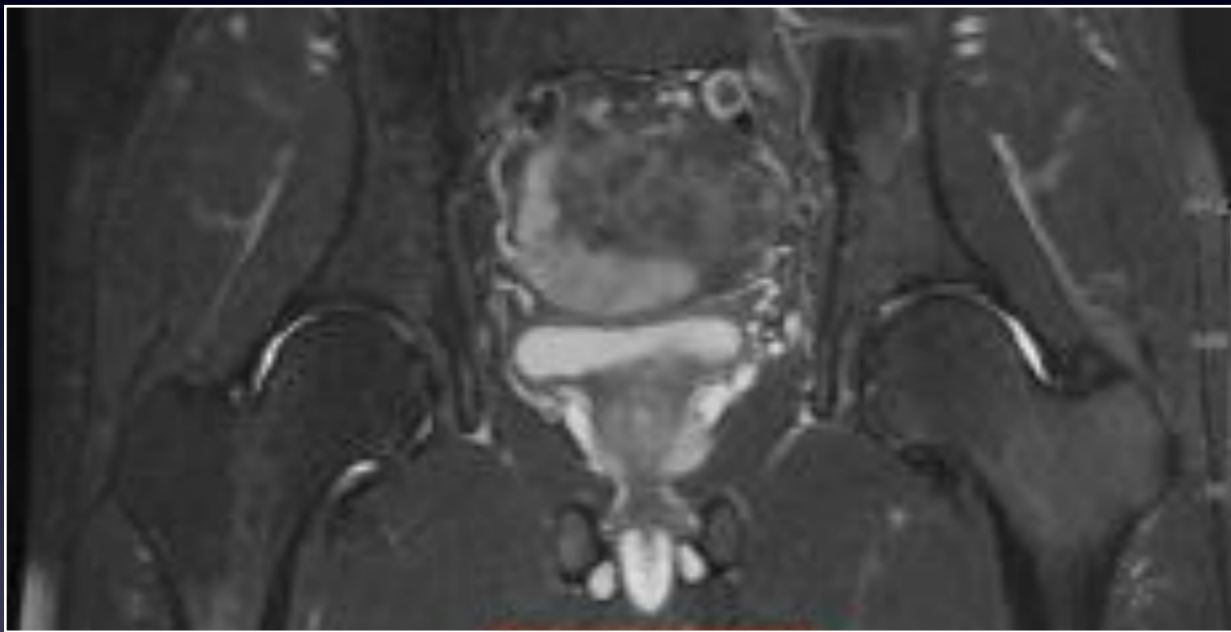

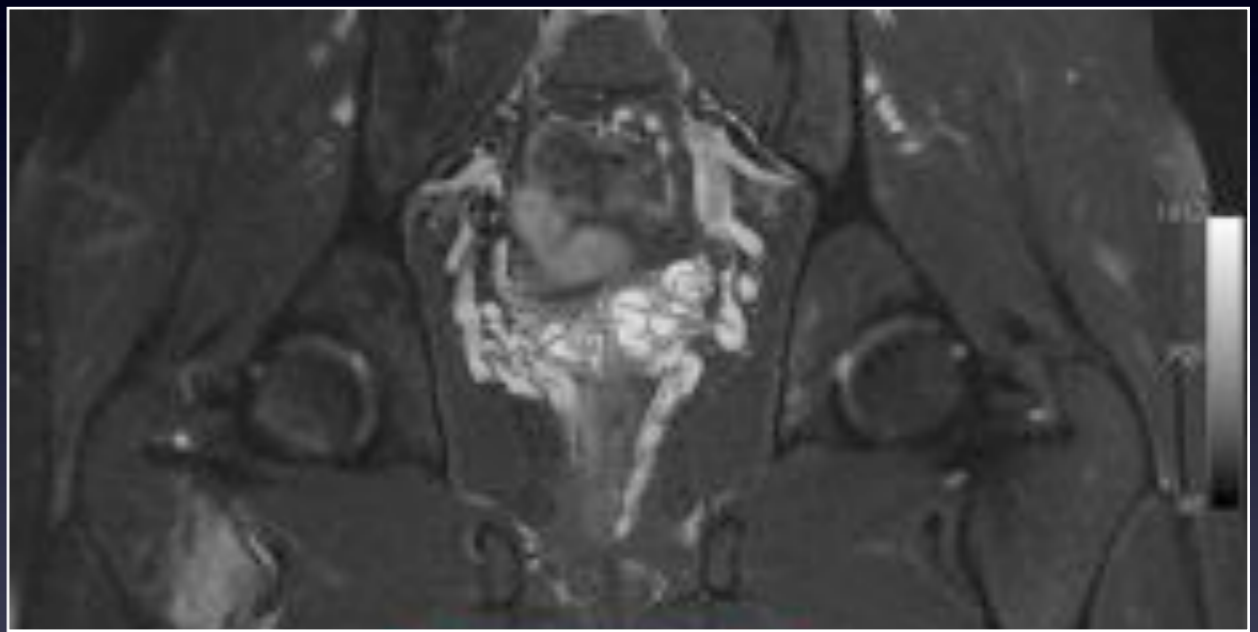

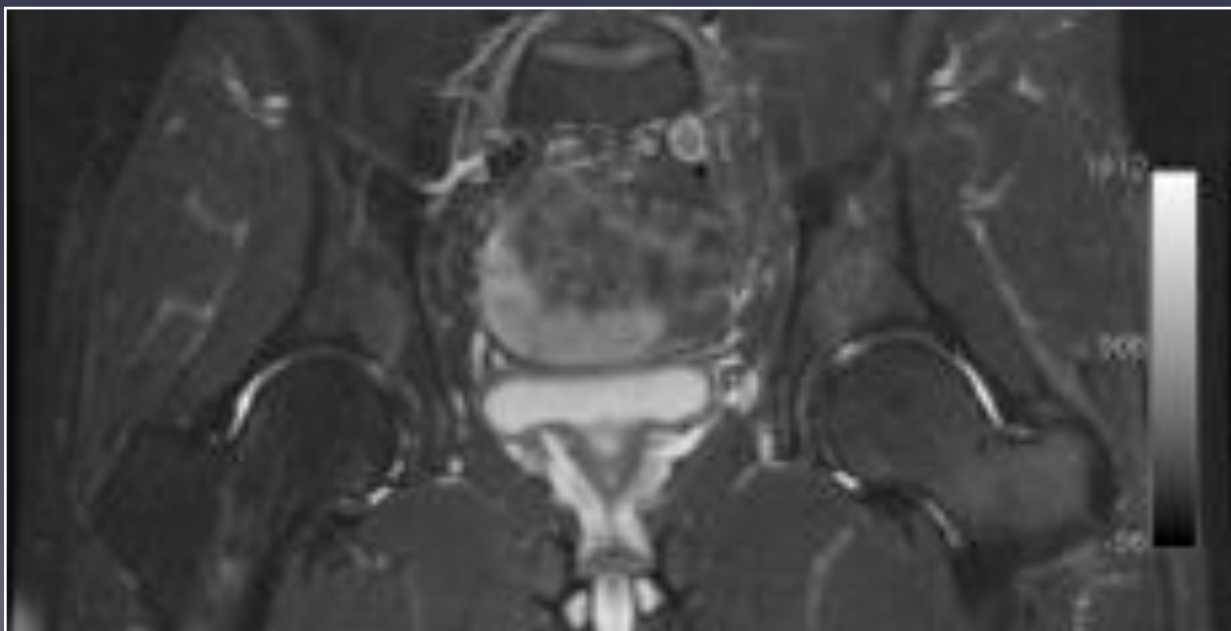

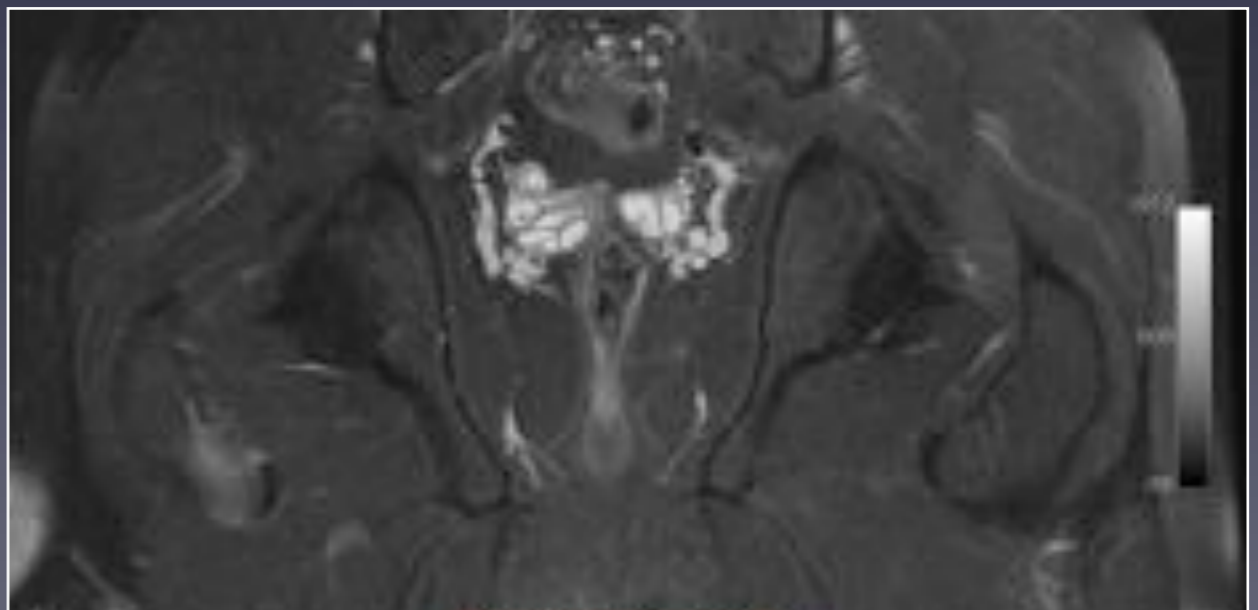

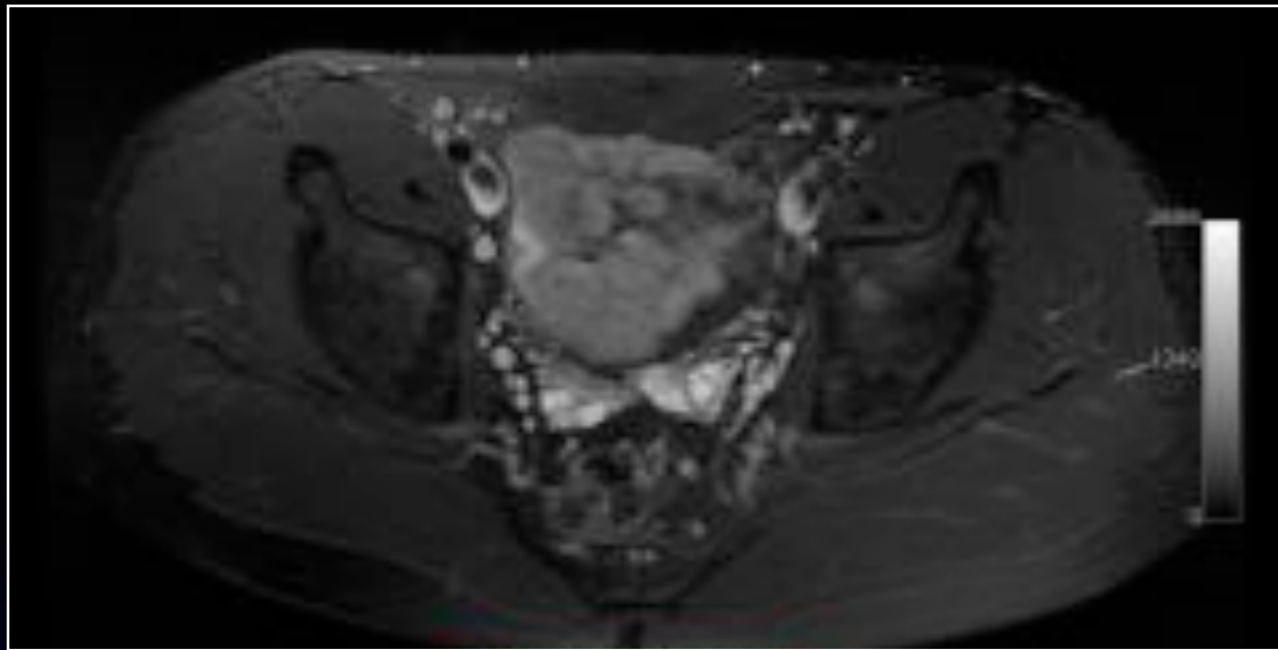

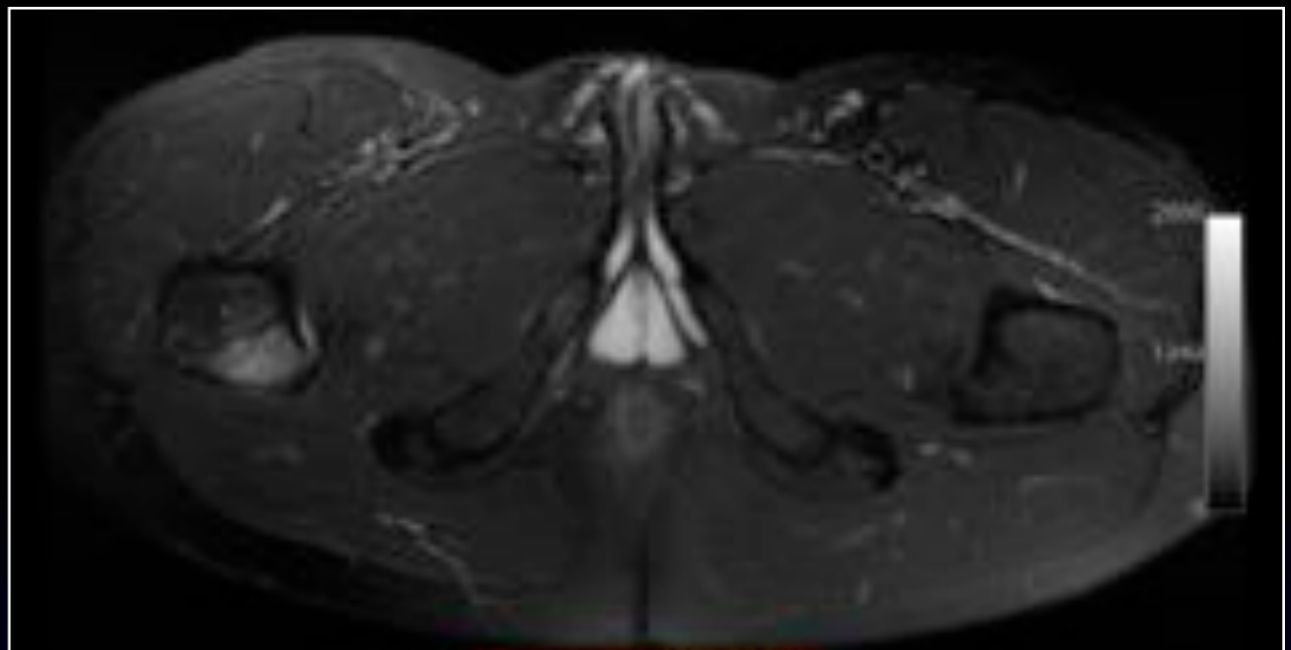

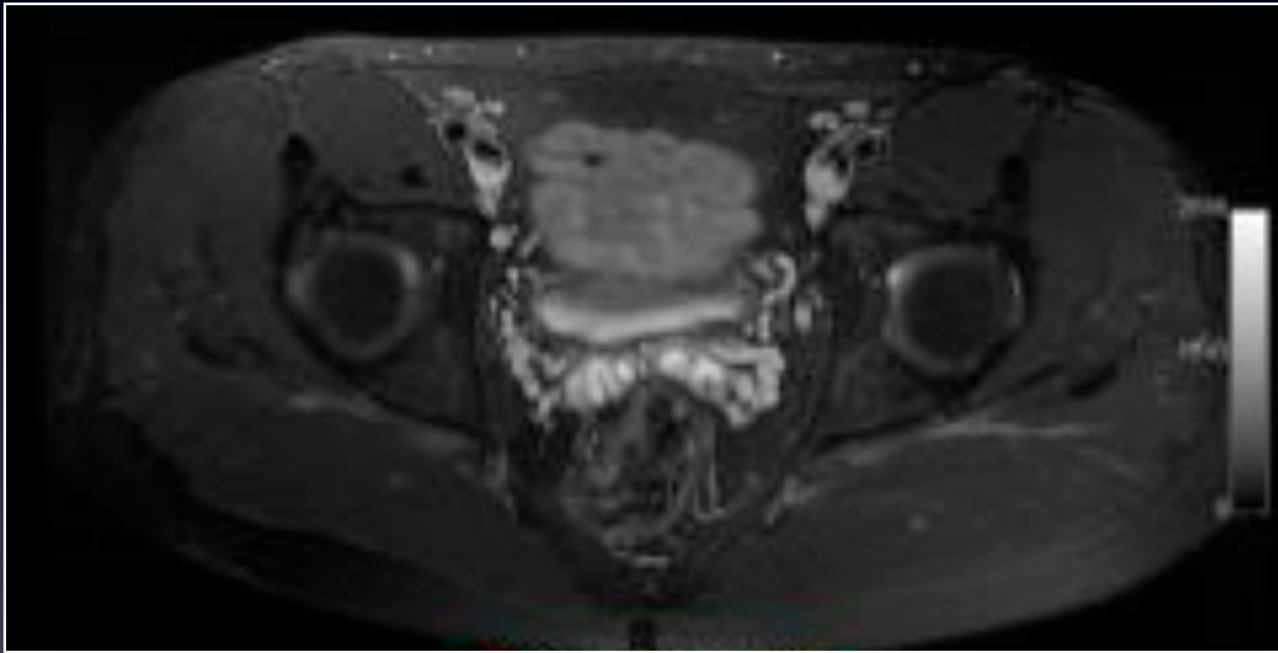

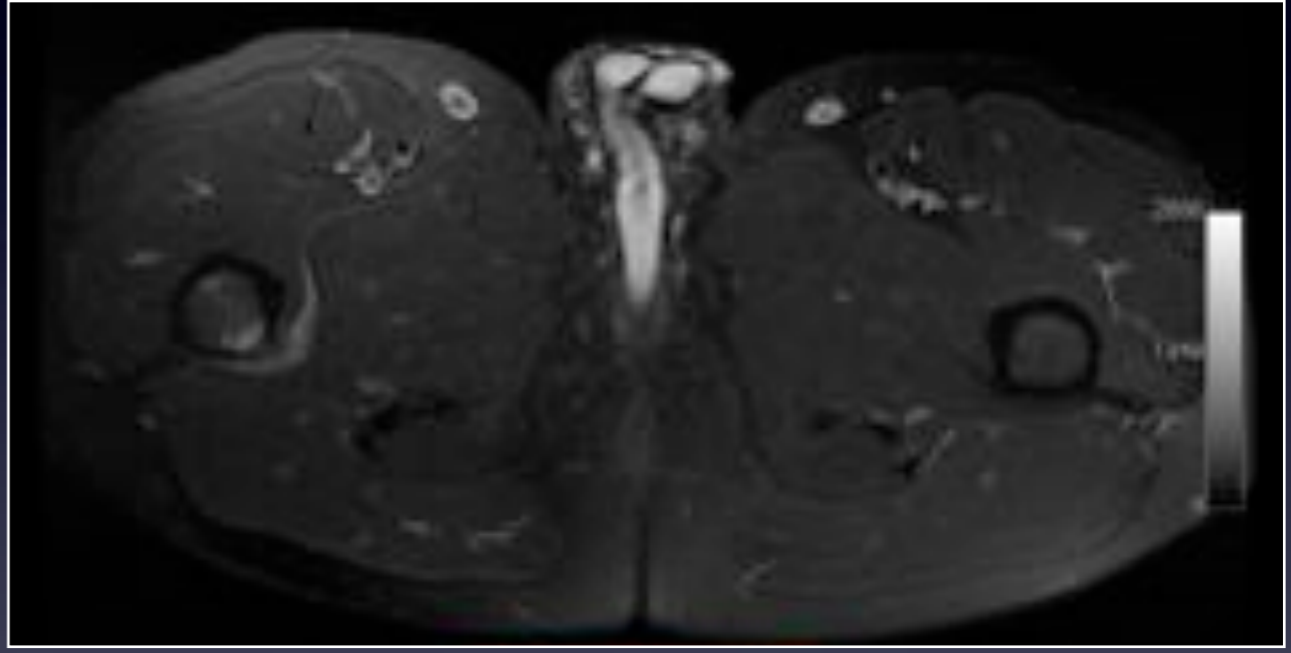

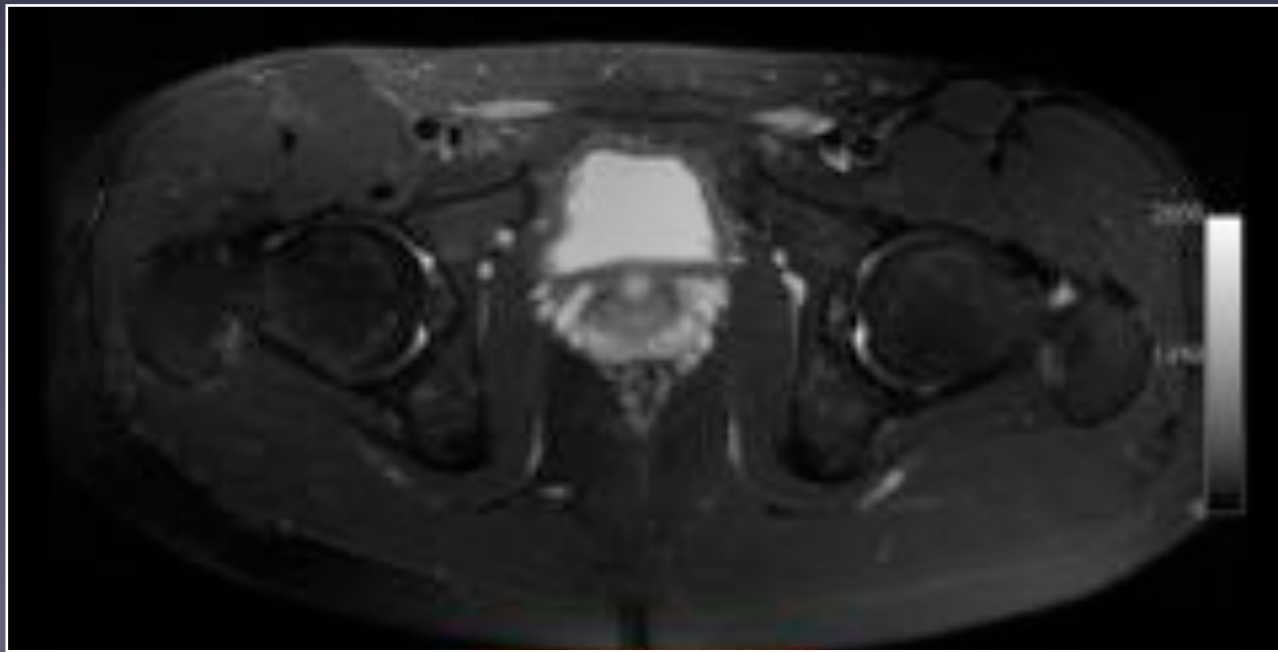

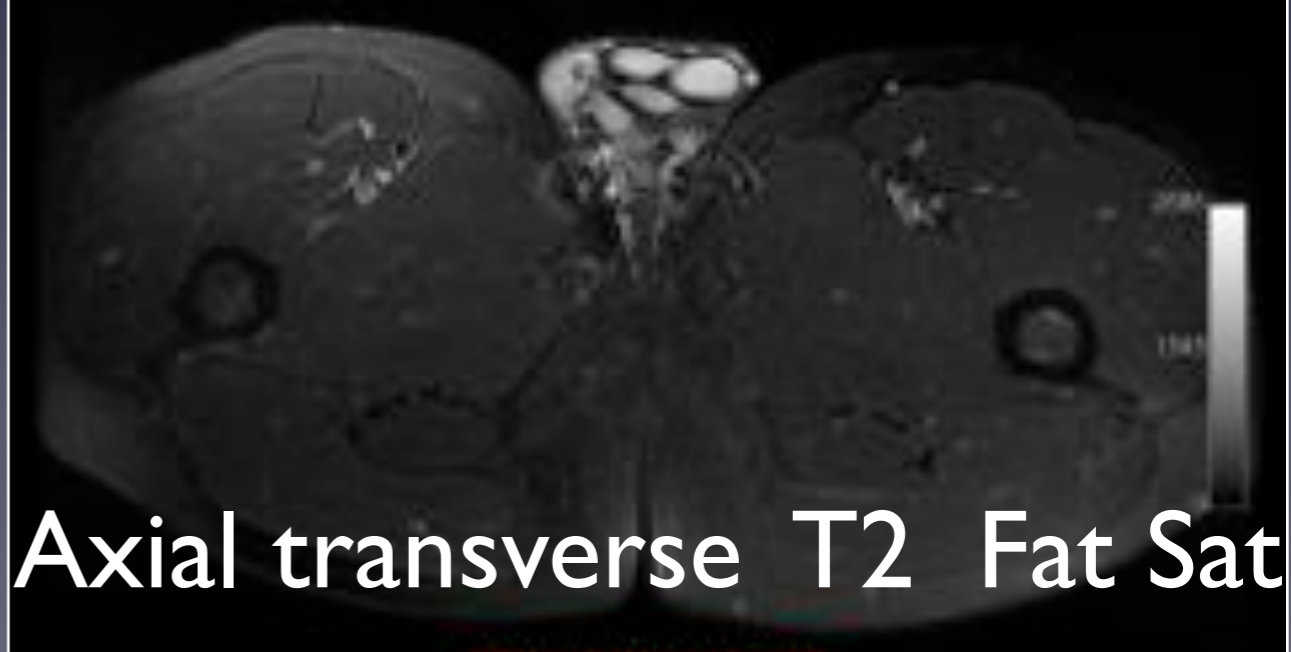

Axial transverse T2 Fat Sat



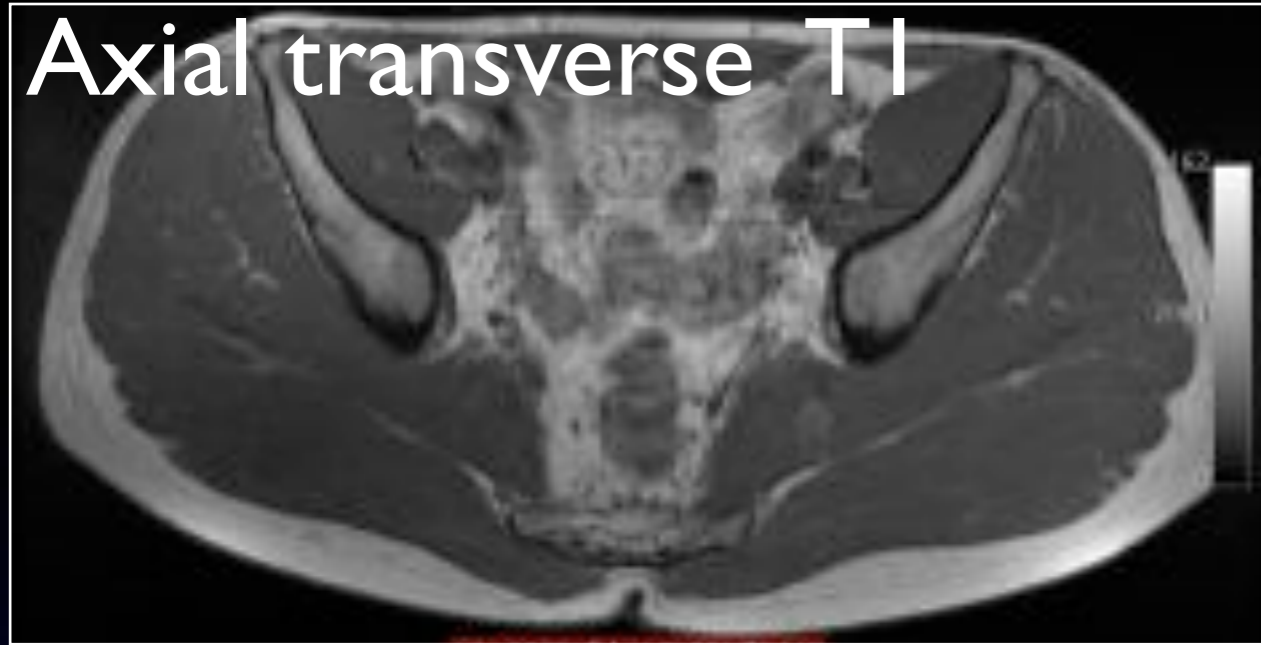

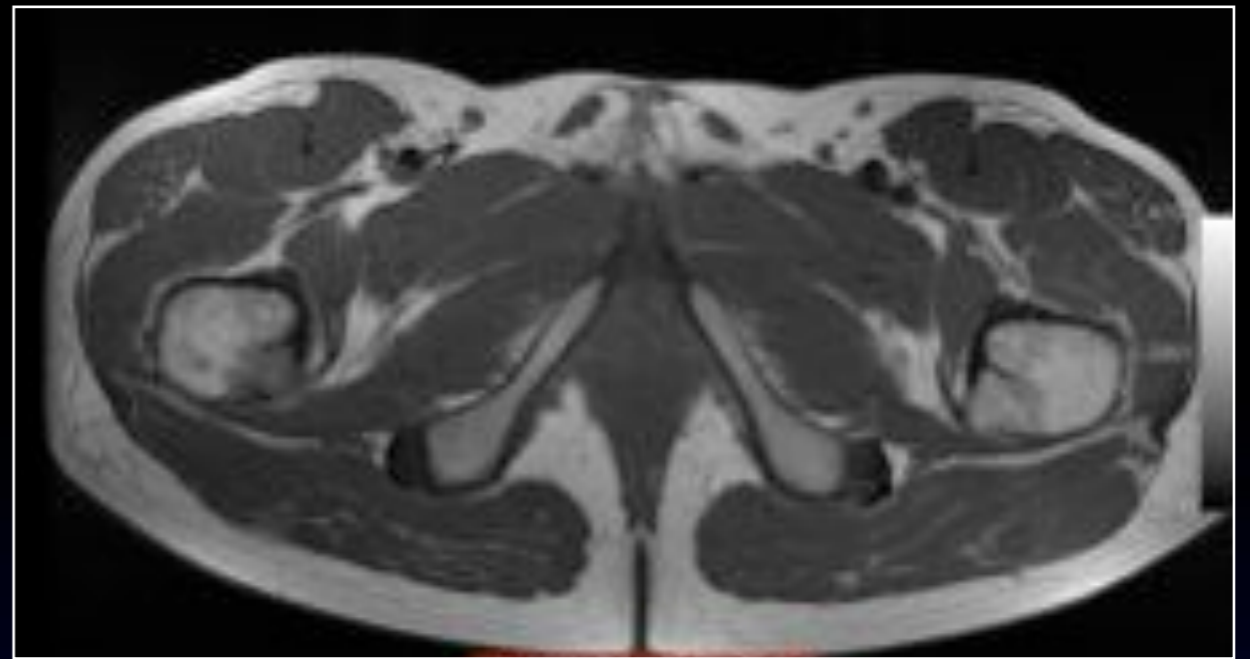

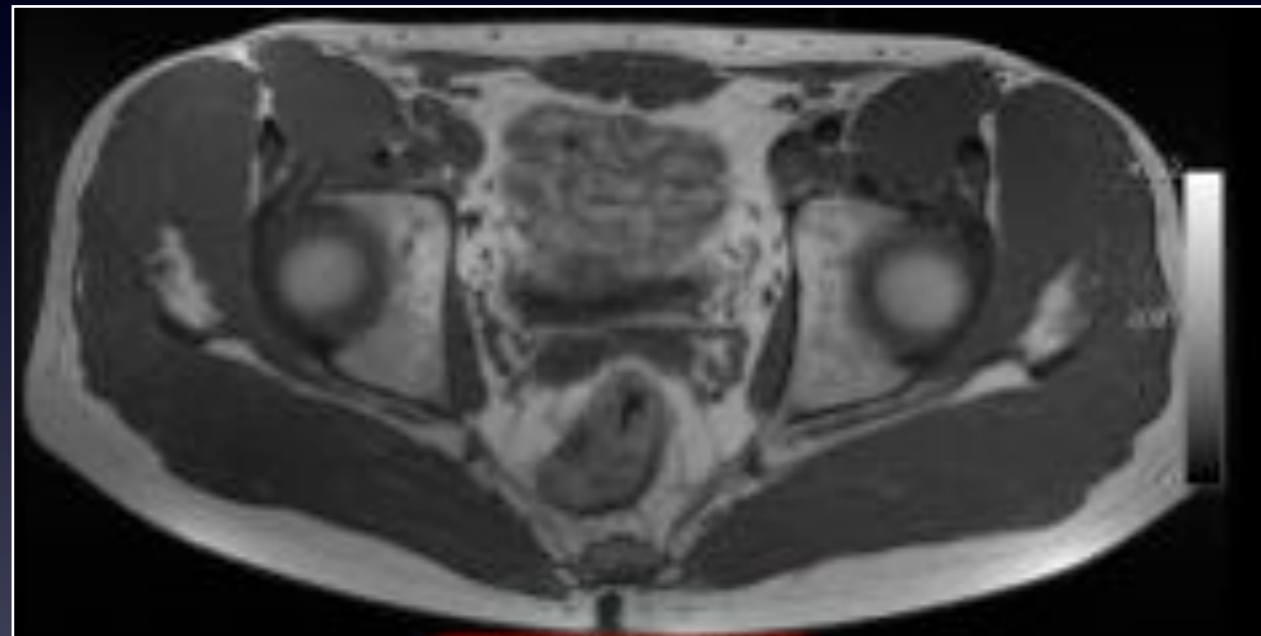

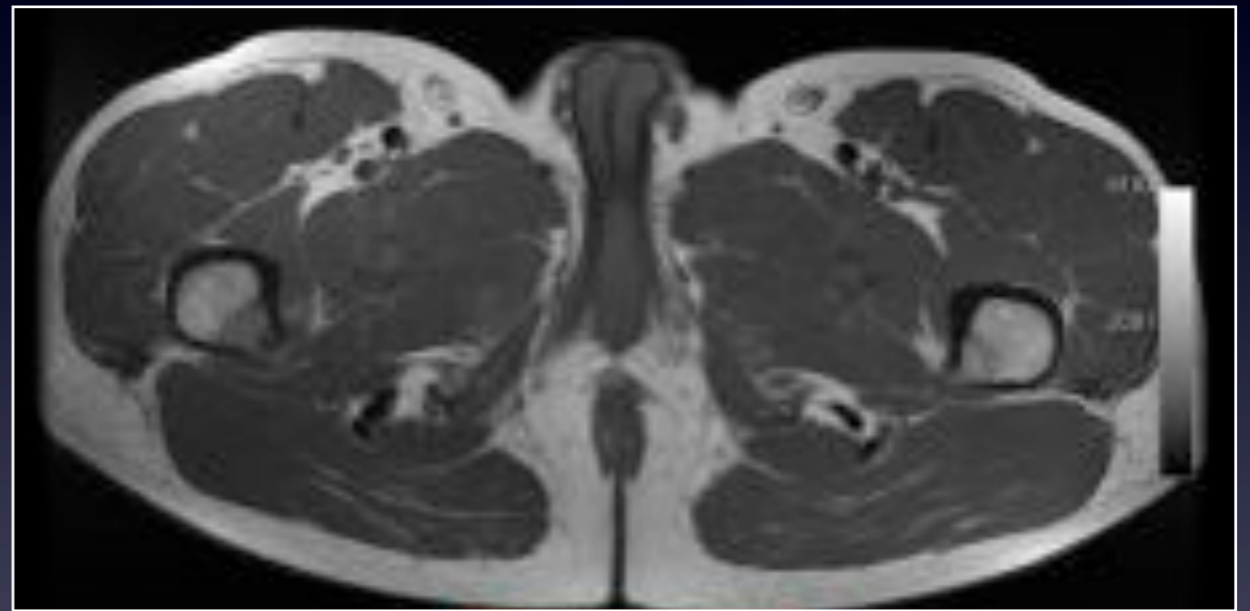

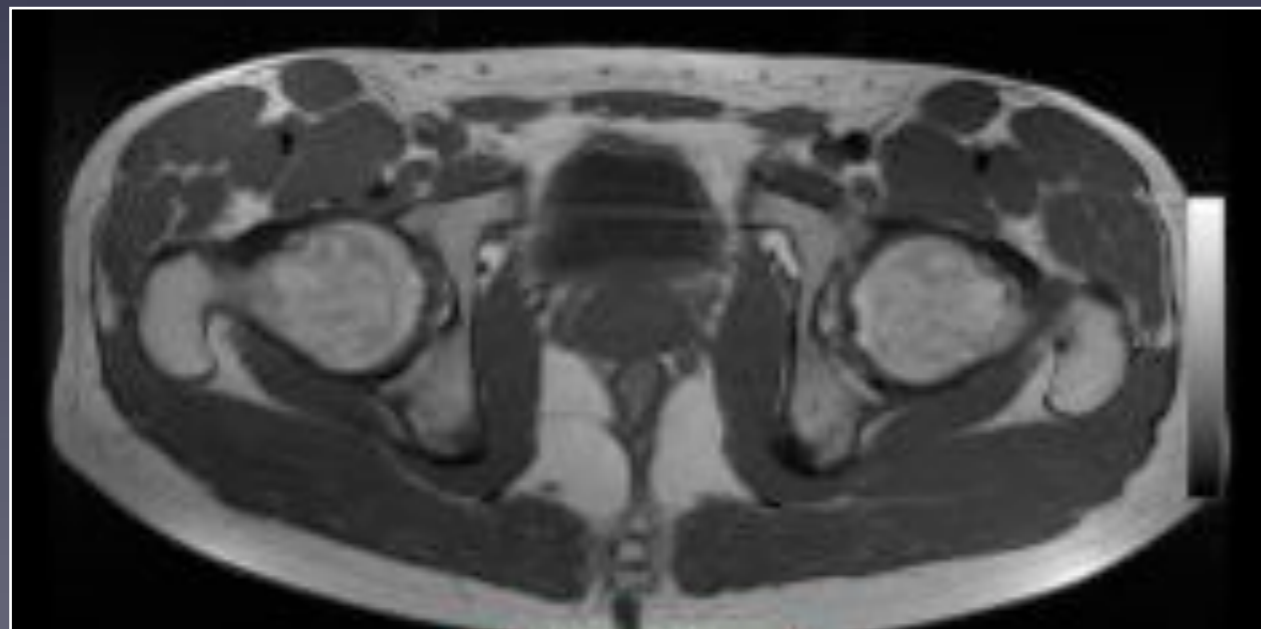

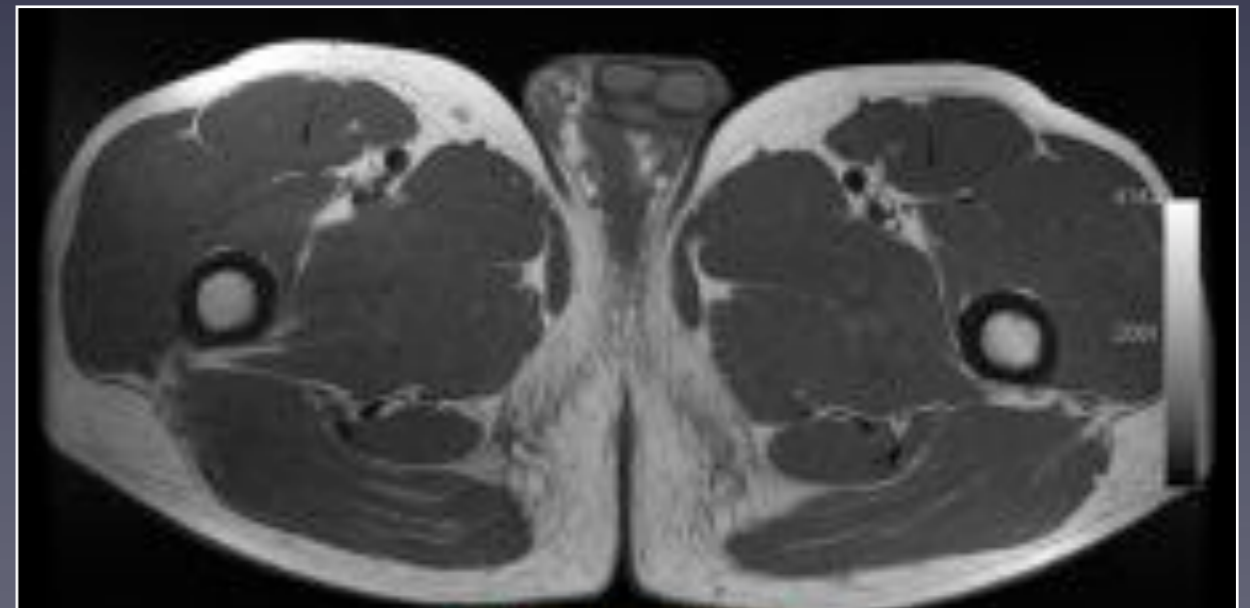

# Coronal T1



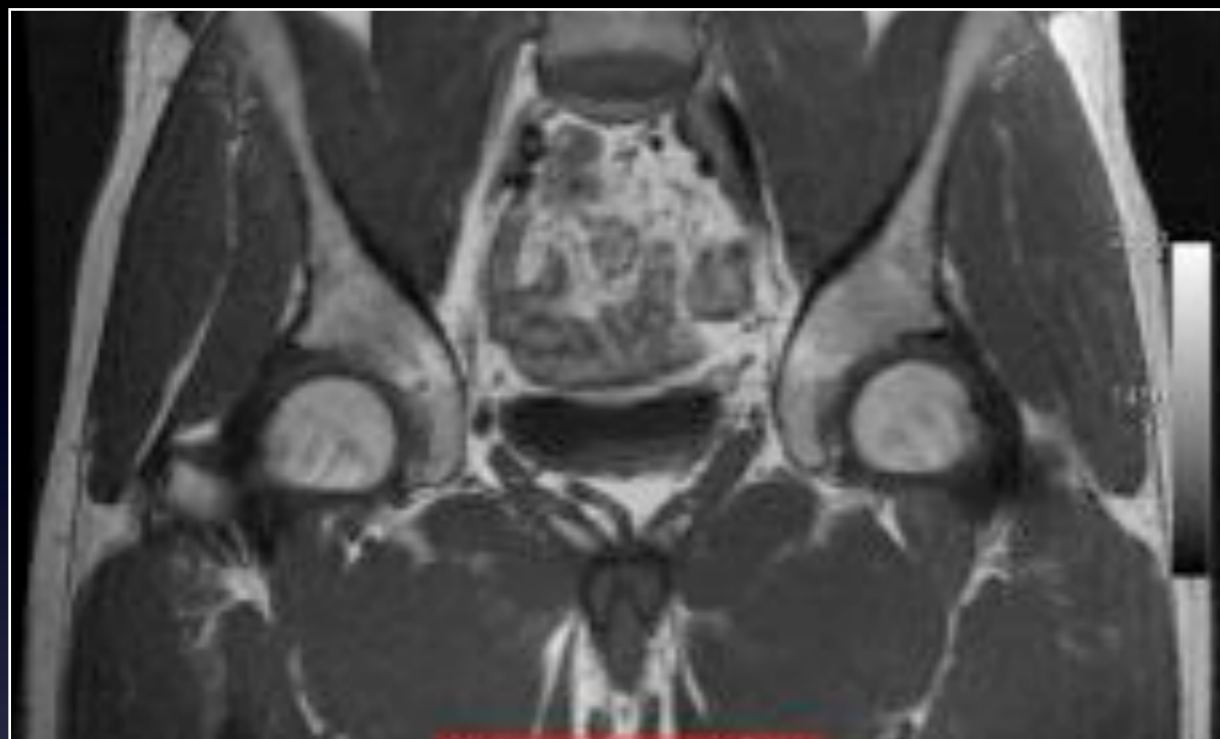

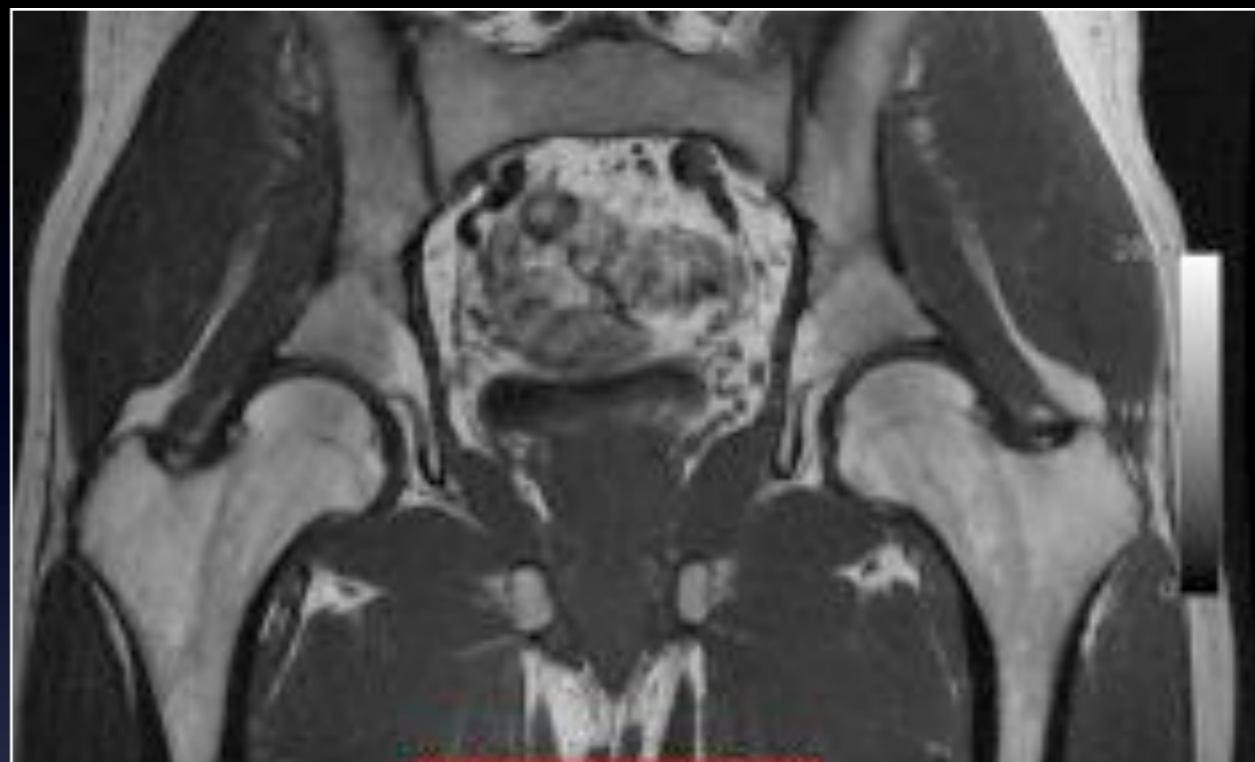

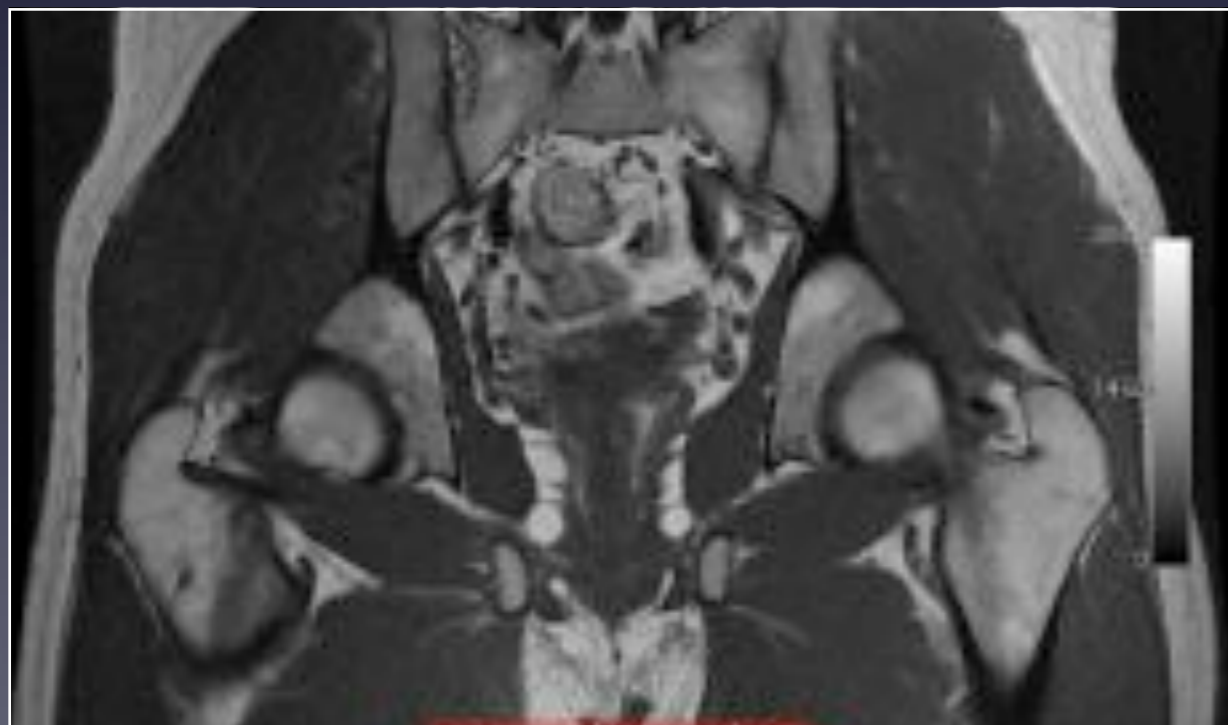

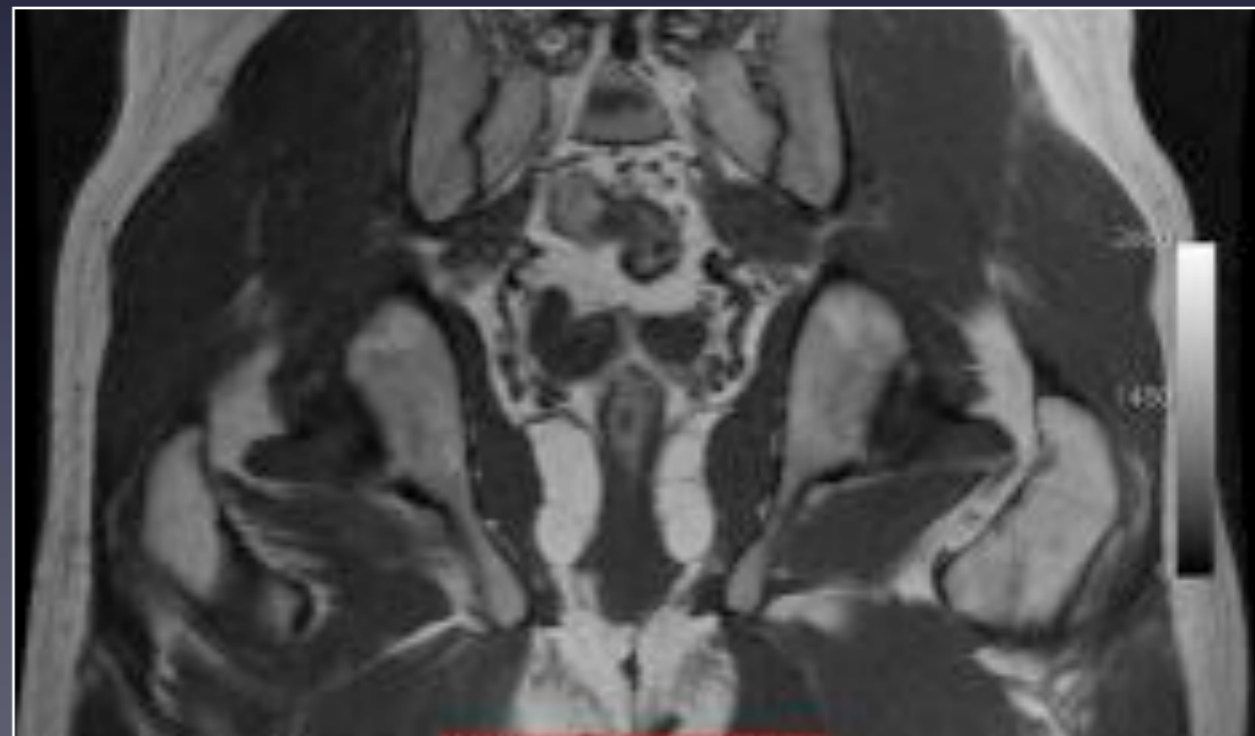

# Arthro-scanner Novembre 2011

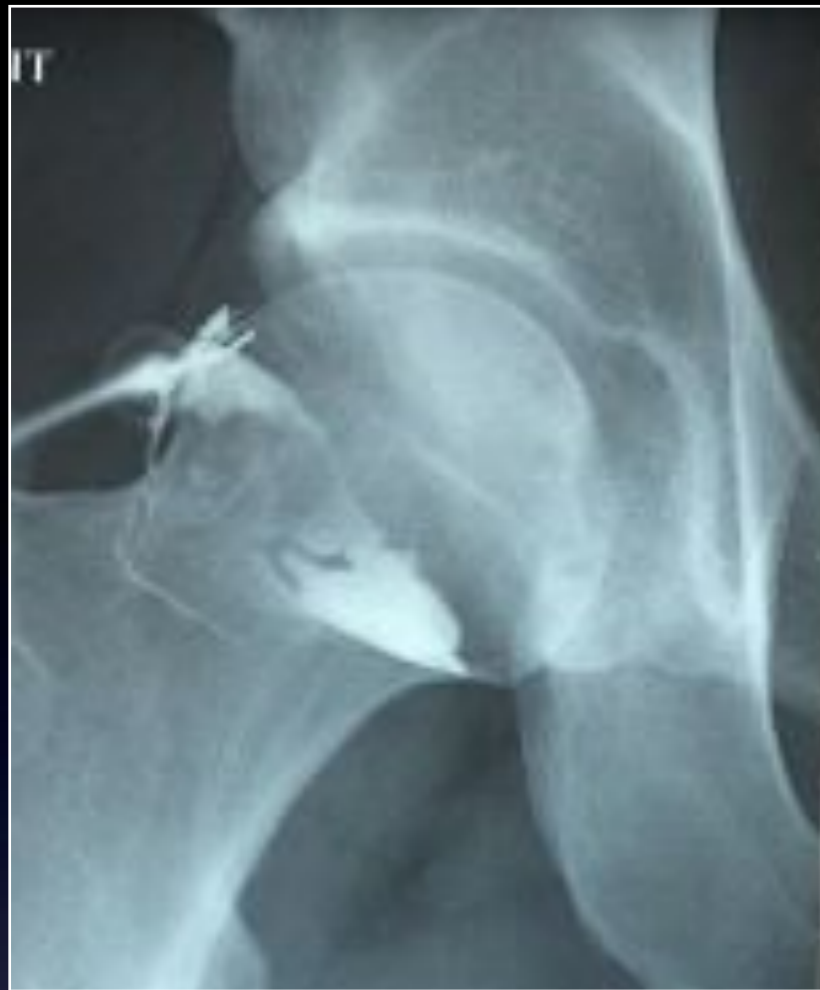

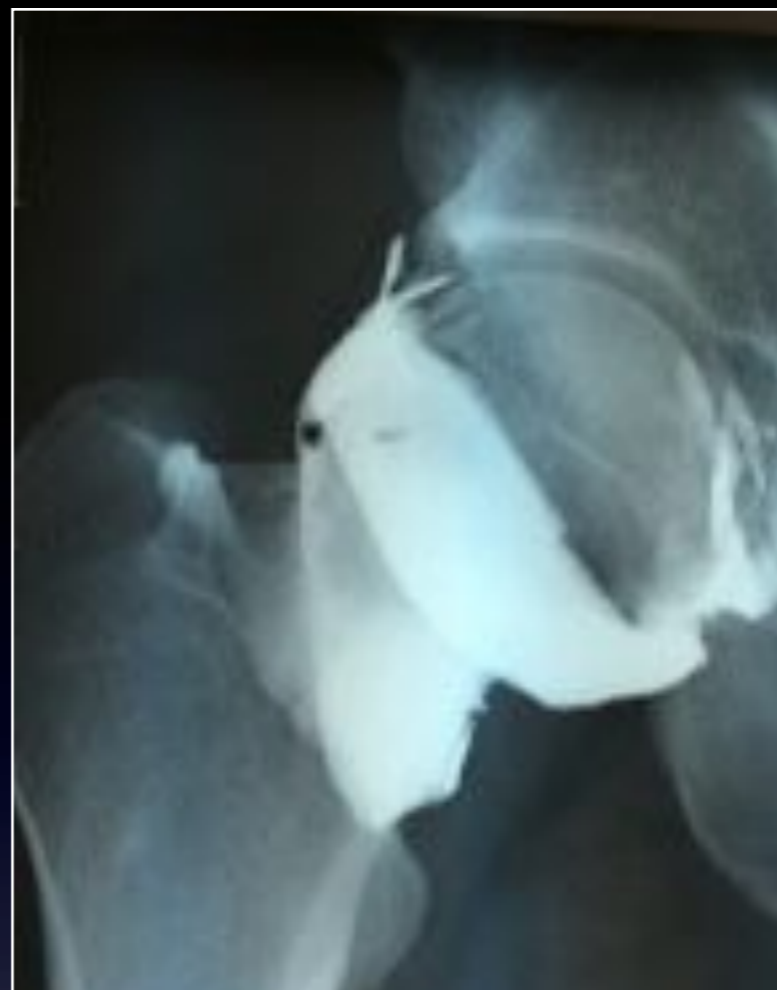

# Arthrographie

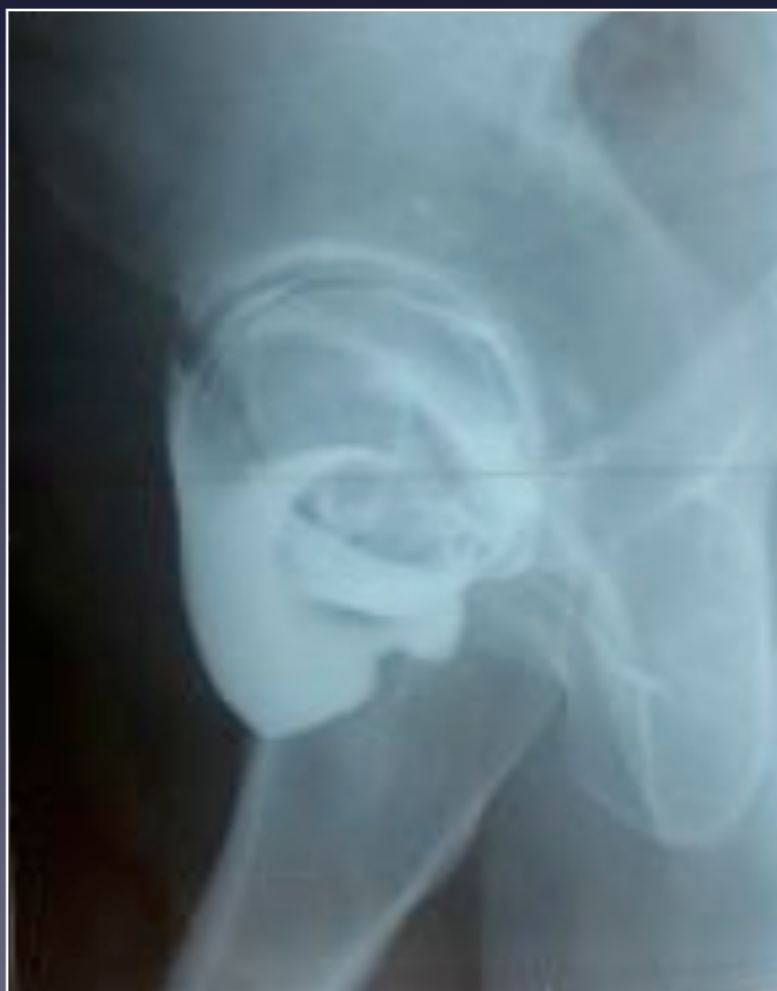

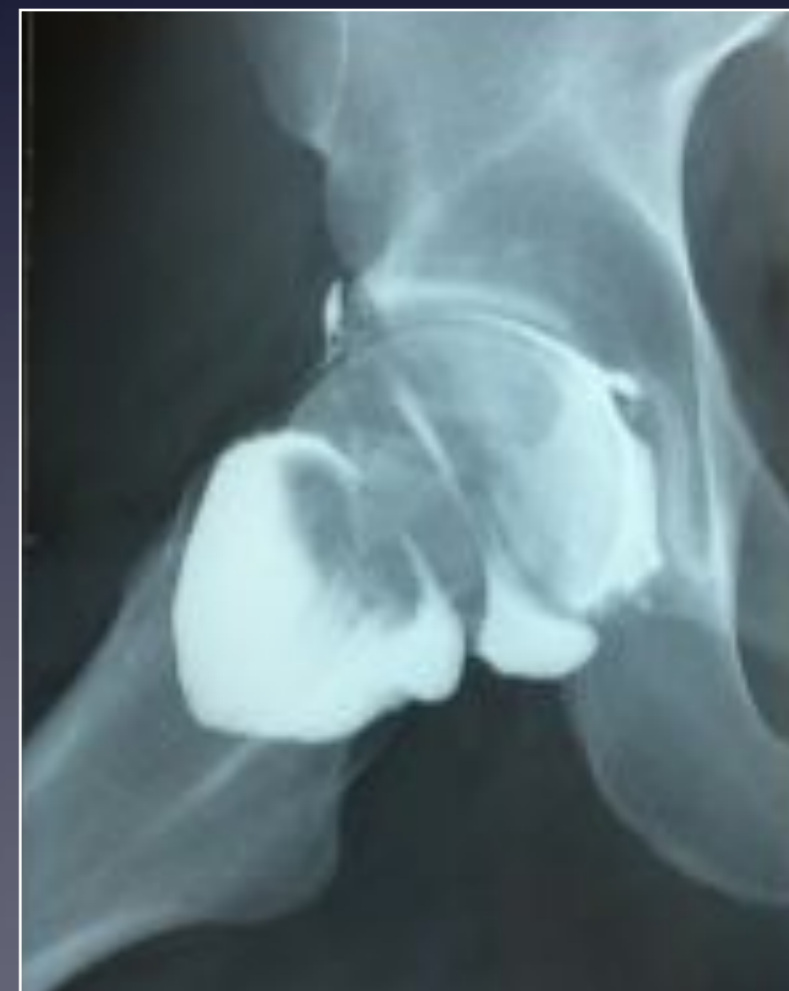

# Volume axial Transverse



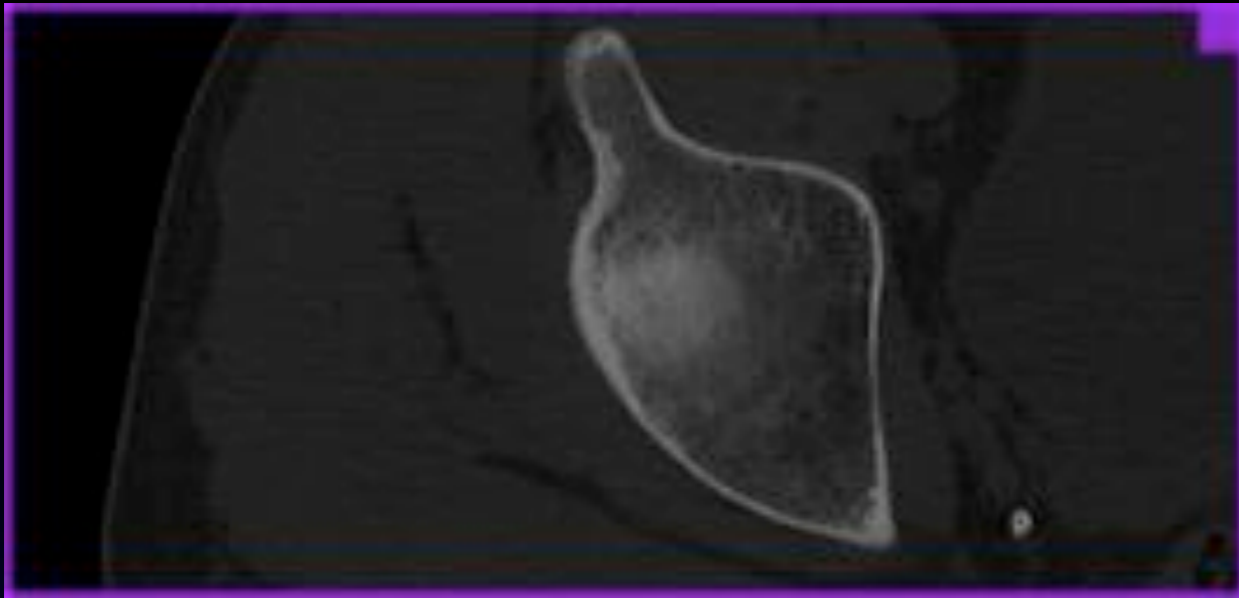

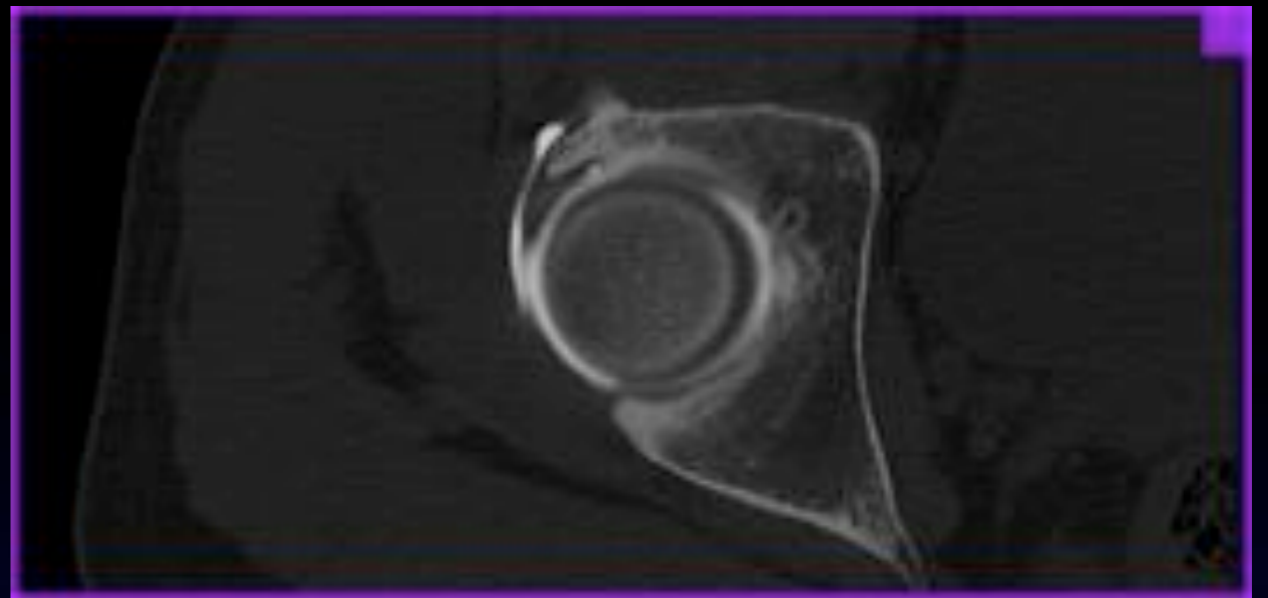

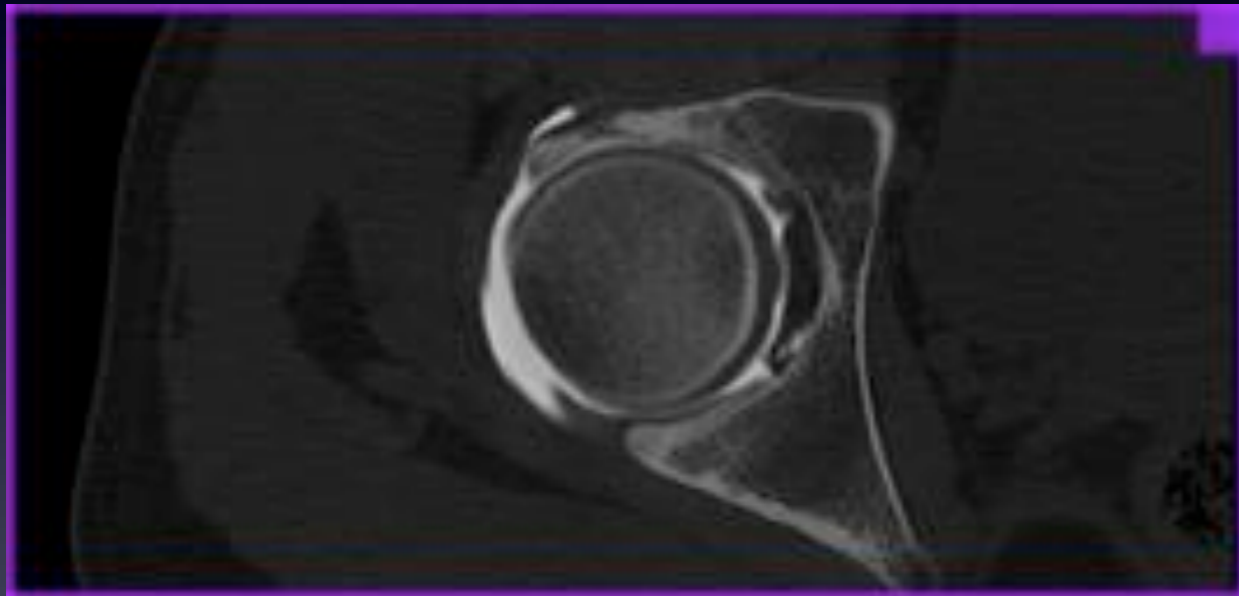

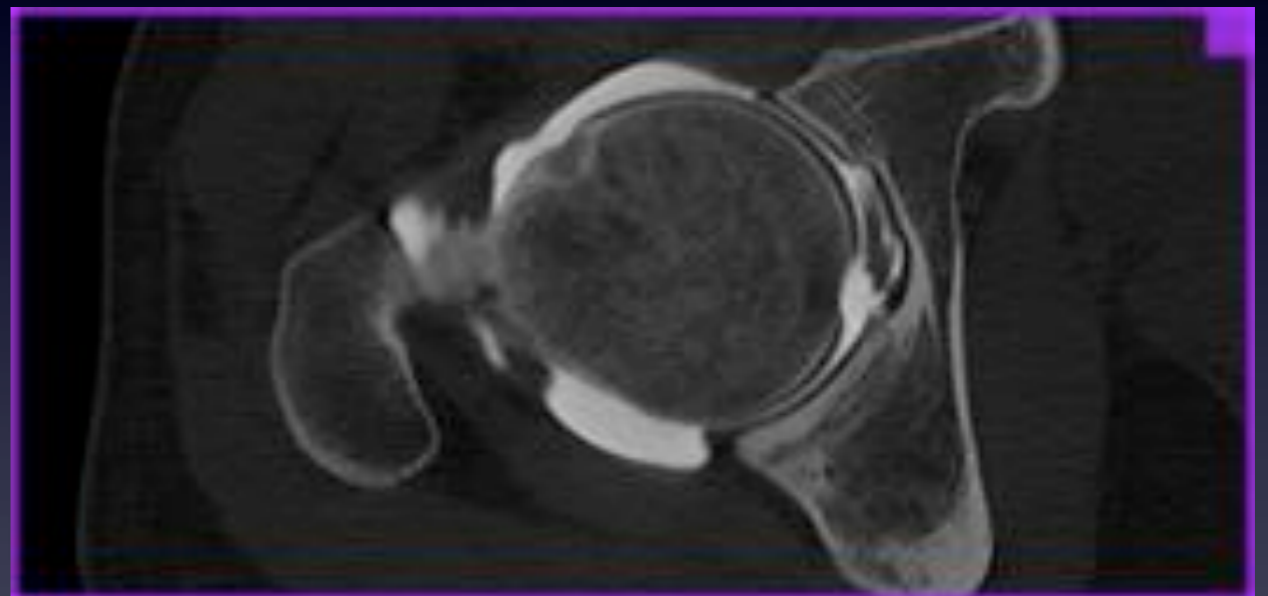

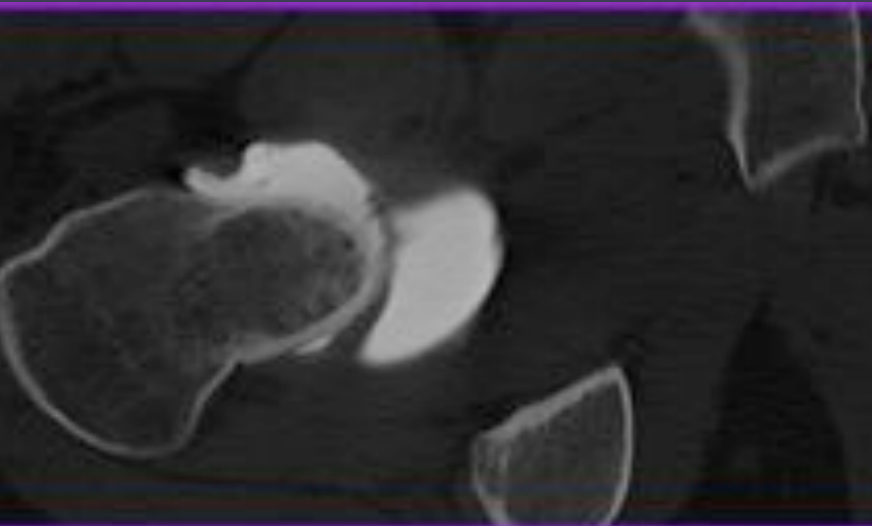

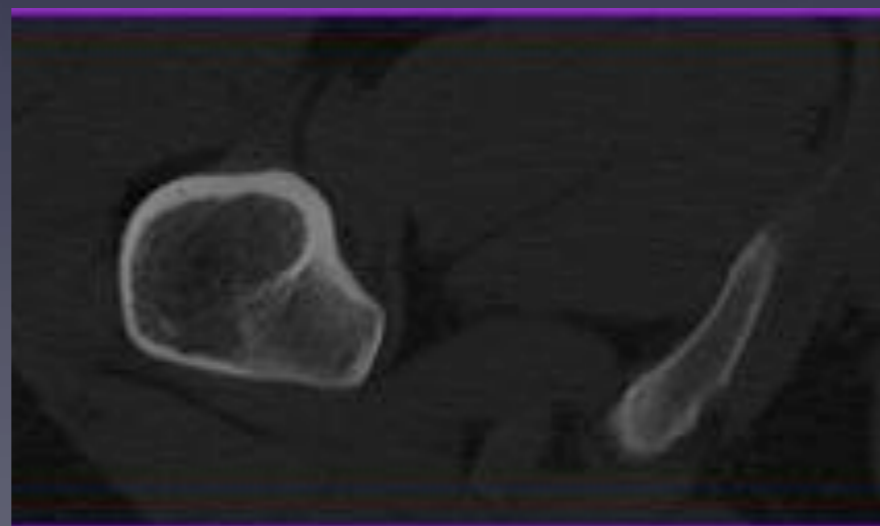

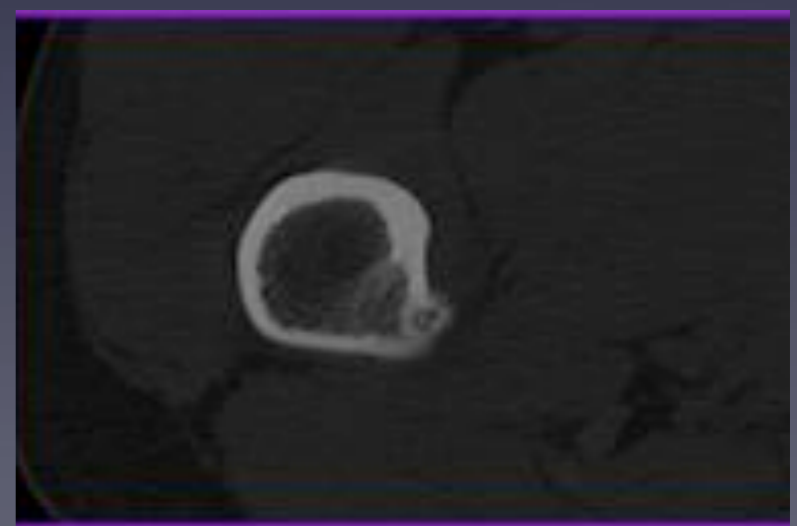

# MPR Coronales



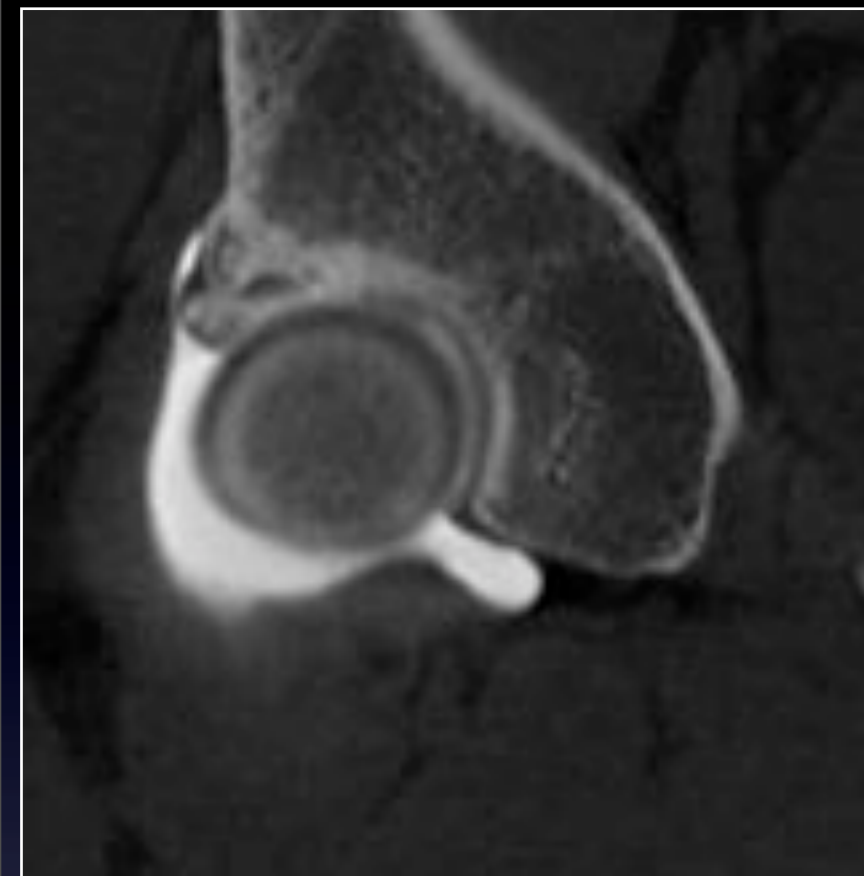

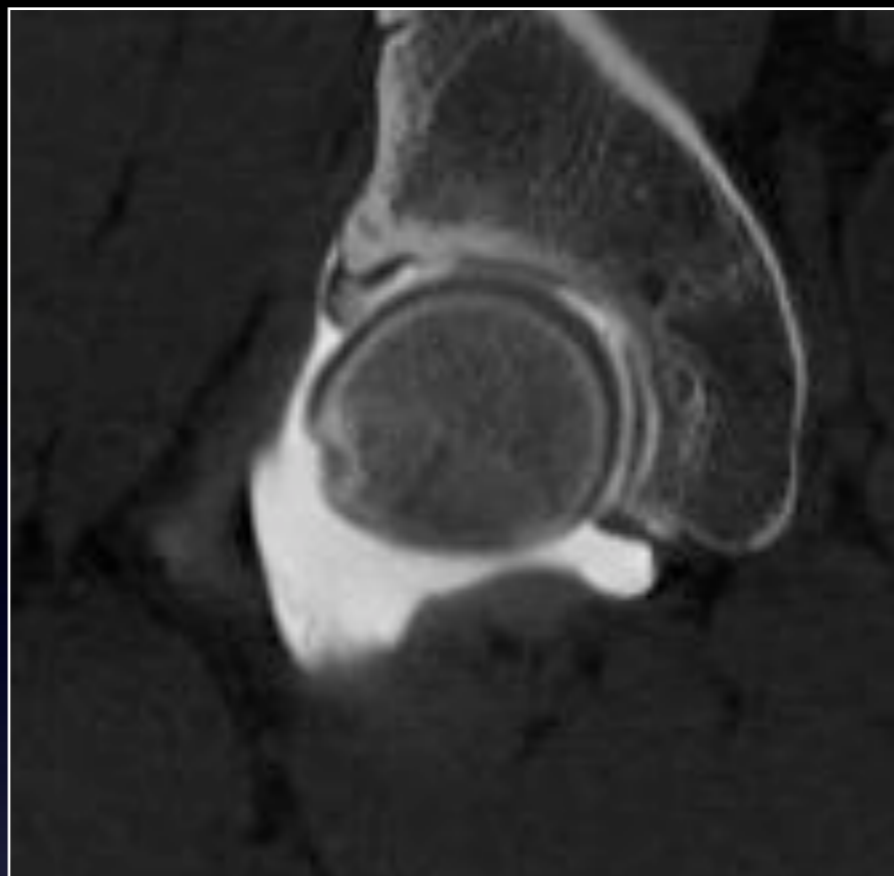

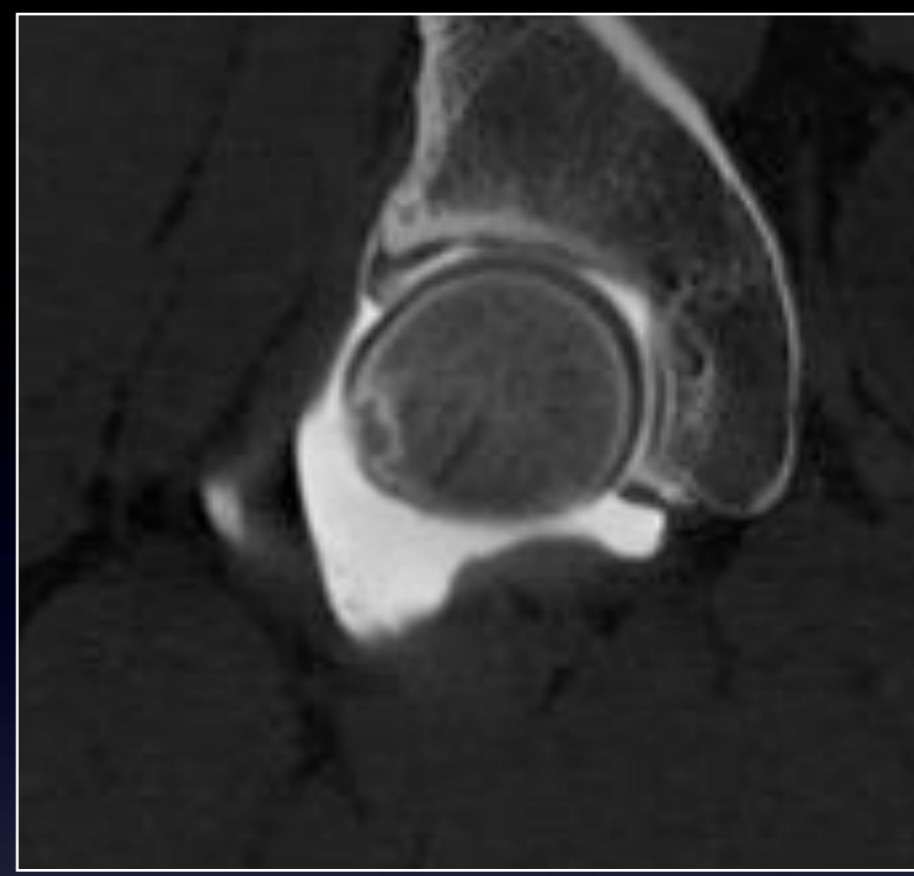

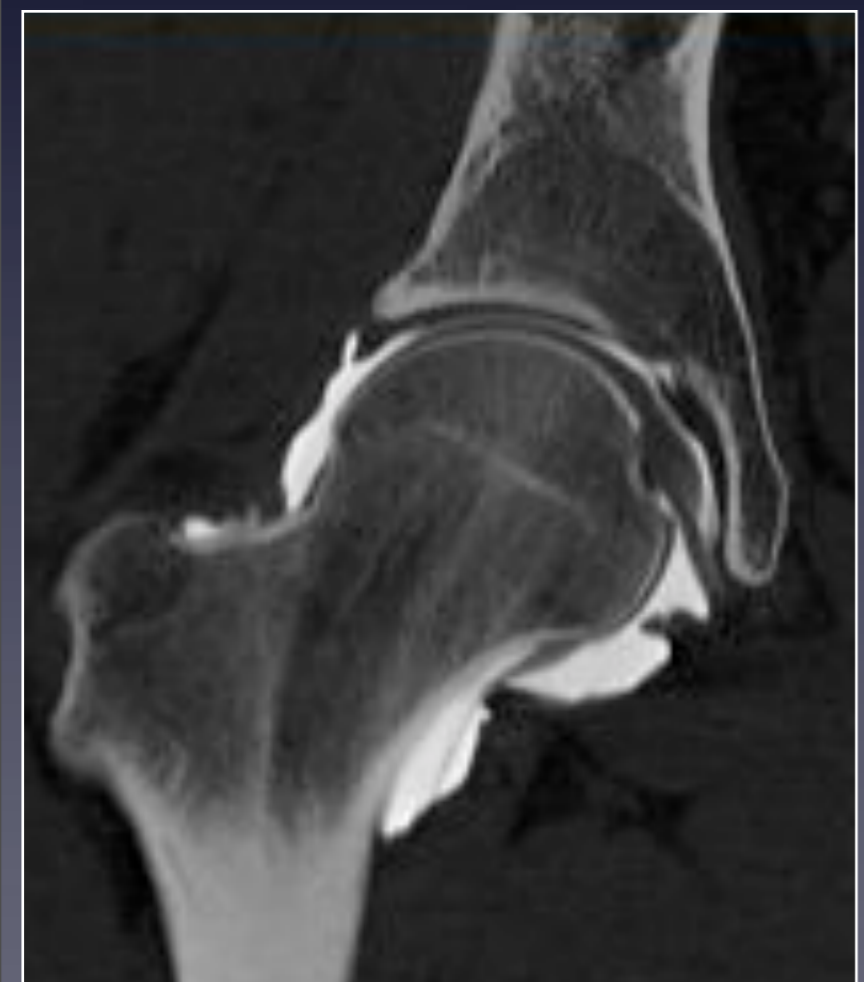

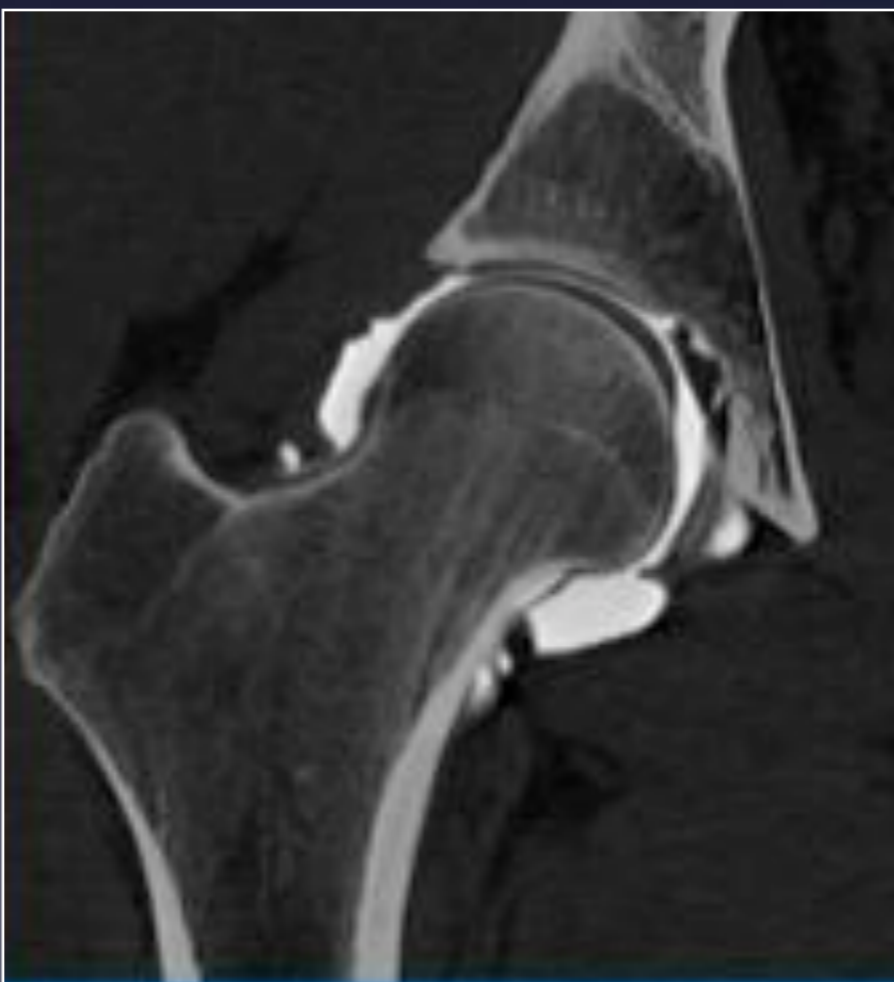

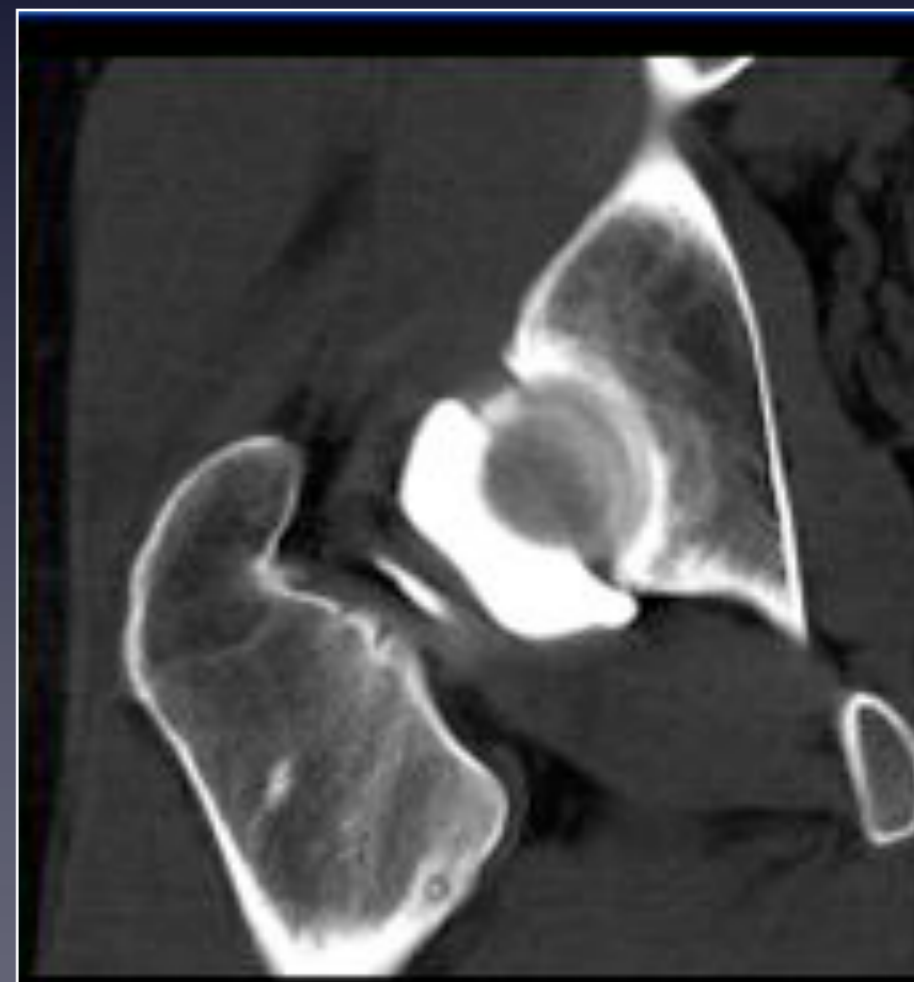

# MPR Sagittales



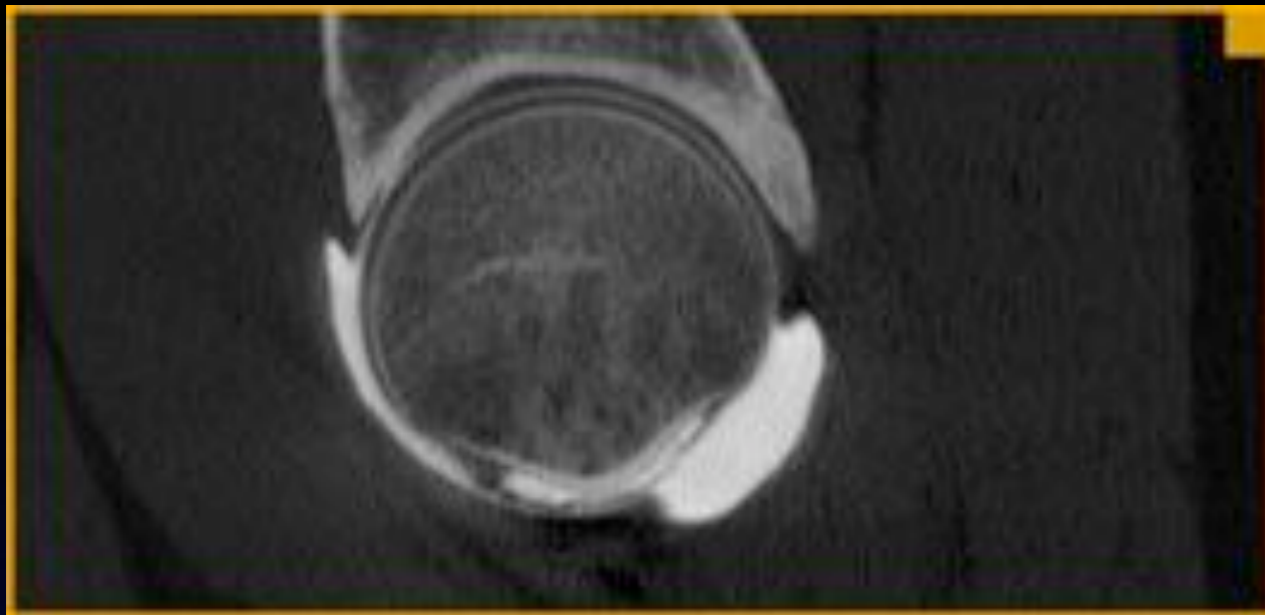

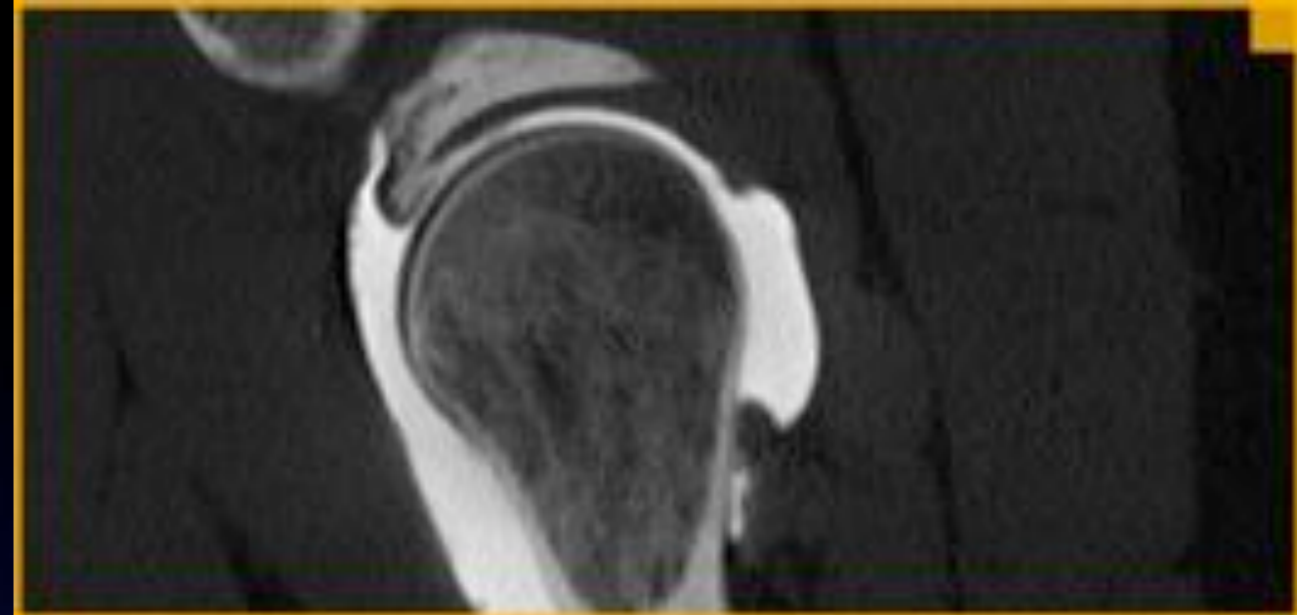

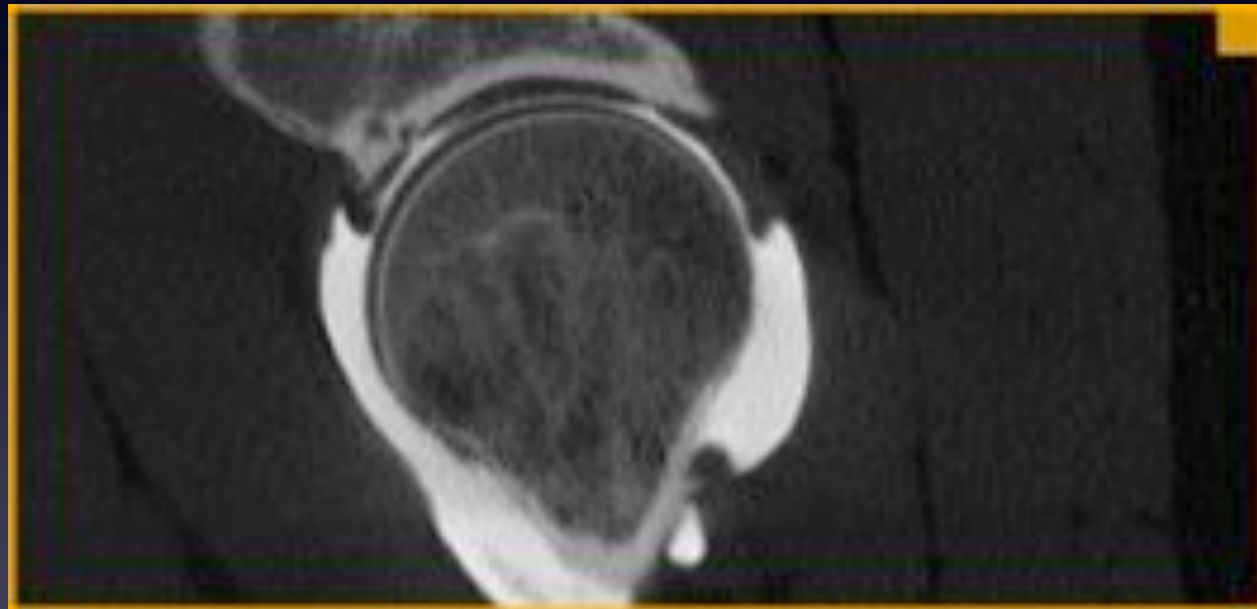

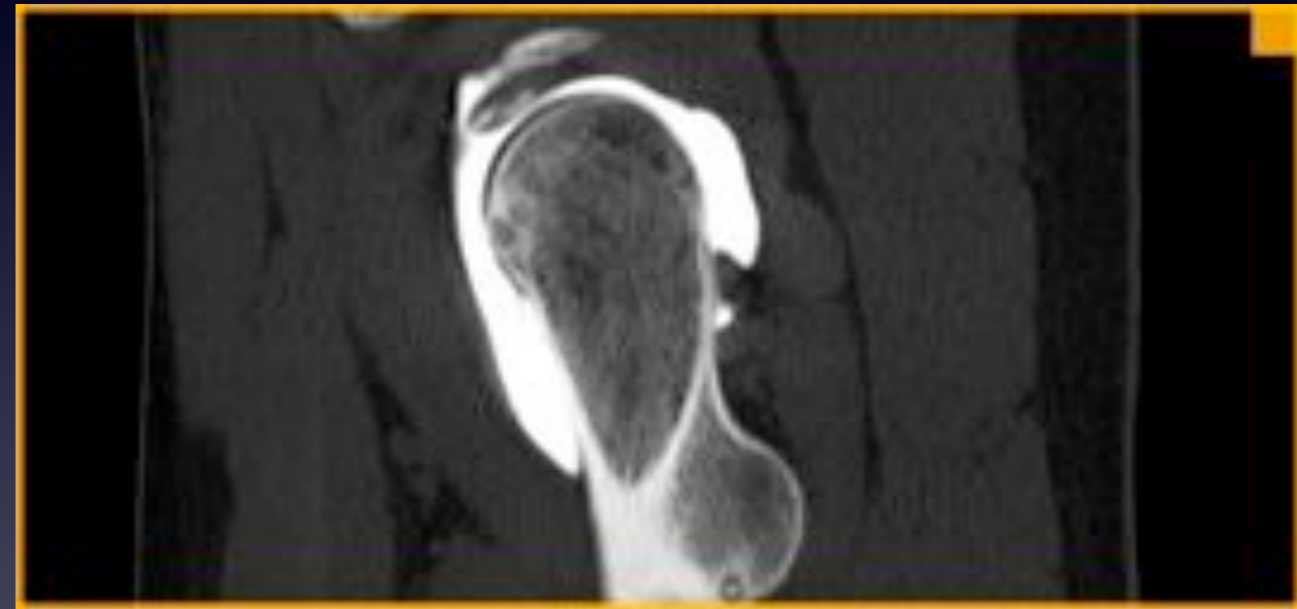

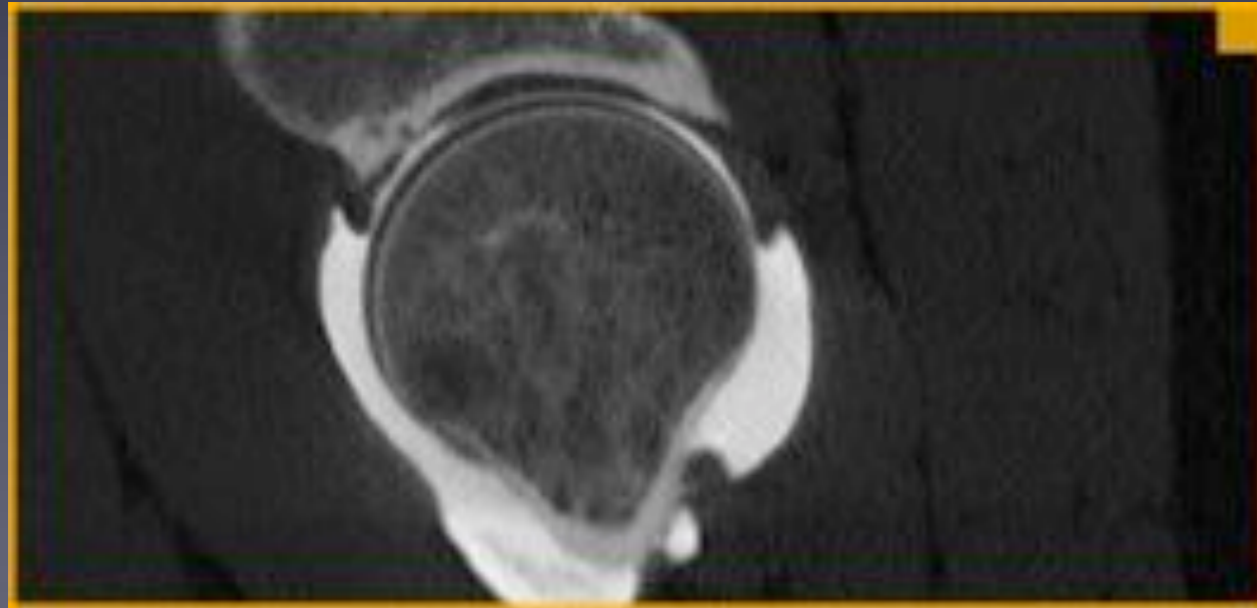

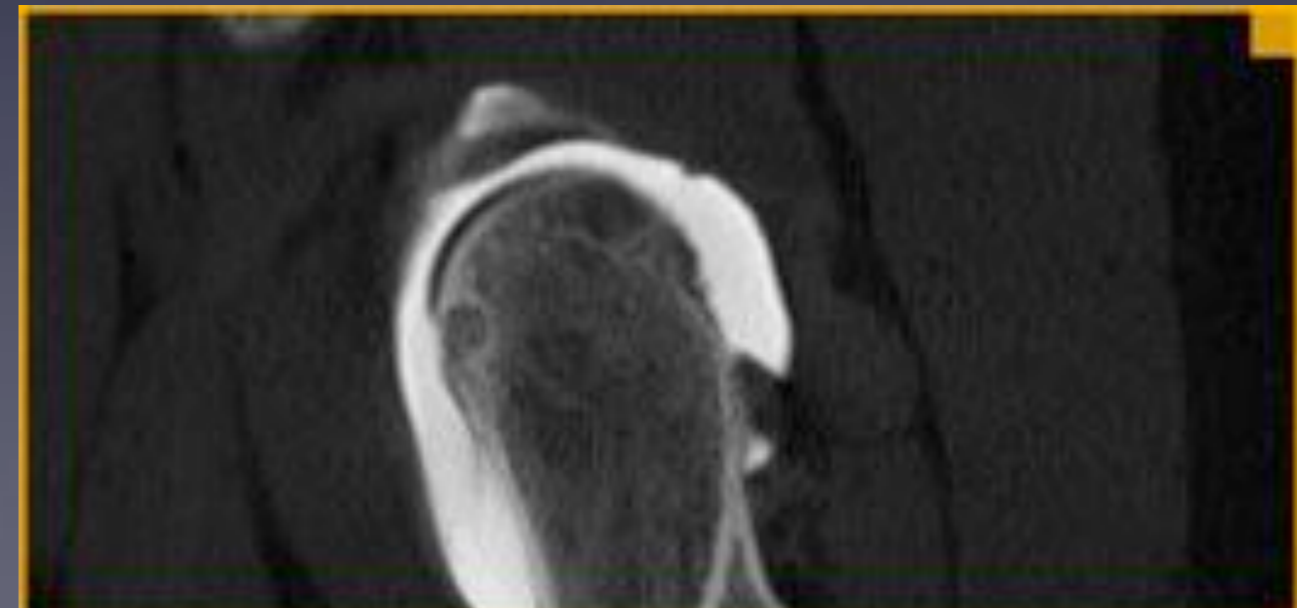

# MPR dans l'axe du col fémoral



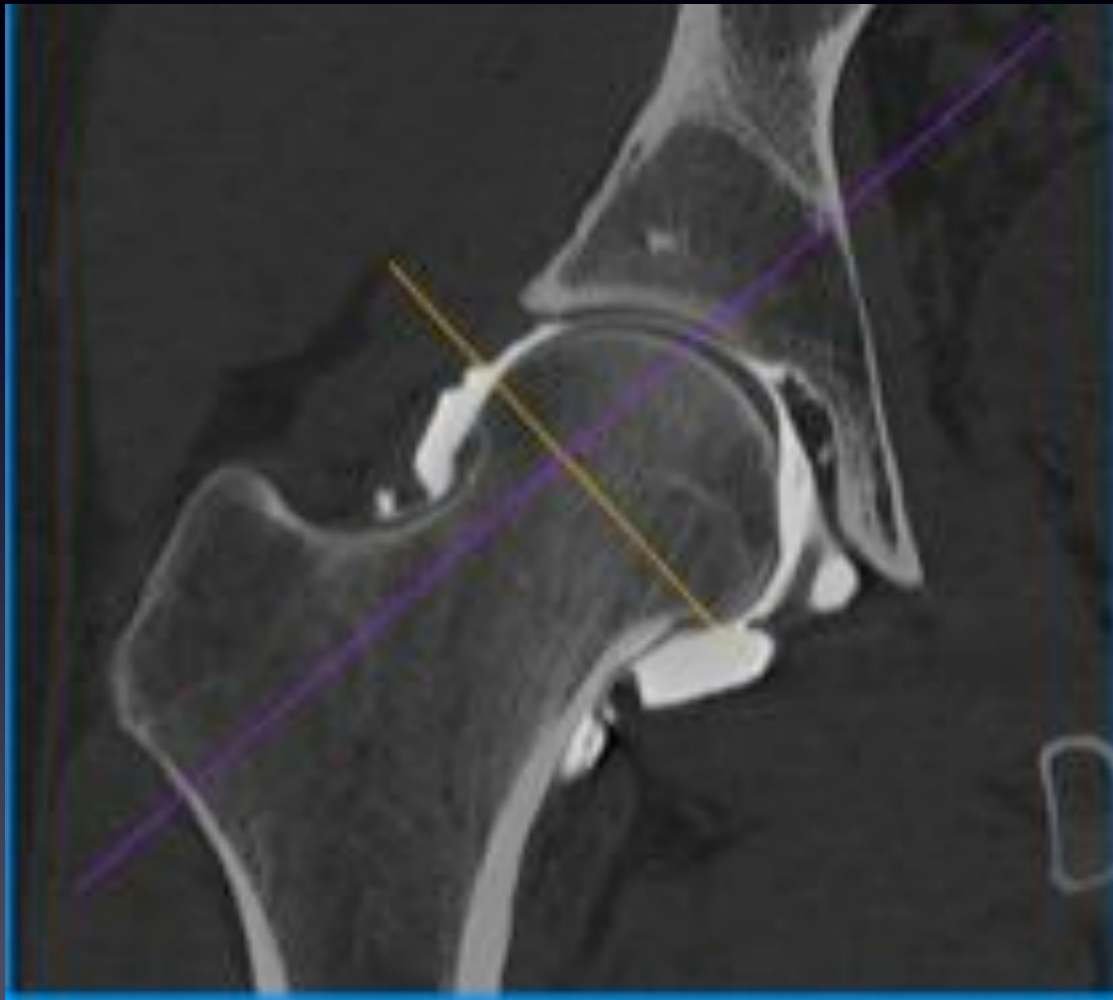

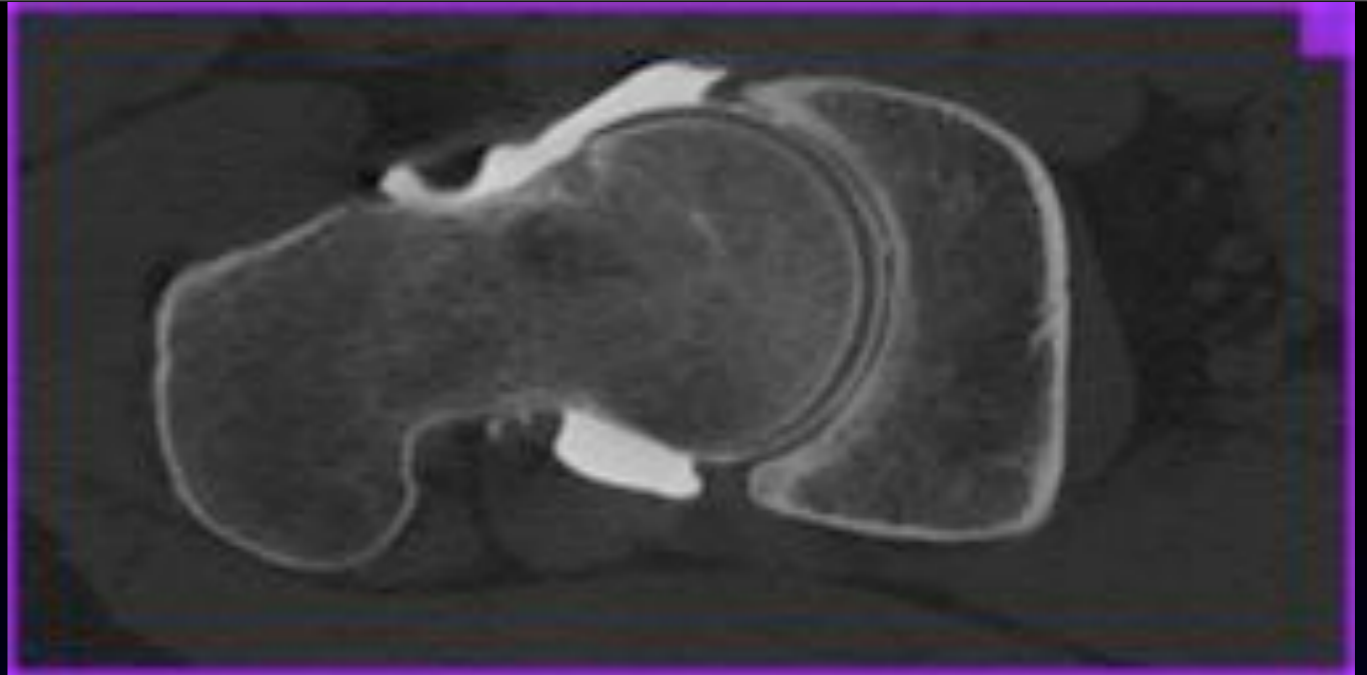

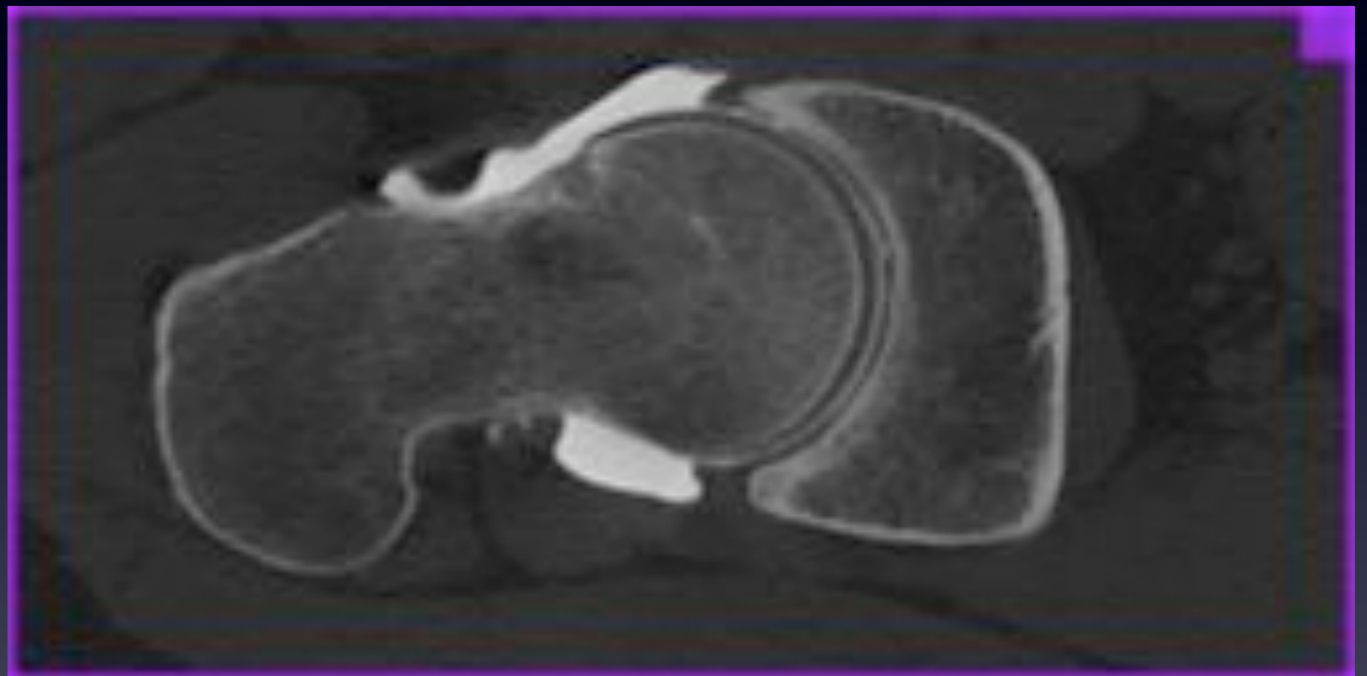

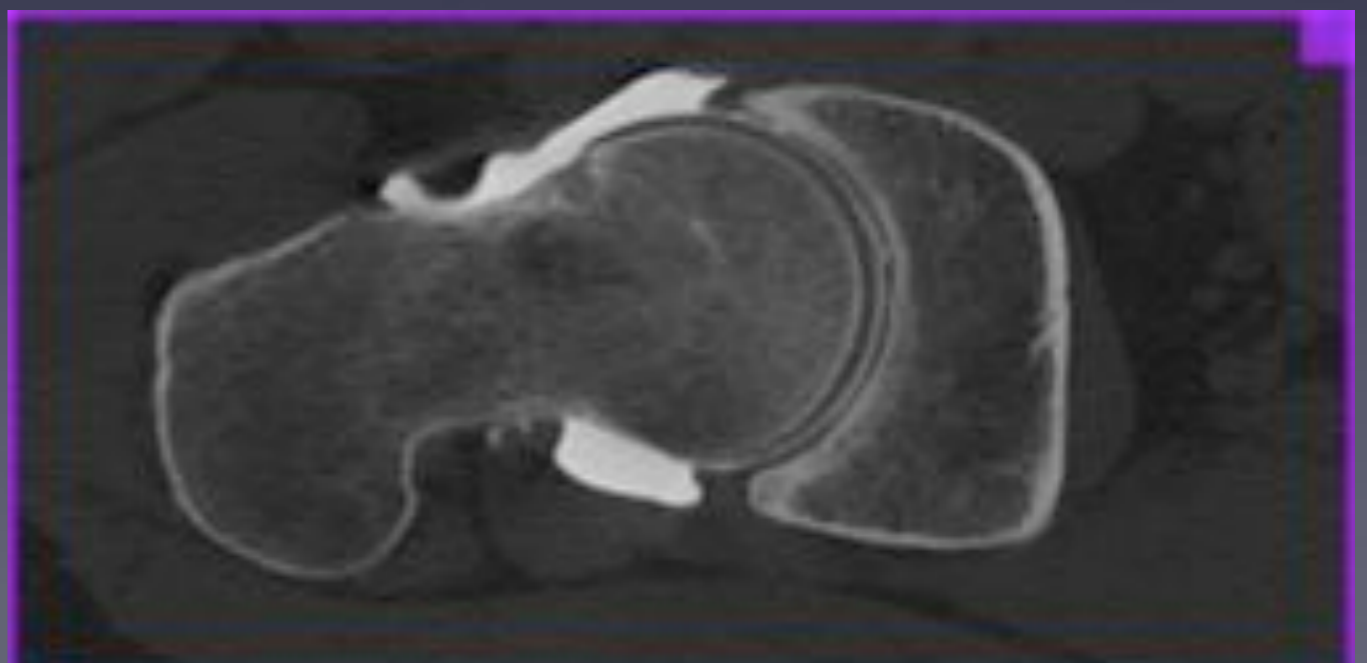

Avez vous besoin d'examens complémentaires ?

Quel est votre diagnostic positif

Quels sont les diagnostics différentiels ?

