

Patient de 25 ans. Tuméfaction
« tumorale » cervicale antérieure haute.

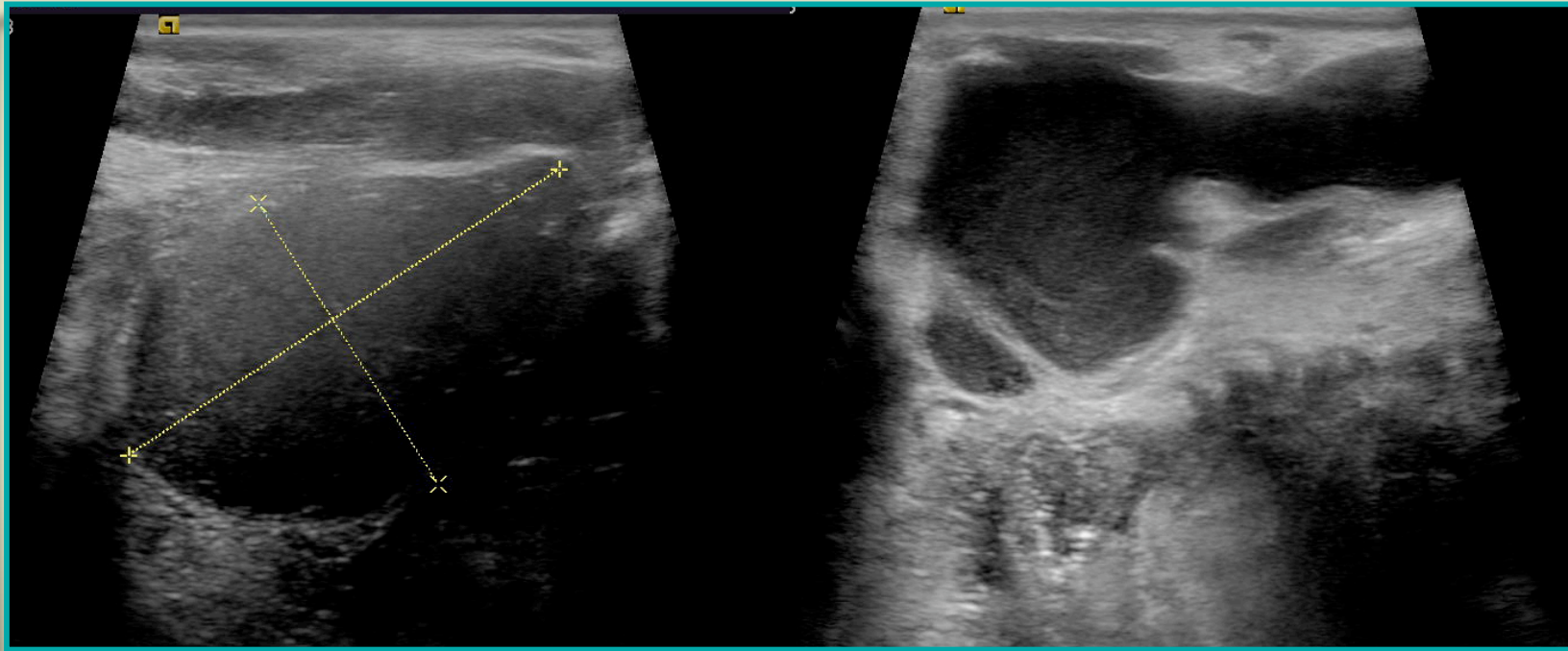

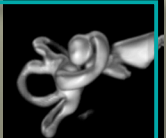

Image kystique du plancher buccal

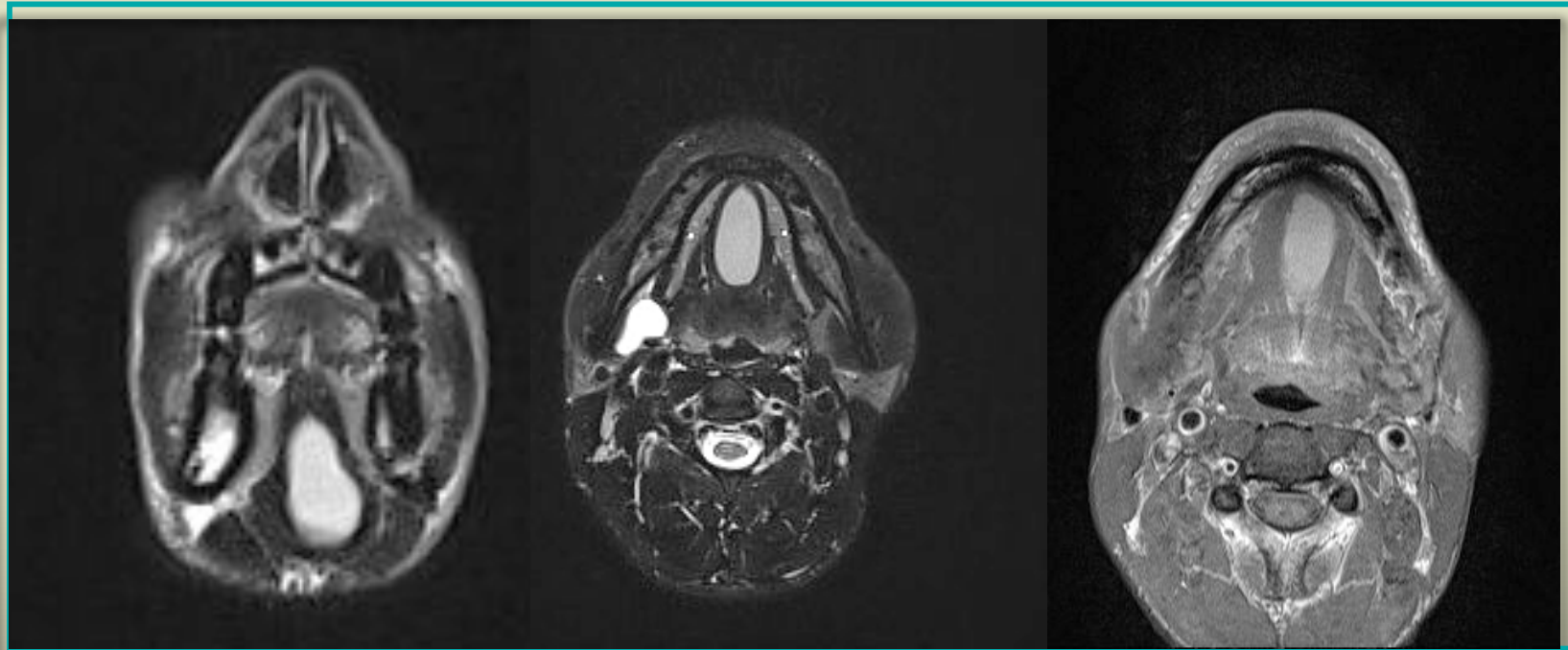

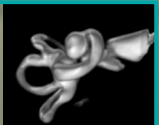

« Grenouillette » (Ranula)

=rétention salivaire (mucocèle)
sub-linguale, glandes accessoires.

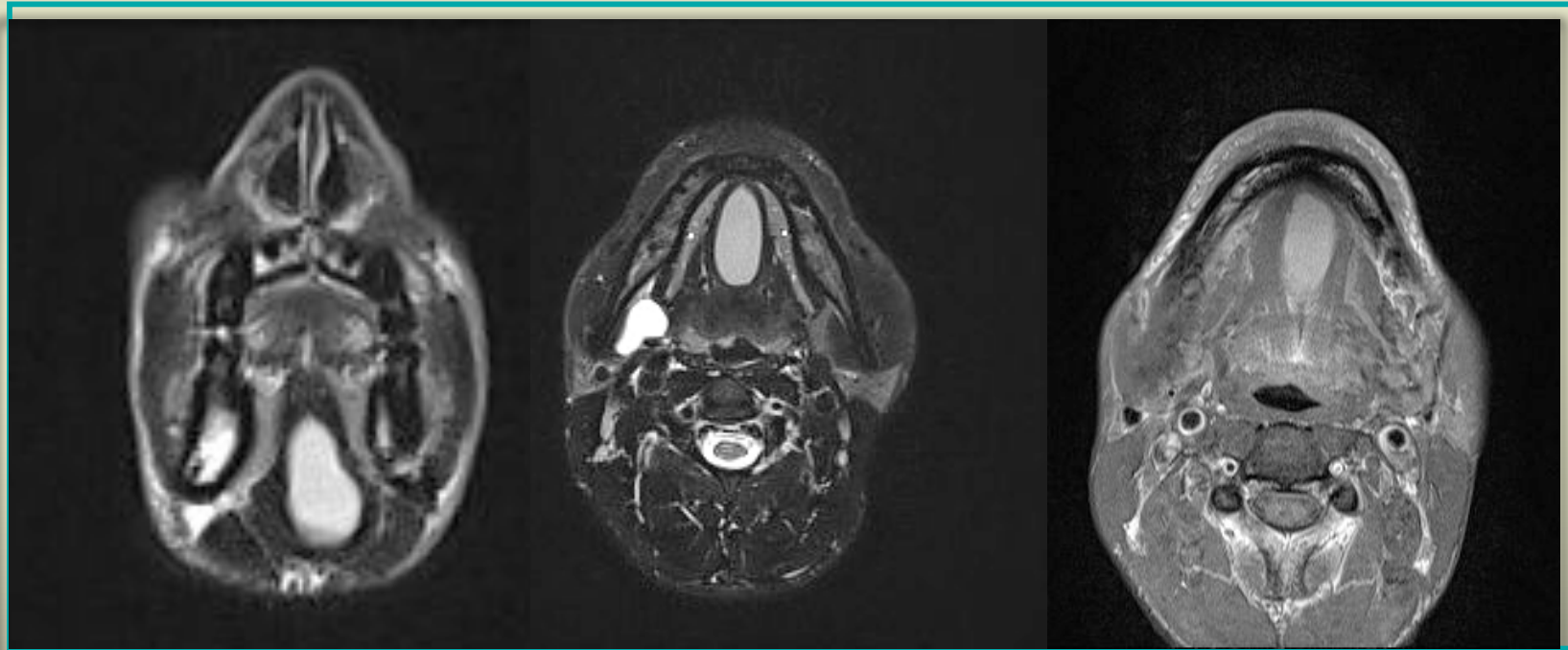

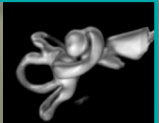

Grenouillette « plongeante »



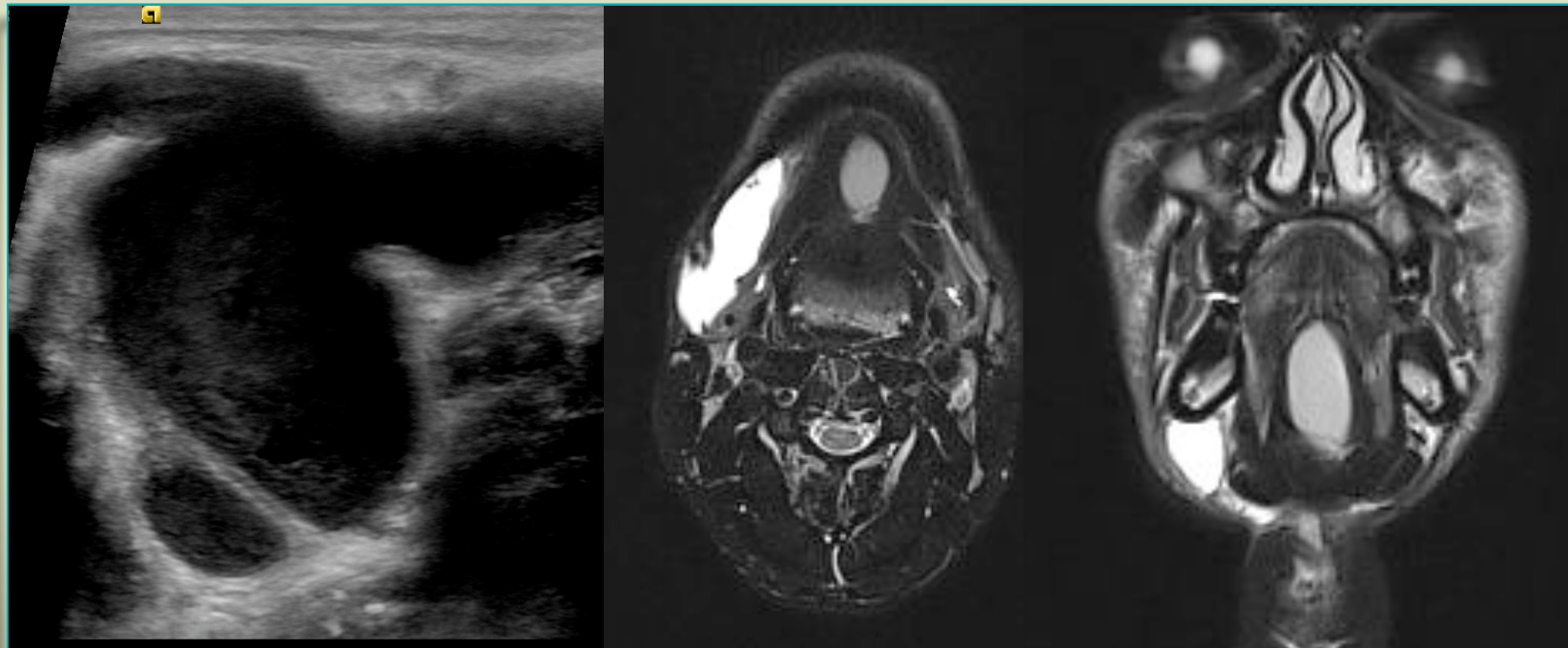

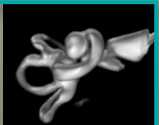

Grenouillette:

- bénin , enfant++
- imagerie: topographie: plancher buccal.



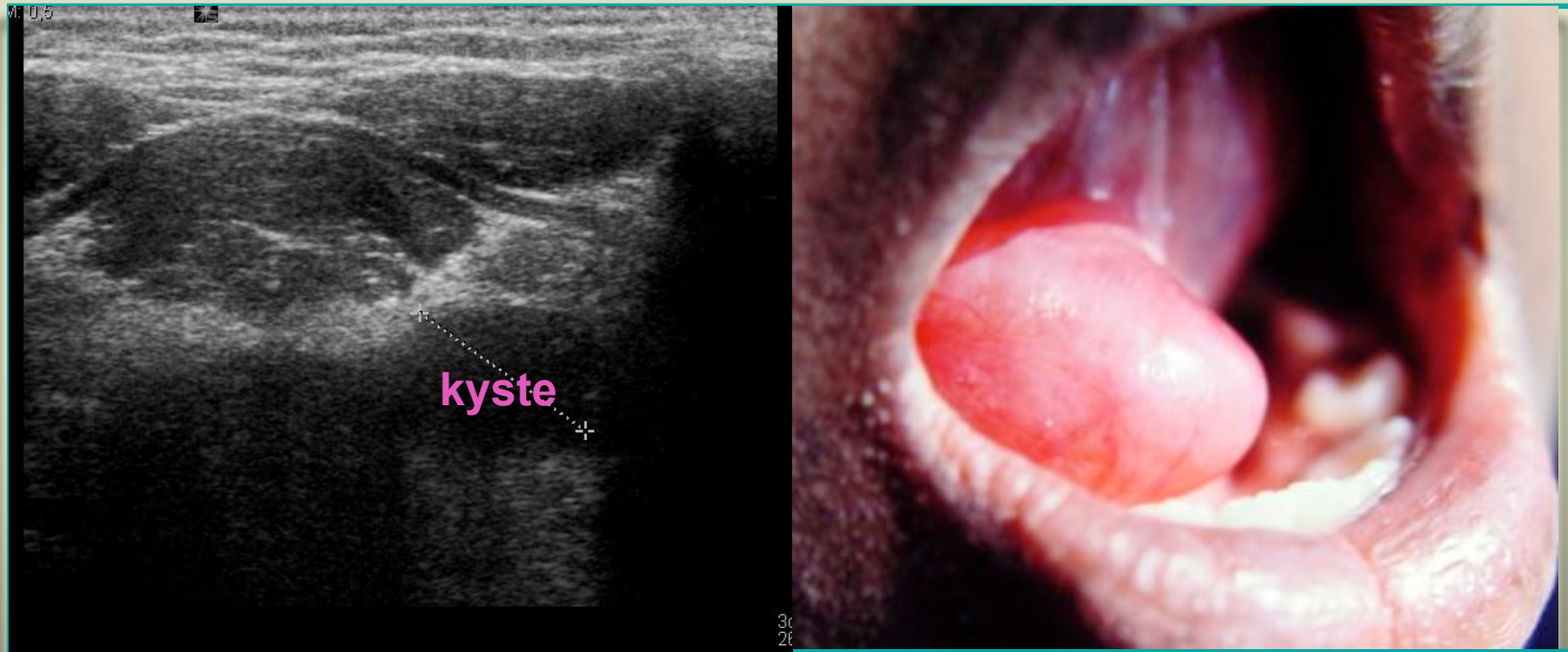

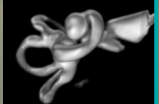

Grenouillette:

- bénin , enfant++
- imagerie: topographie: plancher buccal.



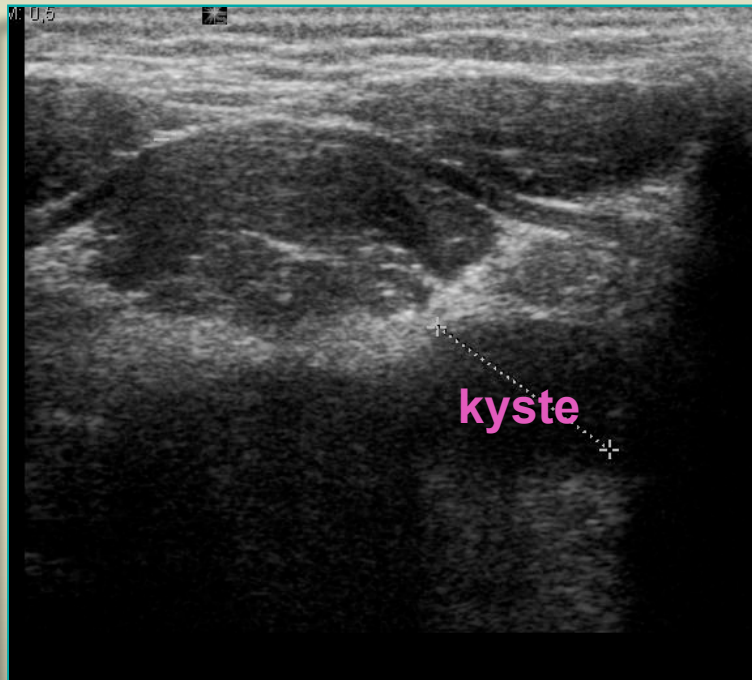

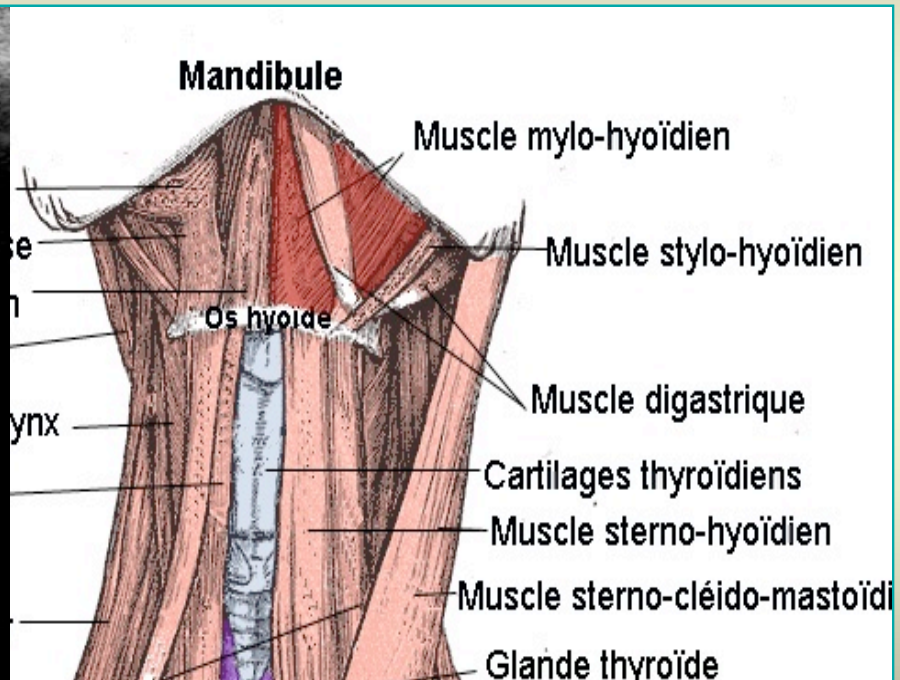

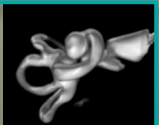

Grenouillette:

- bénin , enfant++
- imagerie: topographie: plancher buccal.



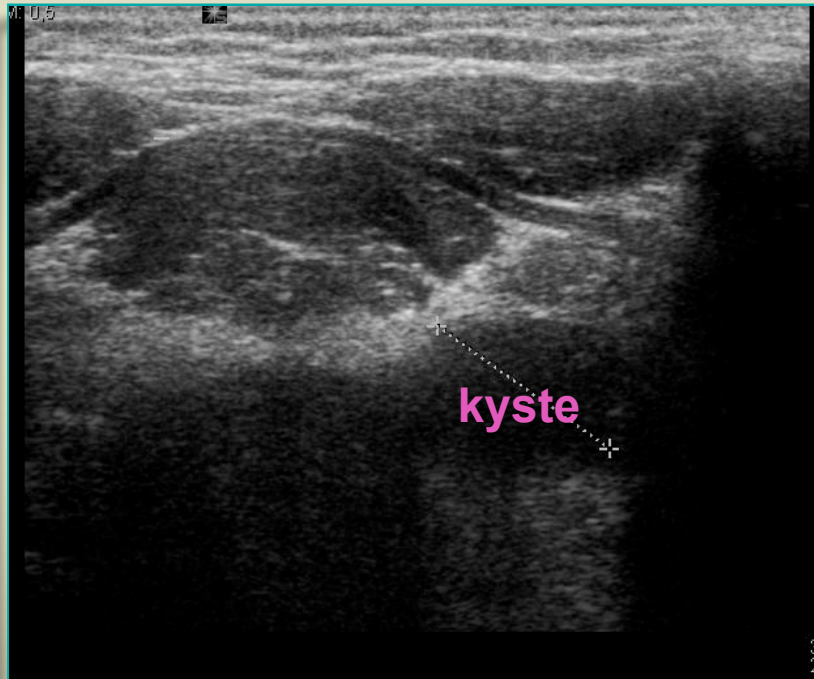

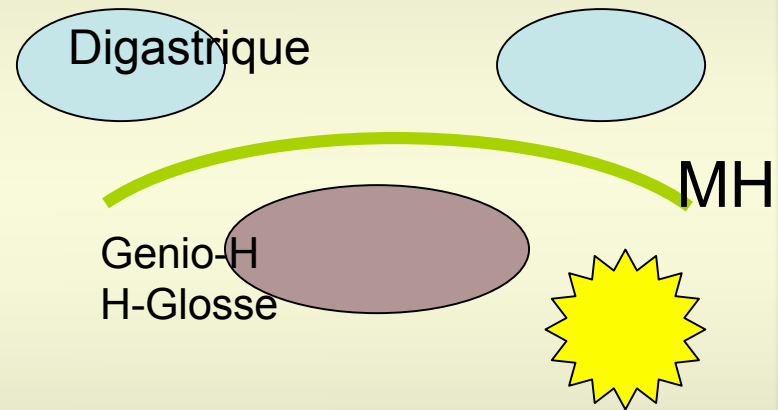

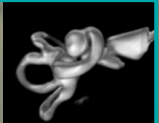

Grenouillette:

- bénin , enfant++
- imagerie: topographie: plancher buccal.



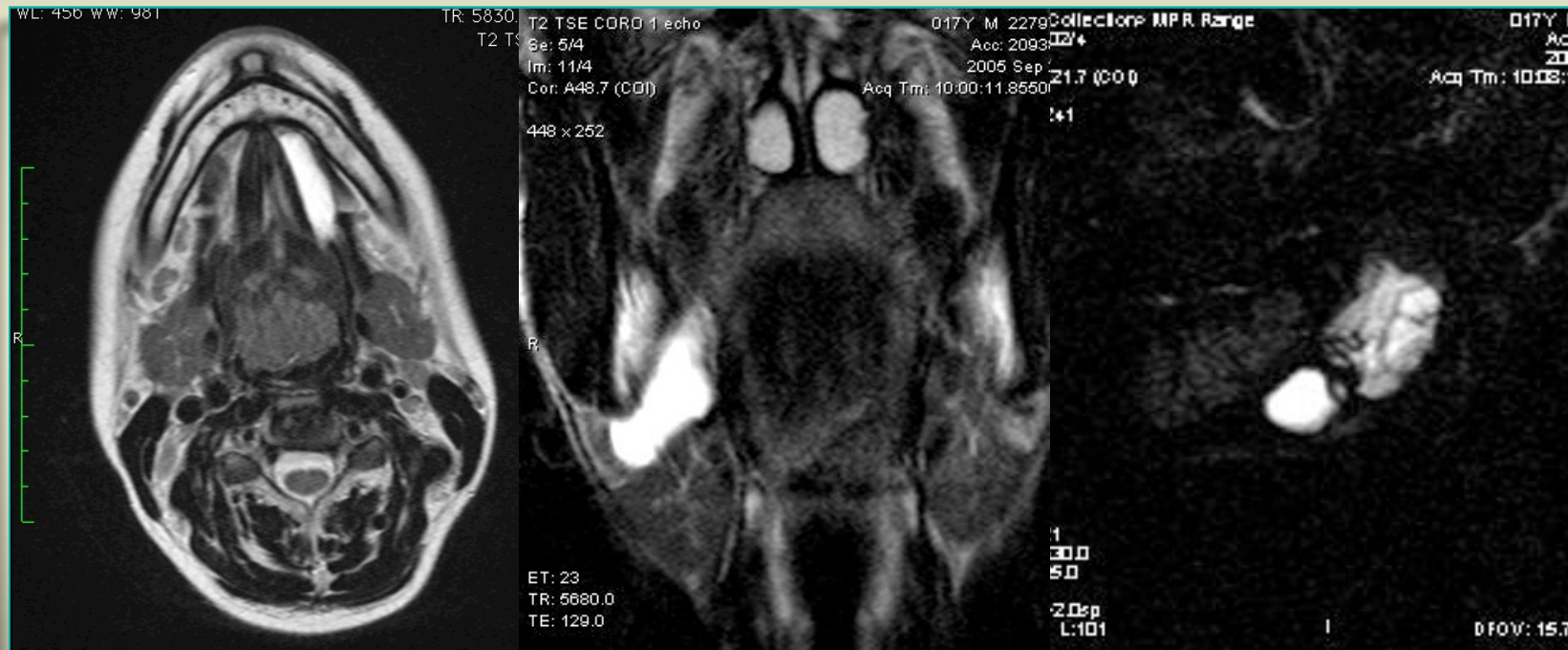

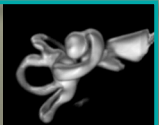

Grenouillette:

- bénin , enfant++
- imagerie: topographie: plancher buccal.

